

Parasitic Diseases

Learning Objective

Describe the etiology, pathology, clinical features, diagnostic studies, management, and prevention of amebiasis, ascariasis, malaria, and toxoplasmosis.

Introduction

- **We will discuss four major parasitic diseases:**
 - **Amebiasis**
 - **Ascariasis**
 - **Malaria**
 - **Toxoplasmosis**

Amebiasis - Etiology

- *Entamoeba histolytica*
- Three stages:
 - Trophozoite (active amoeba)
 - Inactive cyst
 - Intermediate precyst



E. histolytica Cyst

Amebiasis - Etiology

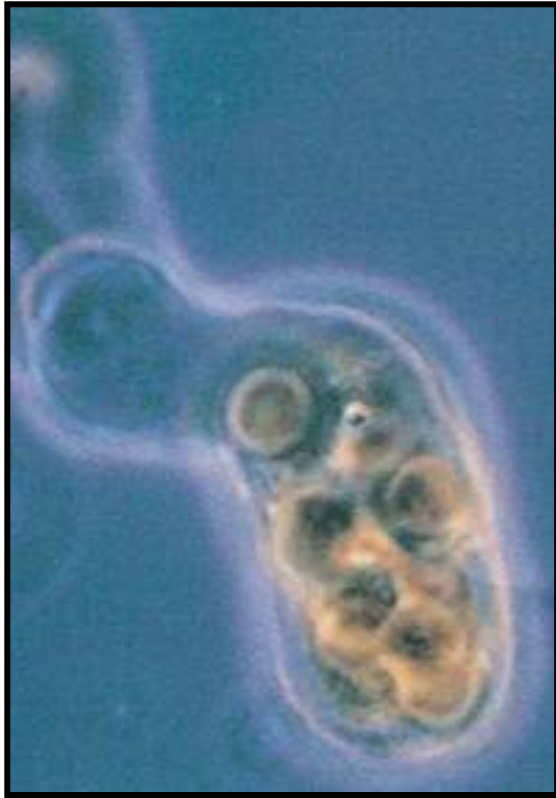

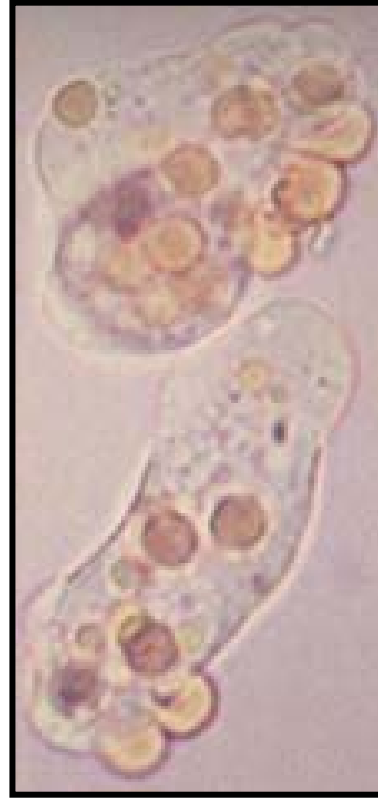

**Free-living *E. histolytica* with
Ingested RBCs**

Amebiasis - Pathology

- **Dysentary acquired by ingestion of cysts found in contaminated food or water**
- **Often in those returning from tropics, individuals in institutions, and in homosexual males**
- **Excystation occurs in small intestine**
- **Trophozoites become established in lumen of large intestine**

Amebiasis - Pathology



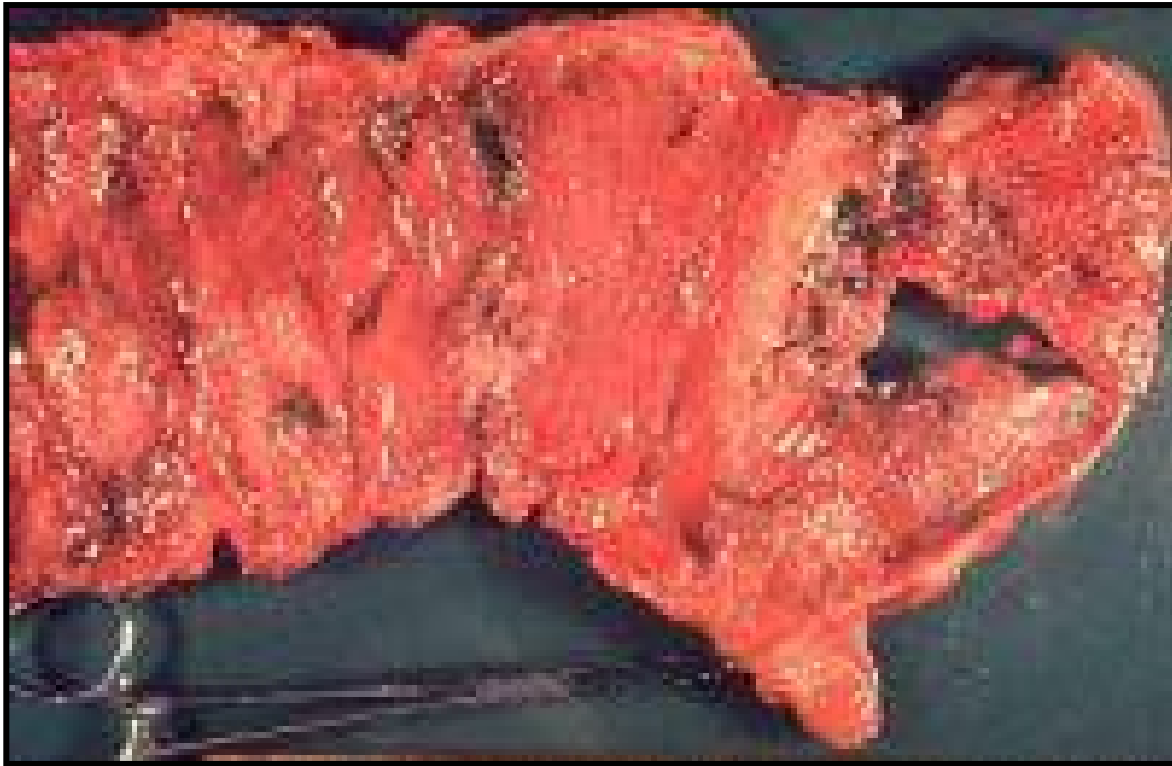

Amebiasis Intestinal Ulcer

Amebiasis – Pathology (cont')

- **Trophozoites invade intestinal epithelium and eventually penetrate venules and lymphatics**
- **Gain access to liver by way of portal vein**
- **Liver is primary extraintestinal site**

Amebiasis – Pathology (cont')

- **Trophozoites may disseminate into lung, pleural cavity, pericardium through the bloodstream to brain**



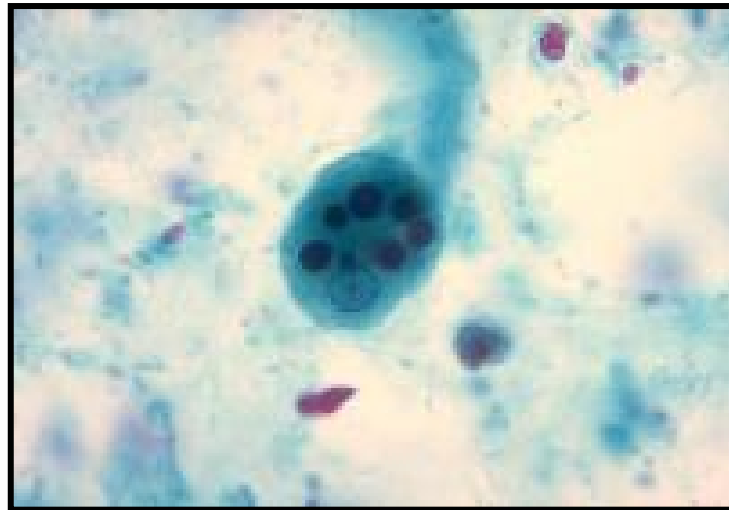

Trophozoite

Amebiasis – Clinical Features

- **Following incubation period of 5 days to 2 weeks, symptoms of:**
 - **Diarrhea**
 - **Abdominal Cramps**
 - **Nausea**
 - **Vomiting**
 - **Tenesmus**

Amebiasis – Clinical Features (cont')

- **Also possible:**
 - **Vague abdominal discomfort**
 - **General malaise**
 - **Loss of appetite**
 - **Weight loss**
 - **Mental apathy**
 - **Cutaneous lesions in perianal area**

Amebiasis – Clinical Features (cont')

- **Watery or formed feces containing mucus and blood**
- **Tender liver enlargement and colitis classic in amebic hepatitis**
- **Brain abscesses may progress to meningeal signs**

Amebiasis – Diagnostic Studies

- **Other parasites look similar to *E. histolytica***
- **Identifying *E. histolytica* in feces or tissues obtained from lesions**
- **Amebic serology using:**
 - **Enzyme-linked immunosorbent assay (ELISA)**

Amebiasis – Diagnostic Studies (cont')

- **Indirect hemagglutination**
- **Agar gel diffusion**
- **Counterimmunoelectrophoresis
positive in >90% of patients with
invasive disease**

Amebiasis – Management

- **Choice of amebicides based on location and severity of infection**
- **Metronidazole for acute colitis or amebic liver abscess**
- **Iodoquinol, Paromomycin, or Diloxanide furoate for asymptomatic cyst passers**

Amebiasis – Prevention

- **Adequate disposal of human feces and water sanitation**
- **Proper handwashing after toilet use**

Travelers

- **Eat cooked food or self-peeled raw fruits and vegetables**
- **Drink bottled water**

Ascariasis - Etiology

- **Ascaris lumbricoides**
- **Most common human infection caused by worms**
- **Ascariasis is the largest and most common intestinal helminth**
- **Roundworms 6-13 inches in length; can be as thick as a pencil**
- **Can live 1-2 years**

Ascariasis - Etiology



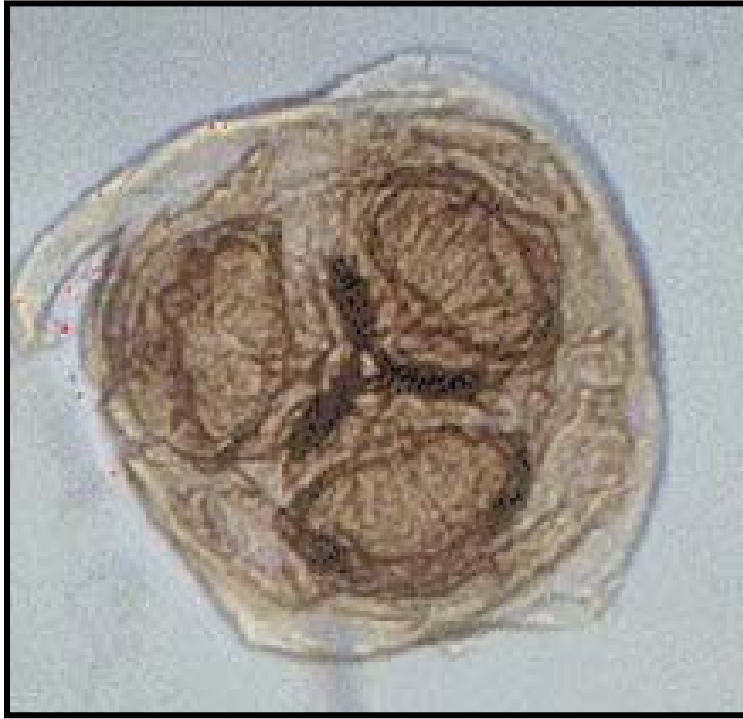

Roundworm

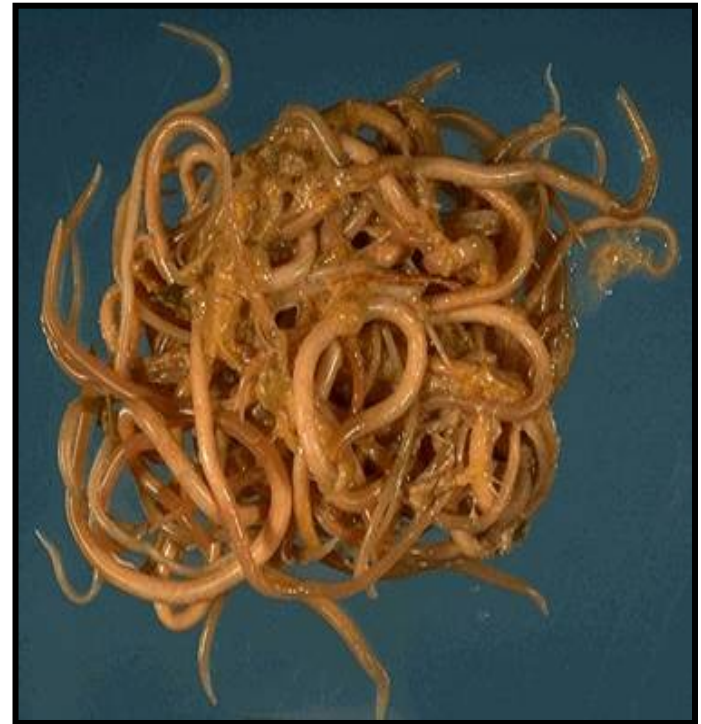

**Roundworm from
Colon**

Ascariasis - Pathology

- **Adult ascarides inhabit the small intestine and deposit eggs into intestinal lumen**
- **Eventually passed in the feces**
- **Eggs mature in soil a minimum of three weeks before becoming infective by ingestion by the host**

Ascariasis - Pathology



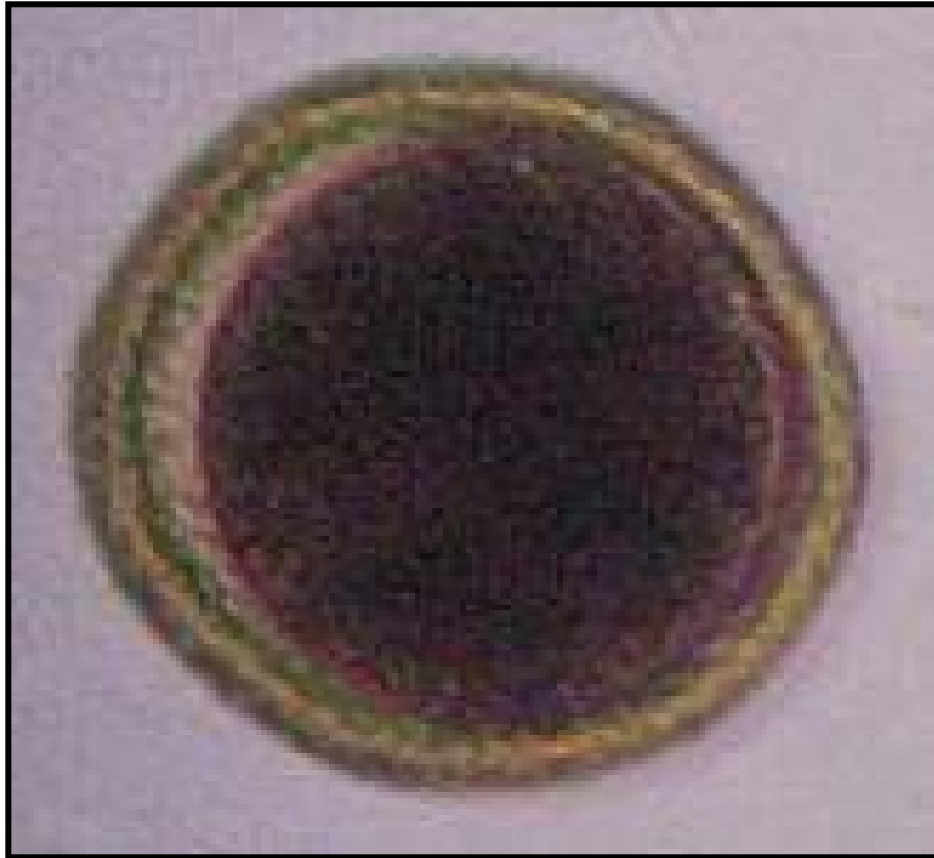

Roundworm Egg

Ascariasis - Pathology

- **Larvae from infested eggs enter bloodstream, pass through alveoli, blocked at pulmonary capillaries**
- **Rupture into alveolar spaces, coughed up and subsequently swallowed and regain access to the intestines**
- **Children are most susceptible**

Ascariasis – Clinical Features

- **In small worm load – may be asymptomatic**
- **In higher worm loads, may include:**
 - **Fever**
 - **Cough**
 - **Wheezing**
 - **Shortness of Breath**

Ascariasis – Clinical Features (Cont’)

- **Intestinal blockage abdominal distention**
- **Biliary tract blockage**
- **Eosinophilia**
- **Oxygen desaturation**
- **Migratory pulmonary infiltrates**
- **Occasionally death from respiratory failure**

Ascariasis – Diagnostic Studies

- **Stool specimen - Characteristic egg recovered in feces**
- **Pulmonary phase diagnosed by finding larvae and eosinophils in sputum**

Ascariasis – Management

- **Management**
 - **Pyrantel pamoate**
 - **Mebendazole**

Ascariasis – Prevention

- **Prevention**
 - **Proper disposal of human waste**
 - **Proper handwashing**
 - **Avoid opportunities to ingest contaminated food and water**
 - **Keep child from putting things in his/her mouth**

Malaria - Etiology

- Known to infect humans:
 - *Plasmodium falciparum*
 - *Plasmodium vivax*
 - *Plasmodium ovale*
 - *Plasmodium malariae*



Malaria – Etiology (cont')

- Occurs in more than 100 countries with 40% of the world population at risk



Malaria – Etiology (cont')

- Derived from the bite of a malaria-infected *Anopheles* mosquito
- *P. falciparum* accounts for majority of infections and is most lethal



Anopheles Mosquito

Malaria – Pathology

- **Sexual phase - in the Anopheles mosquito**
- **Mosquito then bites human and parasites are passed to human**
- **Asexual phase - in humans infected by mosquito bites (takes place in liver cells)**



**Mosquito
Biting Human**

Malaria – Pathology (cont')

- **Erythrocytic phase**
 - **Attachment to red blood cell surface**
 - **Progresses to intracellular parasite**
 - **Enlarges, divides producing multinucleated early schizont**

Malaria – Pathology (cont')

- **Erythrocytes burst and free parasites**
- **Produces first clinical manifestation of the disease – Fever**
- **Invade other RBCs and repeat asexual cycle**

Malaria – Pathology (cont')

- **Recurring asexual cycles involve enough erythrocytes until development of host immunity closes erythrocytic cycle**
- **Dormant hepatic sporozoites may resume intrahepatic multiplication leading to relapses**
- **Curable with prompt diagnosis and treatment**

Malaria – Clinical Features

- **Fever associated with red cell rupture**
- **Shivering**
- **Joint Pain**
- **Headache**
- **Lethargy**
- **Repeated vomiting**
- **Convulsions**
- **Coma**

Malaria – Clinical Features (cont')

- **Anemia (disproportionate to degree of parasitism)**
- **Jaundice**
- **Marrow function depression**
- **Spleen enlargement**

Malaria – Clinical Features (cont')

- **Hemolysis**
 - **If massive, can develop into hemoglobinuria resulting in dark urine**
- **Thrombocytopenia is common in malaria**

Malaria – Clinical Features (cont')

- **Vasodilatation due to high fever may lead to hypotension and decreased blood flow to vital organs**
- **May also see acute transient glomerulonephritis or progressive renal disease**

Malaria – Clinical Features (cont')

- ***Plasmodium falciparum***, if not promptly treated, may cause:
 - **Kidney failure**
 - **Seizures**
 - **Mental confusion**
 - **Coma**
 - **Death**



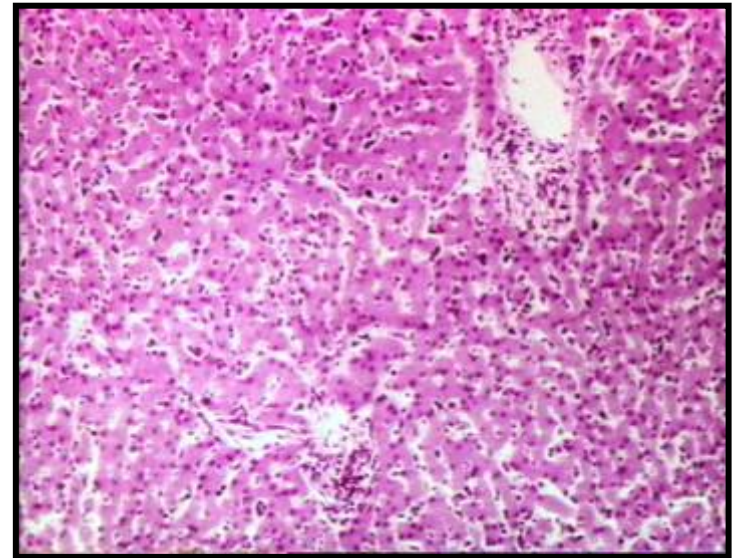

P. falciparum

Malaria – Diagnostic Studies

- **Malarial parasites demonstrated in stained smears (thick or thin) of peripheral blood in virtually all symptomatic patients**
- **Serologic tests**

Malaria - Management

- **Treatment requires destruction of all forms of parasite**
- **Treat clinical attack of erythrocyte schizont with:**
 - **Chloroquine**
 - **Chloroquine-resistant falciparum malaria treated with quinine, antifolates or sulfonamides**

Malaria – Management (cont')

- **To prevent transmission, treat erythrocytic gametocyte with**
 - **Chloroquine (relapsing malaria)**
 - **Primaquine (falciparum malaria)**
- **To effect radical cure of hepatic schizont, treat with primaquine**

Malaria – Prevention

- **Avoid contact with mosquito vector**
 - **Remain indoors**
 - **Protective clothing**
 - **Repellent**
- **Anti-malarial drugs prior to travel to high-risk countries**

Toxoplamosis - Etiology

- **Toxoplasma gondii**
- **Accidental ingestion of contaminated cat feces**
- **Ingestion of raw or partly cooked meat**
- **Touching mouth after handling undercooked meat**

Toxoplamosis - Etiology



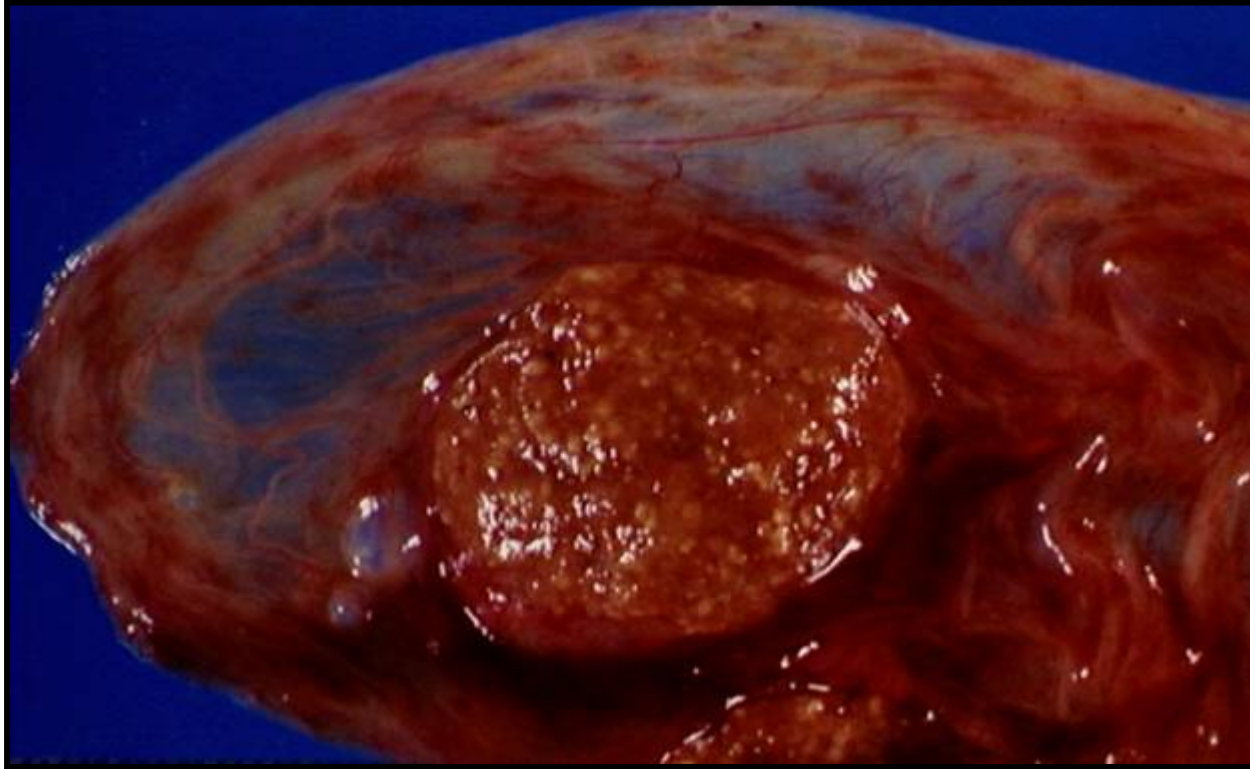

**Placental Cotyledon Showing
Toxoplasma Gondii**

Toxoplamosis – Etiology (cont')

- **Contaminated utensils, cutting boards, and other foods after contact with raw meat**
- **Toxoplasma-contaminated drinking water**
- **Rarely, through infected organ transplant or blood transfusion**

Toxoplasmosis – At Risk Populations

- **Infants of mothers infected during or just before pregnancy**
- **Those with severely weakened immune systems**
 - **Acute or prior infection is reactivated and causes damage to brain, eyes, and other organs**

Toxoplamosis - Pathology

- **Parasite reproduces in the feline intestines and is shed in cat feces.**
- **Sporulation completed in external environment in 1-3 weeks**
- **Asexual cycle of macrophage rupture and release new parasites**
- **Many parasites destroyed as host develops immunity**

Toxoplamosis – Pathology (cont')

Some trophozoites produce membrane forming cyst in organs such as brain, heart, skeletal muscle protecting multiplication and producing parasitologic relapse

Toxoplasmosis – Pathology (cont')



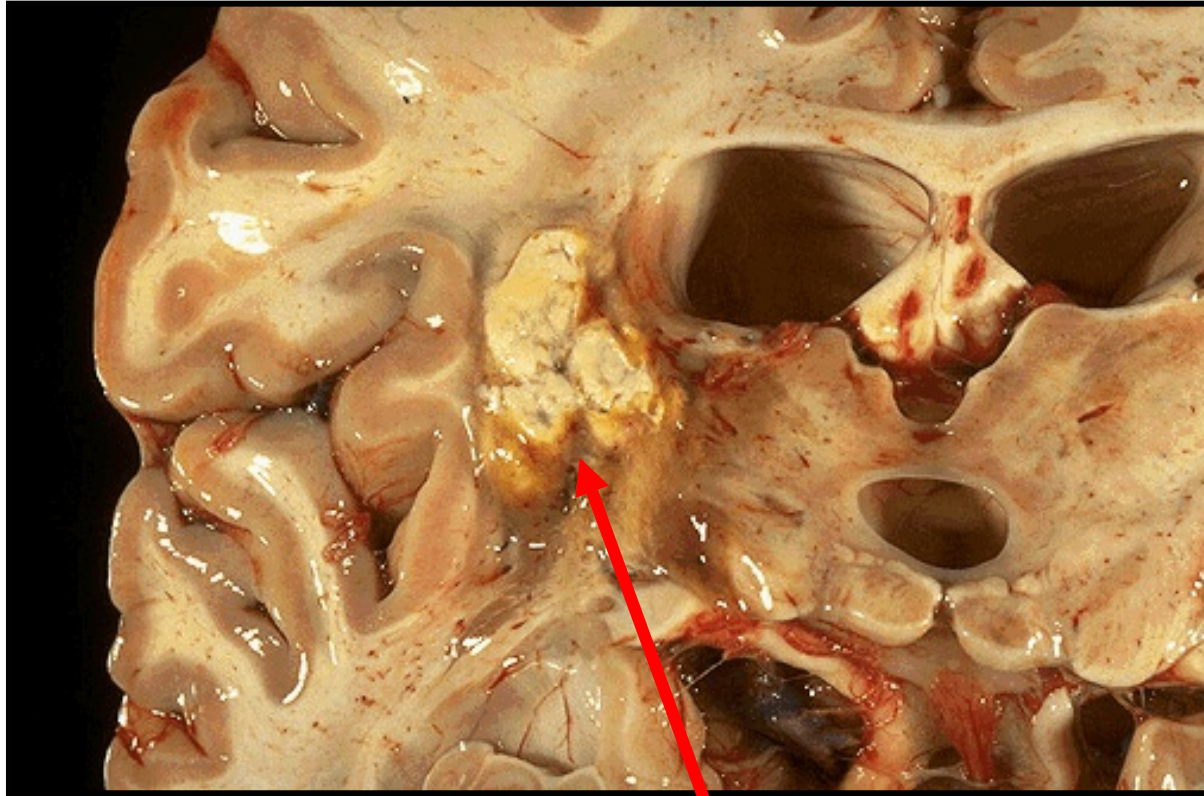

**Toxoplasmosis Cyst in the
Brain**

Toxoplamosis – Clinical Features

- **Normal / Immunocompetent Host**
 - **Asymptomatic localized lymphadenopathy frequently involving cervical nodes**
 - **Often accompanied by fever, fatigue, sore throat, rash, hepatosplenomegaly, atypical lymphocytosis**

Toxoplamosis – Clinical Features (cont')

- **Congenital toxoplasmosis**
 - **Newly-infected pregnant woman passes infection to the fetus**
- **Common due to poorly developed immune mechanisms**
- **Infection of CNS often catastrophic and results in abortion and still births**

Toxoplamosis – Clinical Features (cont')

- **Congenital toxoplasmosis (cont')**
 - **Live born children may have:**
 - **Microcephaly**
 - **Hydrocephaly**
 - **Convulsions**
 - **Psychomotor retardation**
 - **Fever**
 - **Hepatitis**
 - **Pneumonia**
 - **Skin rash**

Toxoplamosis – Clinical Features (cont')

- **Immunocompromised Host**
 - **Infection can be severe**
 - **Immunocompromise caused from AIDS, therapies, transplants, lymph disorders**
 - **Result in reactivation of preexisting latent infections**
 - **Often involves CNS**

Toxoplamosis – Clinical Features (cont')

- **Immunocompromised Host (cont')**
 - **Symptoms of meningoencephalitis or mass lesion**
 - **Demonstrates serious, often fatal wide-spread dissemination**
 - **Necrotizing pneumonitis**
 - **Myocarditis**
 - **Encephalitis**

Toxoplamosis – Clinical Features (cont')

- **Congenital toxoplasmosis (cont')**
 - **Those infected later in prenatal development demonstrate milder disease, but years later may develop:**
 - **Epilepsy**
 - **Retardation**
 - **Strabismus**
 - **Chorioretinitis**

Toxoplasmosis – Clinical Features (cont')



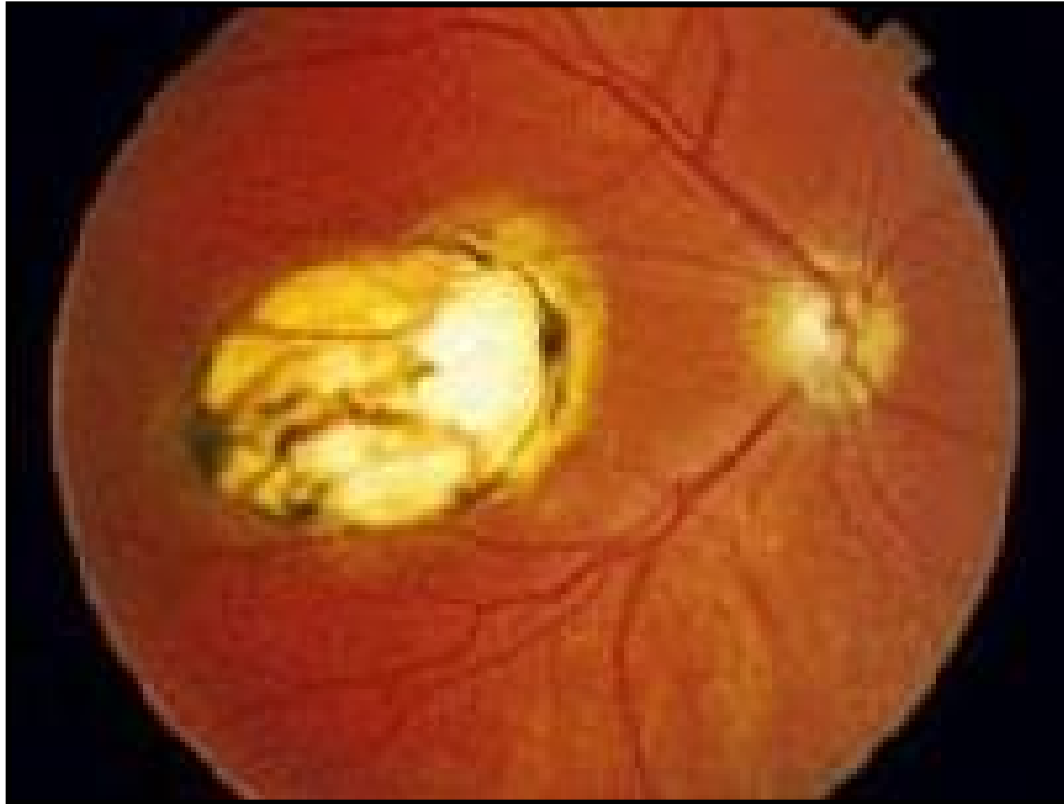

Ophthalmic Toxoplasmosis

Toxoplamosis – Diagnostic Studies

- **Serologic evidence of rising titers in IgG antibody between acute and convalescent serum specimens**
- **Detection of IgM antibodies provides more rapid confirmation of acute infection**
- **Demonstration of parasite in affected node**

Toxoplasmosis – Management

- **Treat with Pyrimethamine plus Sulfadiazine or Trisulfapyrimidine for severe symptoms or when involvement of vital organs is present such as the eye**

Toxoplamosis – Management (cont')

- **In immunocompromised and pregnant women treat acute infection with Pyrimethamine plus Sulfadiazine or triple sulfonamides or Clindamycin**
- **Pyrimethamine is teratogenic and contraindicated in first trimester of pregnancy**

Toxoplasmosis – Prevention

- **Careful handwashing after handling uncooked meat and after outdoor activities**
- **Wash cooking utensils and cutting boards thoroughly**
- **Cook all meat thoroughly**
- **Peel and wash fruits and vegetables thoroughly**

Toxoplasmosis – Prevention

- **Wear gloves when handling soil**
- **Avoid handling cat feces, particularly when changing cat litter**
 - **Use gloves and wash hands thoroughly**
 - **Change litter box daily**
 - **Do not adopt or handle stray cats**

Summary

- **Etiology, pathology, clinical features, diagnostic studies, management, and prevention of amebiasis, ascariasis, malaria, and toxoplasmosis**