

# **Shoulder Injuries**

## **Diagnosis and Management**

**MAJ Robert Keith Young**  
**MPAS, PA-C, LPTA**

# **Learning Objectives**

**Identify steps in the general examination of the anterior shoulder.**

**Recognize the mechanisms of injury, clinical signs and symptoms, diagnostic tests, and treatment for common shoulder disorders.**

# **Disorders Of The Shoulder**

**Shoulder Anatomy &  
Physical Examination**

**Fractures & Dislocations**

**Rotator Cuff Disorders**

**Separations**



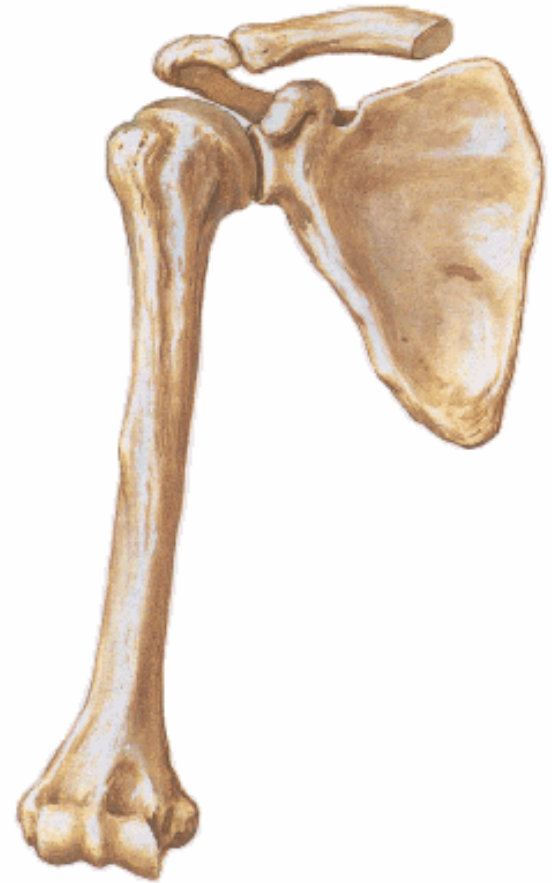

# Anatomy Of The Shoulder Review



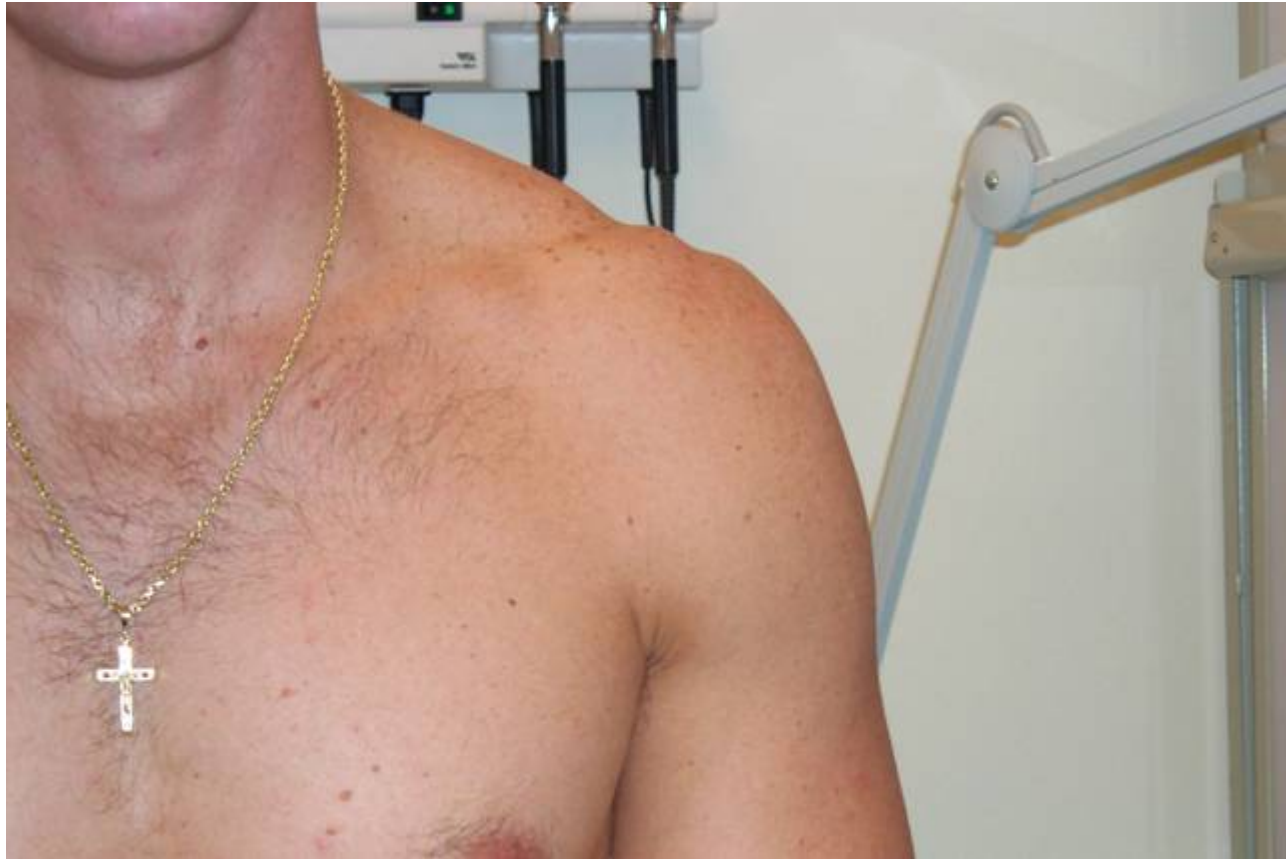

# Bones



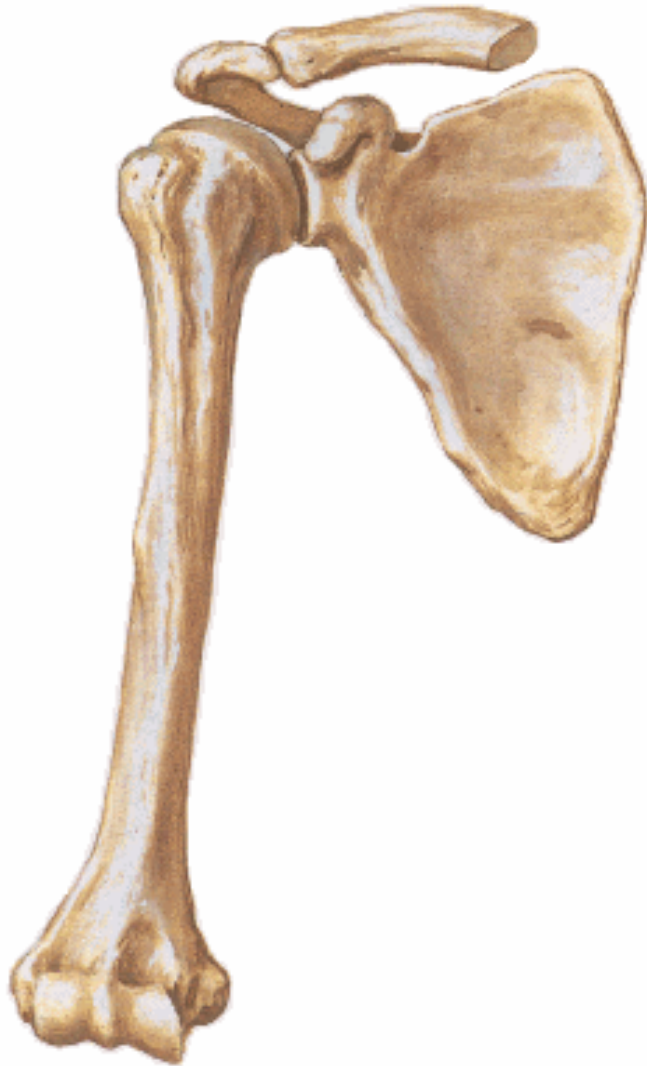

**Scapula**

**Clavicle**

**Proximal Humerus**

# Bones

## Scapula

Spans ribs 2 to 7

Three main processes

Spine

Acromion

Coracoid



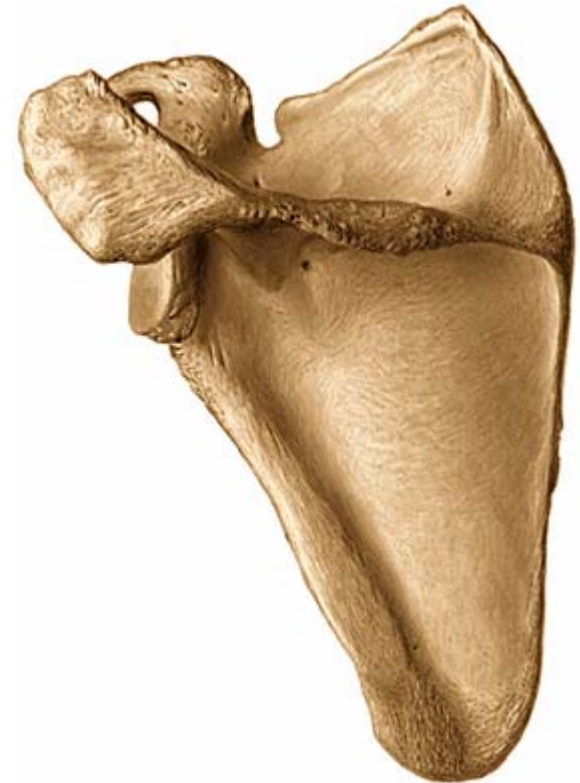

# Bones

## Clavicle

Connects the sternum to the acromion  
"S" shaped



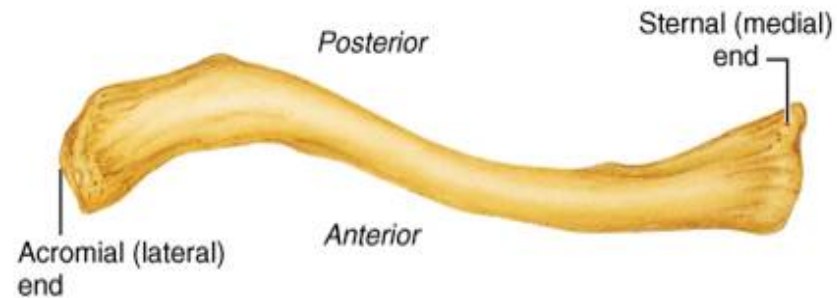

(b) Right clavicle, superior view



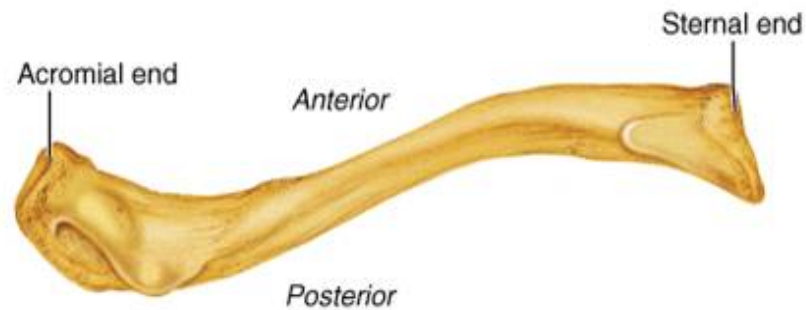

(c) Right clavicle, inferior view

# Bones



**Proximal humerus  
(parts)**

**Head**

**Anatomic neck**

**Surgical neck  
(distal to the  
anatomic neck)**



# Bones

## Proximal humerus (parts)

**Greater tuberosity**  
(rotator cuff insertion  
- supraspinatus,  
infraspinatus, teres  
minor)

**Lesser tuberosity**  
(rotator cuff insertion  
- subscapularis)



# Bones

## Proximal humerus (parts)

**Intertubercular  
groove (bicipital  
groove) – Long  
head of the biceps**



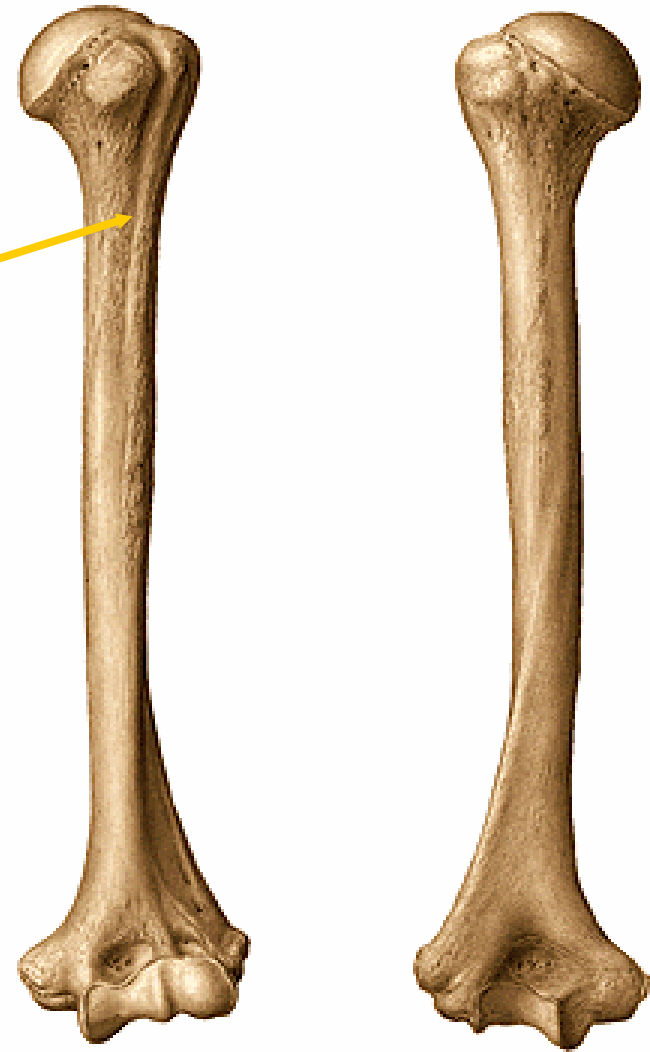

# Joints

**Glenohumeral joint**

**Sternoclavicular joint**

**Acromioclavicular joint**

**Scapulothoracic joint**



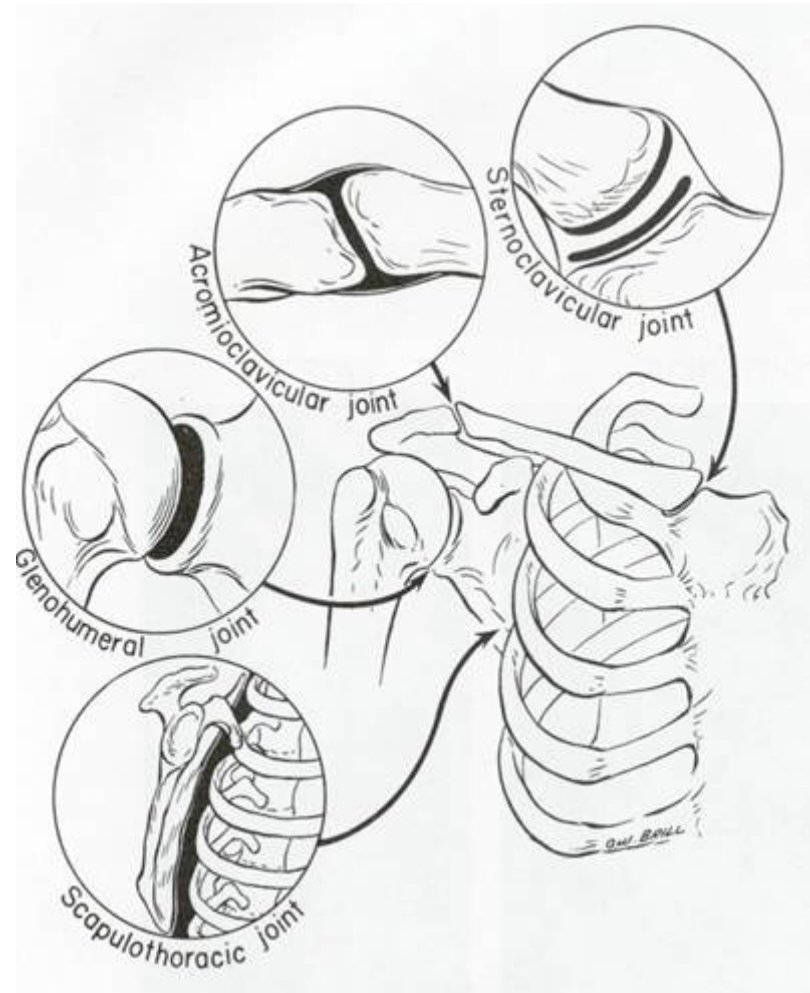

# **Glenohumeral Joint**

**Ball (Humeral head) and socket  
(Glenoid)**

**Muscles provide the primary support**

**The labrum lines the glenoid cavity  
and deepens the socket**

**Ligaments - glenohumeral (inferior  
glenohumeral is the most important),  
coracohumeral, capsular**

# G-H Joint



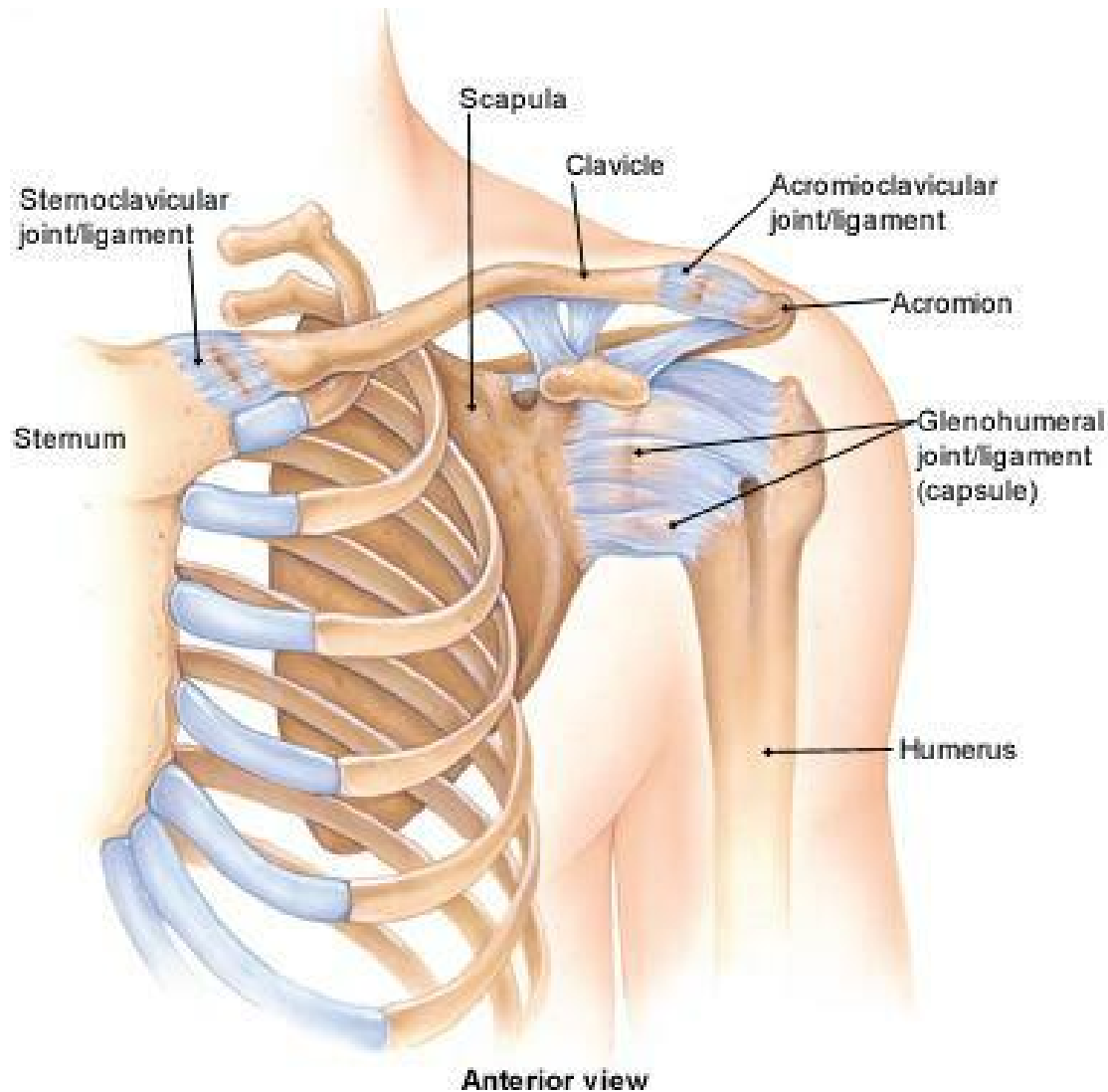

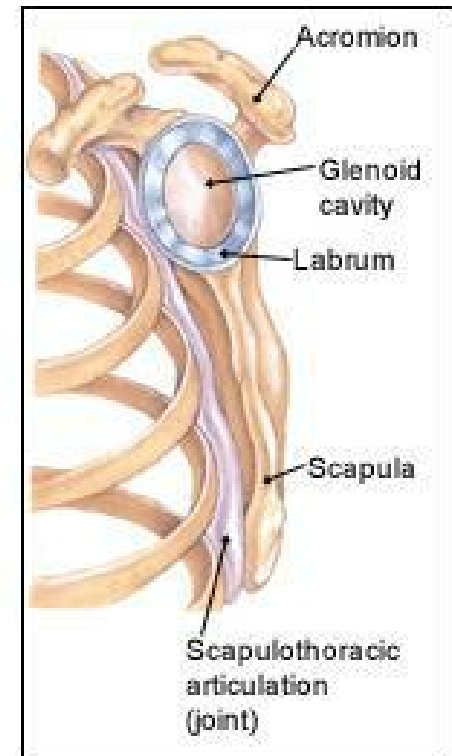

**Anterolateral view**

# **Sternoclavicular Joint**

**Gliding joint**

**The only bony attachment to the Axial skeleton is the S-C Joint**

**Articular disc interspaced between surfaces**

**Rotates 30 degrees with glenohumeral motion**

**Ligaments - anterior and posterior sternoclavicular, capsular**

# Sternoclavicular Joint

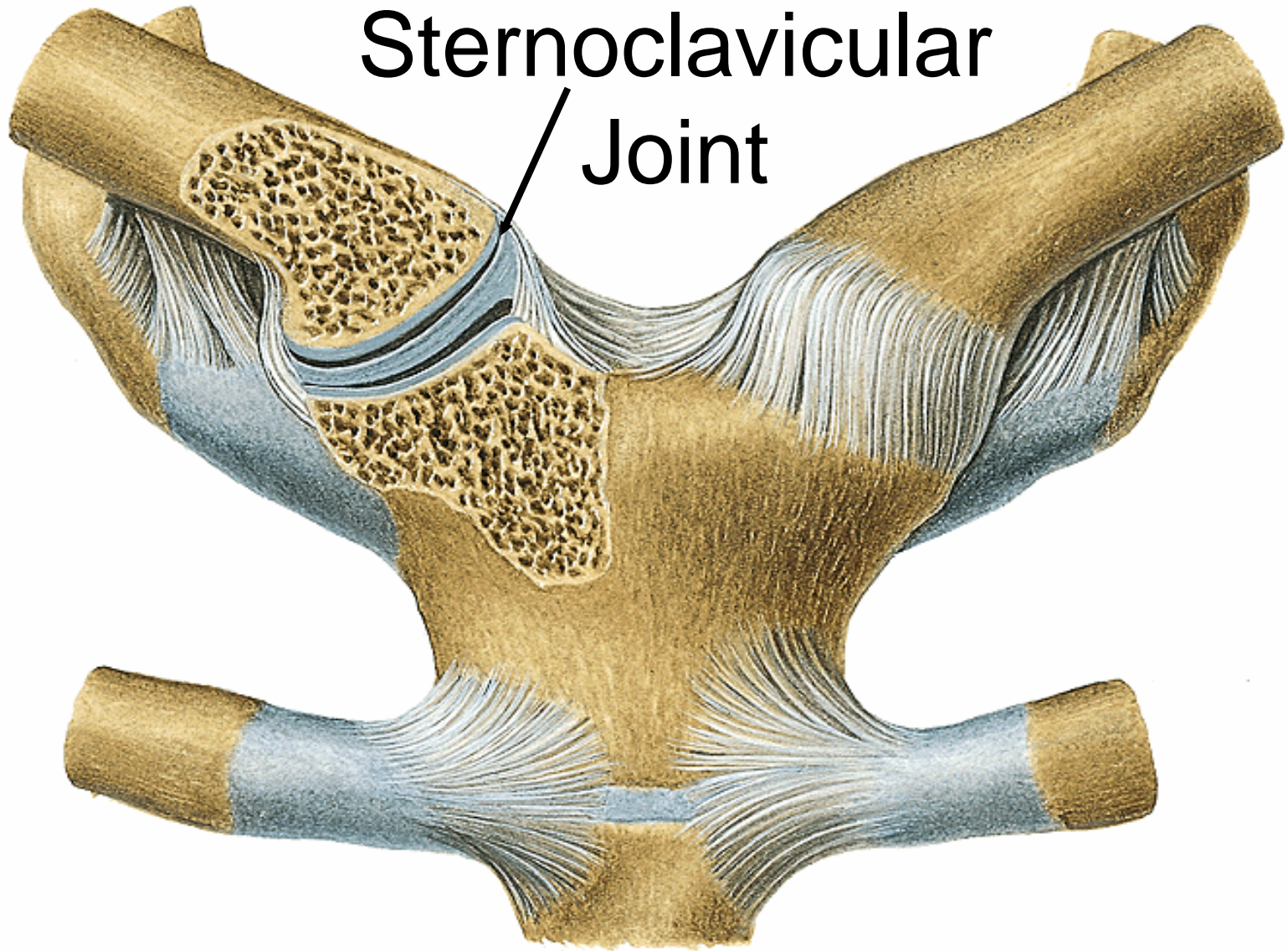

# Acromioclavicular Joint

**Gliding joint**

**Disc  
interspaced  
between  
surfaces**

**Anchors the  
lateral clavicle**



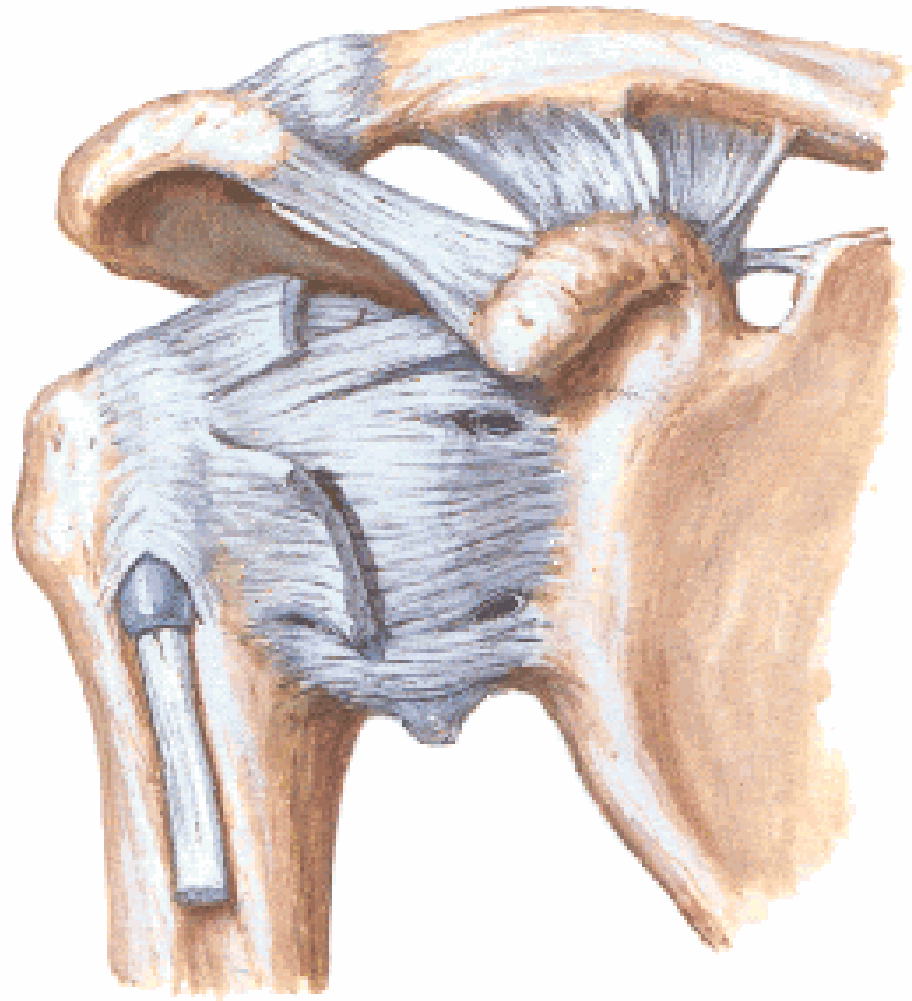

# A-C Joint

**Ligaments**

**A-C**

**C-C**



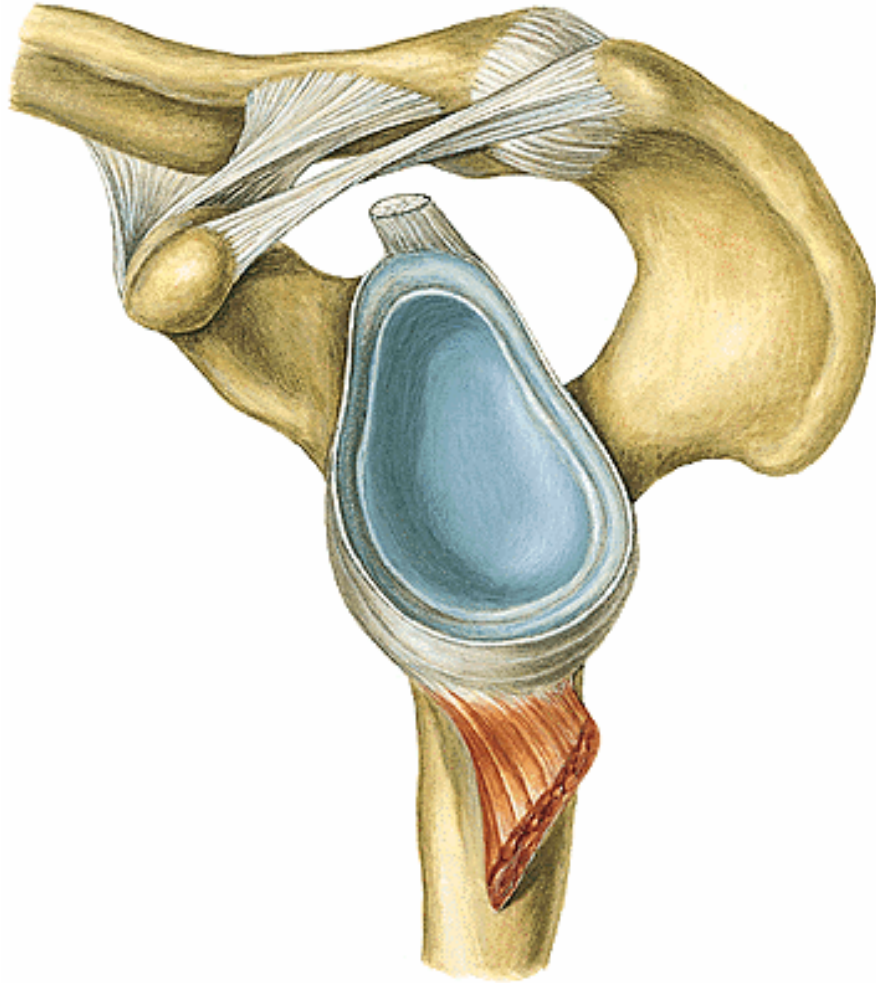

# A-C Joint



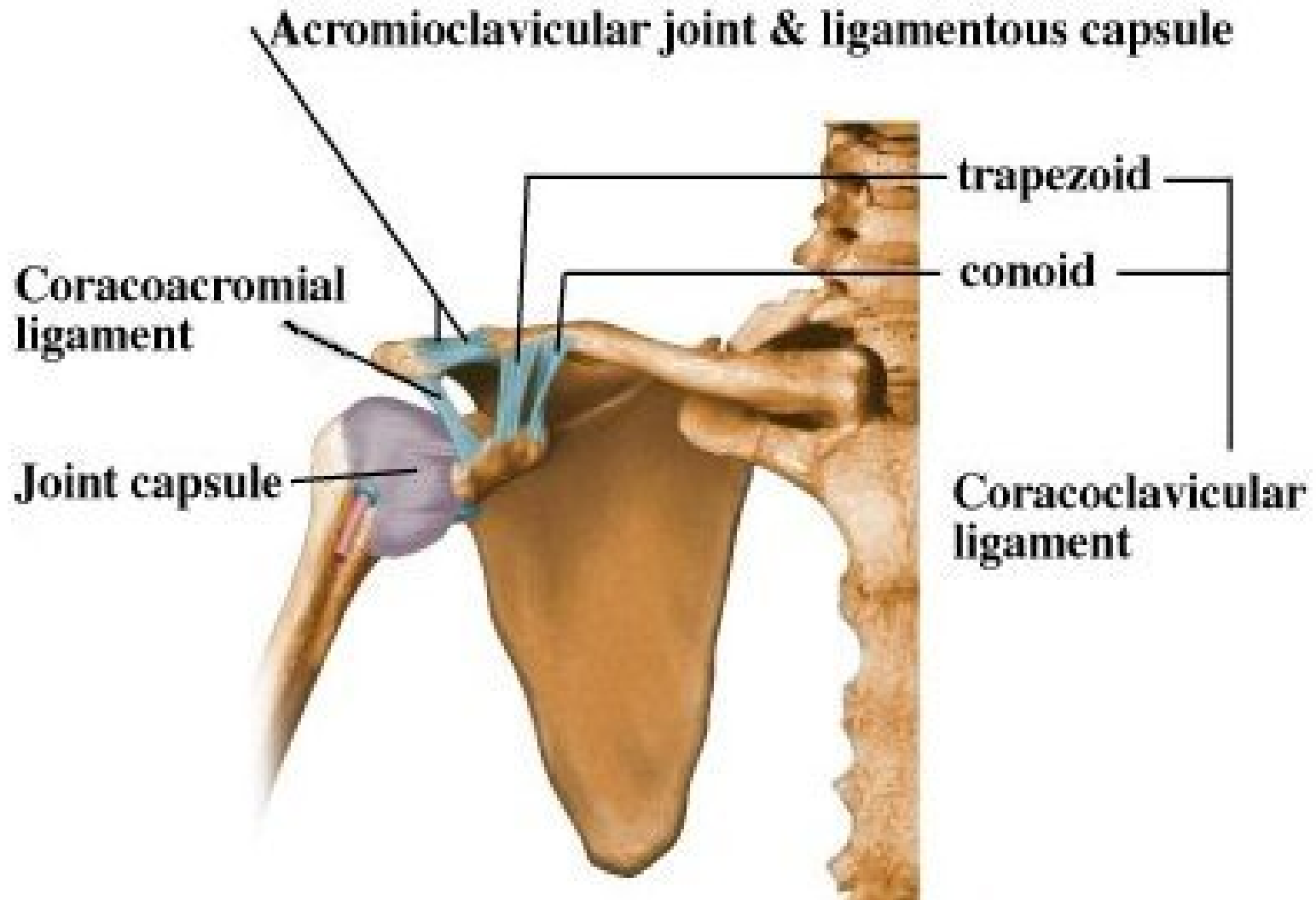

# A-C Joint

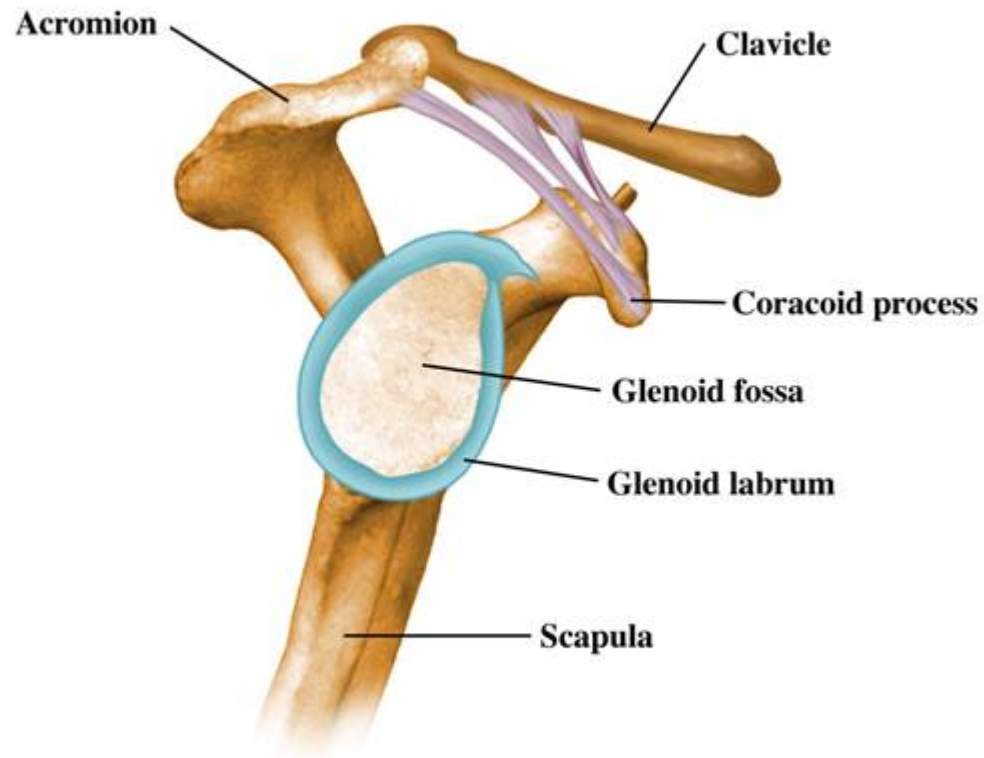

# **Scapulothoracic Joint**

**Soft-tissue joint**

**Allows for scapular translation**

# Muscles



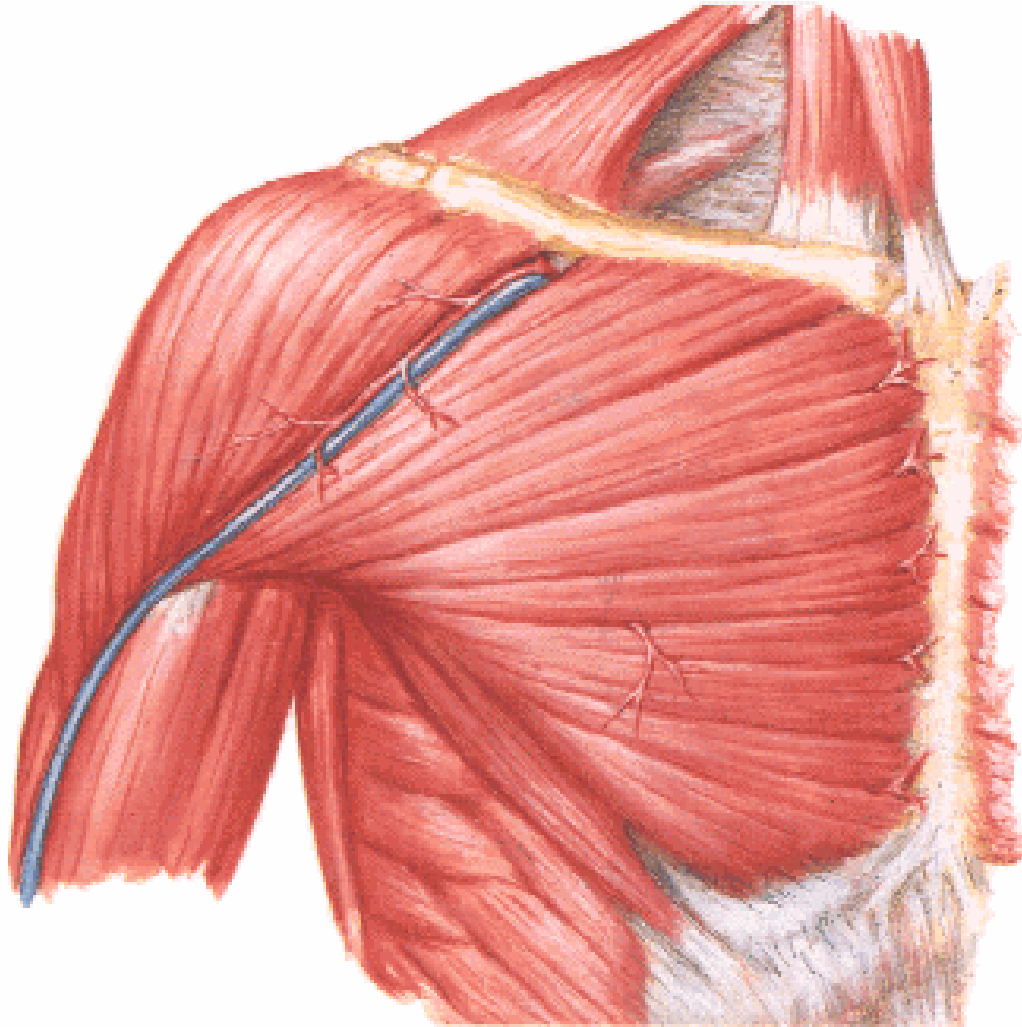

# **Muscles**

## **Spine connectors**

**Trapezius**

**(Upper, Middle  
& Lower)**

**Latissimus dorsi**

**Rhomboids**

**(Major & Minor)**

**Levator scapulae**

**Scalenes**

## **Thoracic connectors**

**Pectoralis major**

**Pectoralis minor**

**Subclavius**

**Serratus anterior**

# **Muscles**

## **Shoulder movers**

**Deltoids (abduction, flexion,  
extension, horizontal  
AB/ADduction)**

**Teres major (adduction, internal  
rotation)**

**Supraspinatus (abduction, external  
rotation)**

**Infraspinatus (external rotation)**

# **Muscles**

## **Shoulder movers**

**Teres minor (external rotation)**

**Subscapularis (internal rotation)**

**Coracobrachialis (flexion)**

**Biceps long head (flexion)**



# Muscles

**Rotator cuff muscles  
("SITS")**

**Supraspinatus**

**Infraspinatus**

**Teres minor**

**Subscapularis**

**Movers and dynamic  
stabilizers**



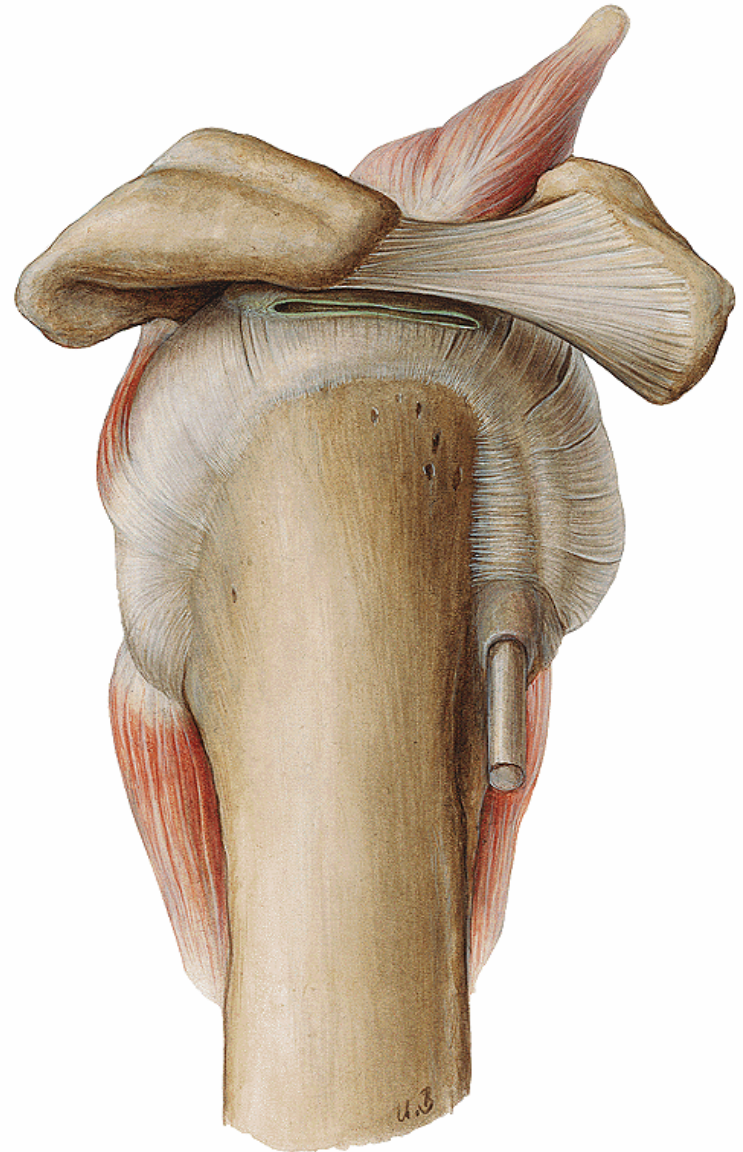

# Rotator Cuff

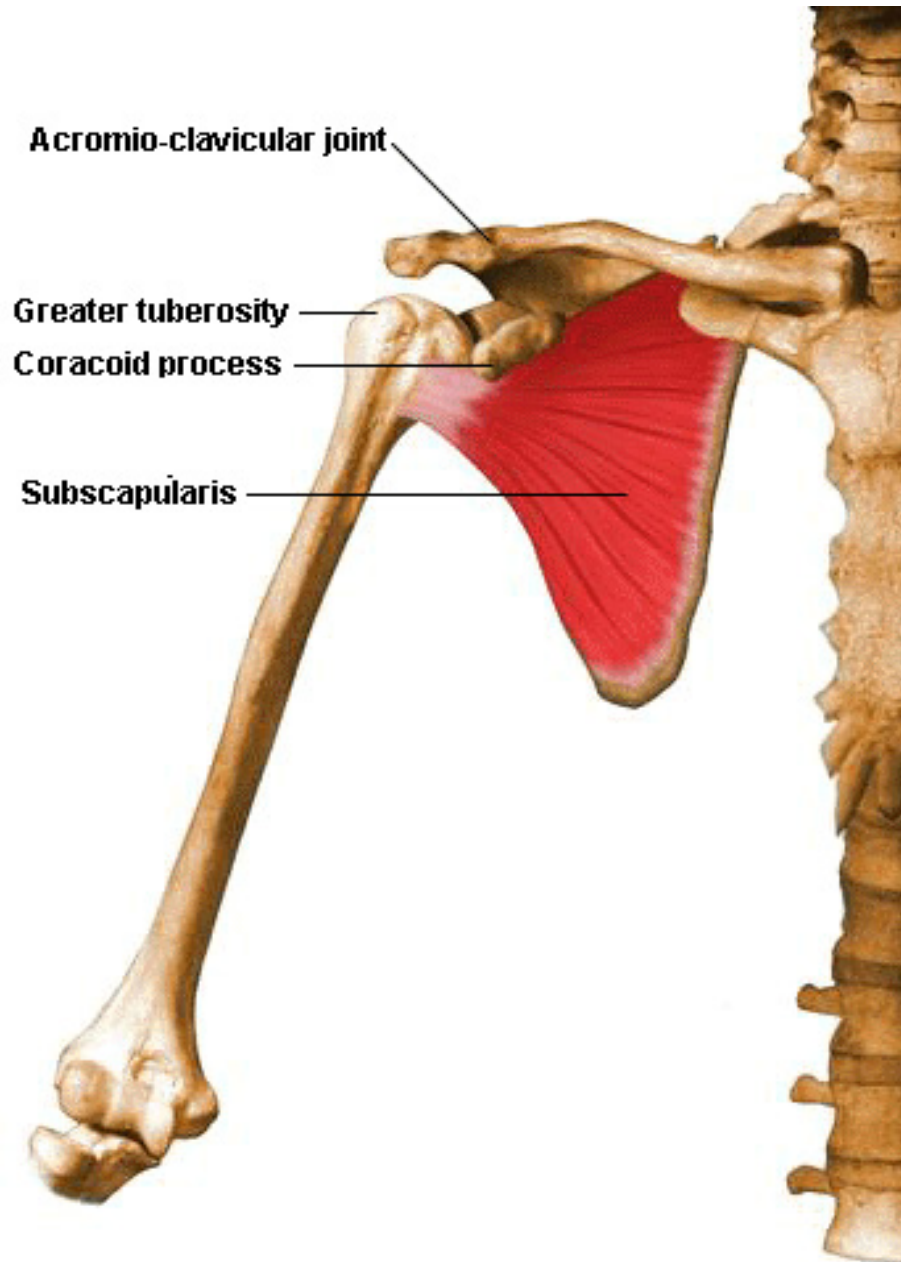

# Rotator Cuff



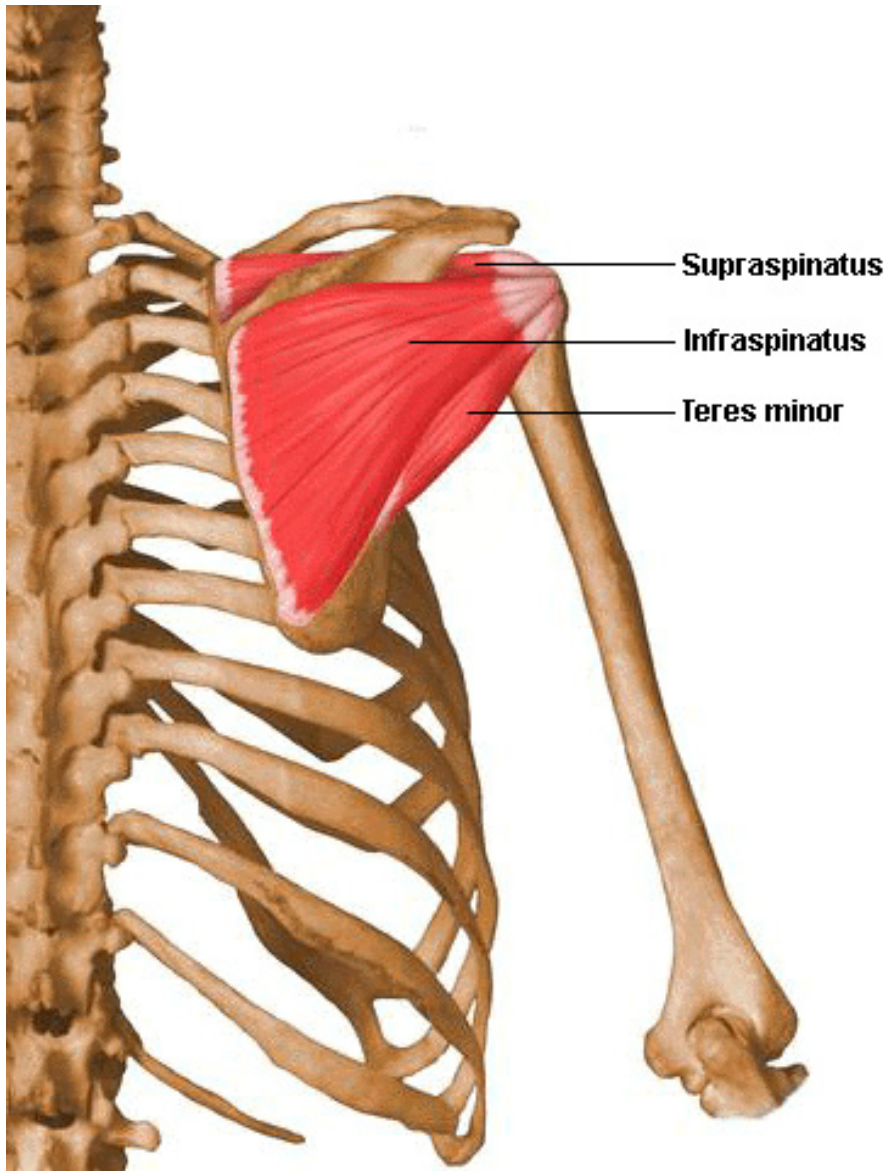

# Nerves

## Brachial plexus





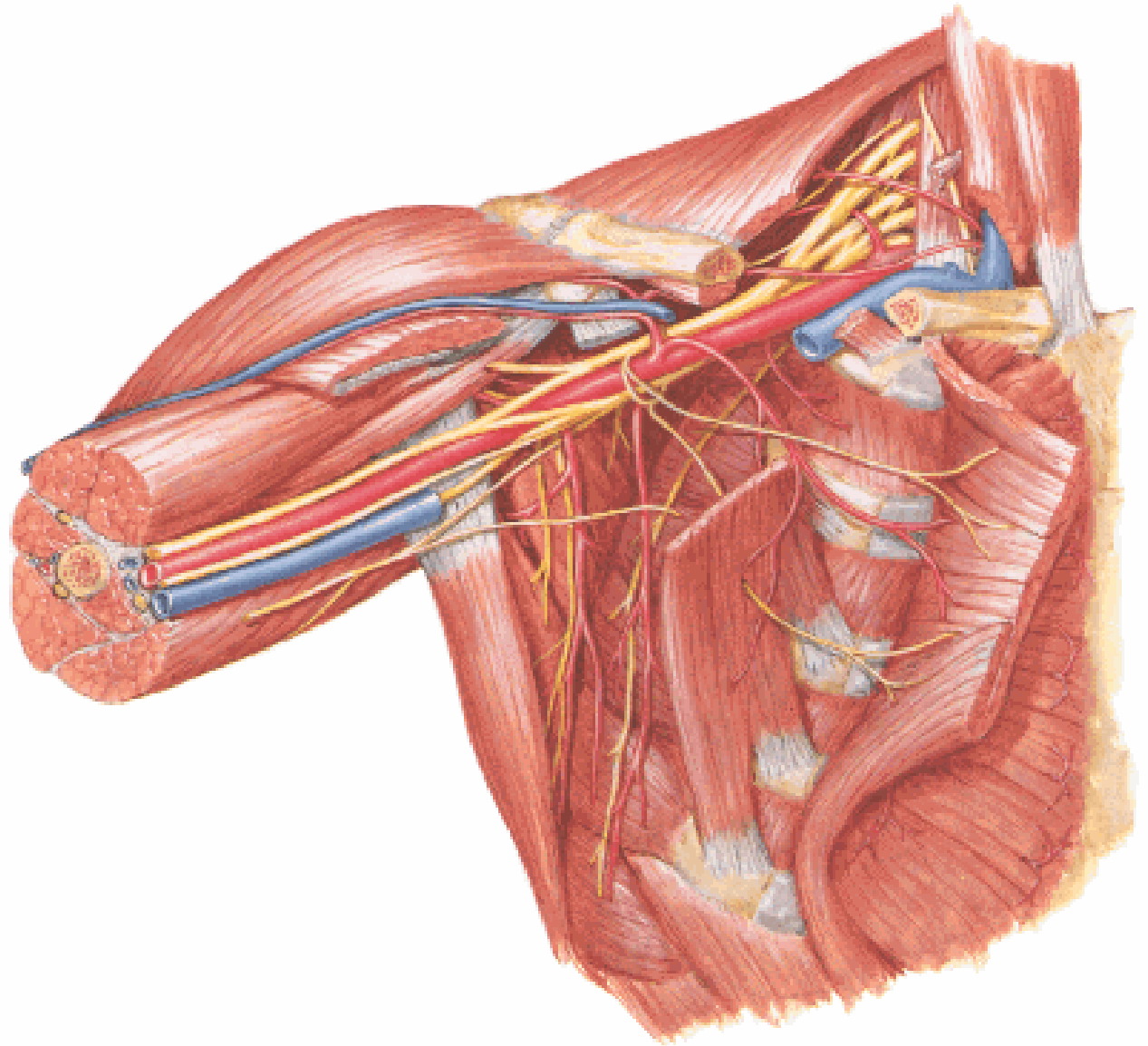

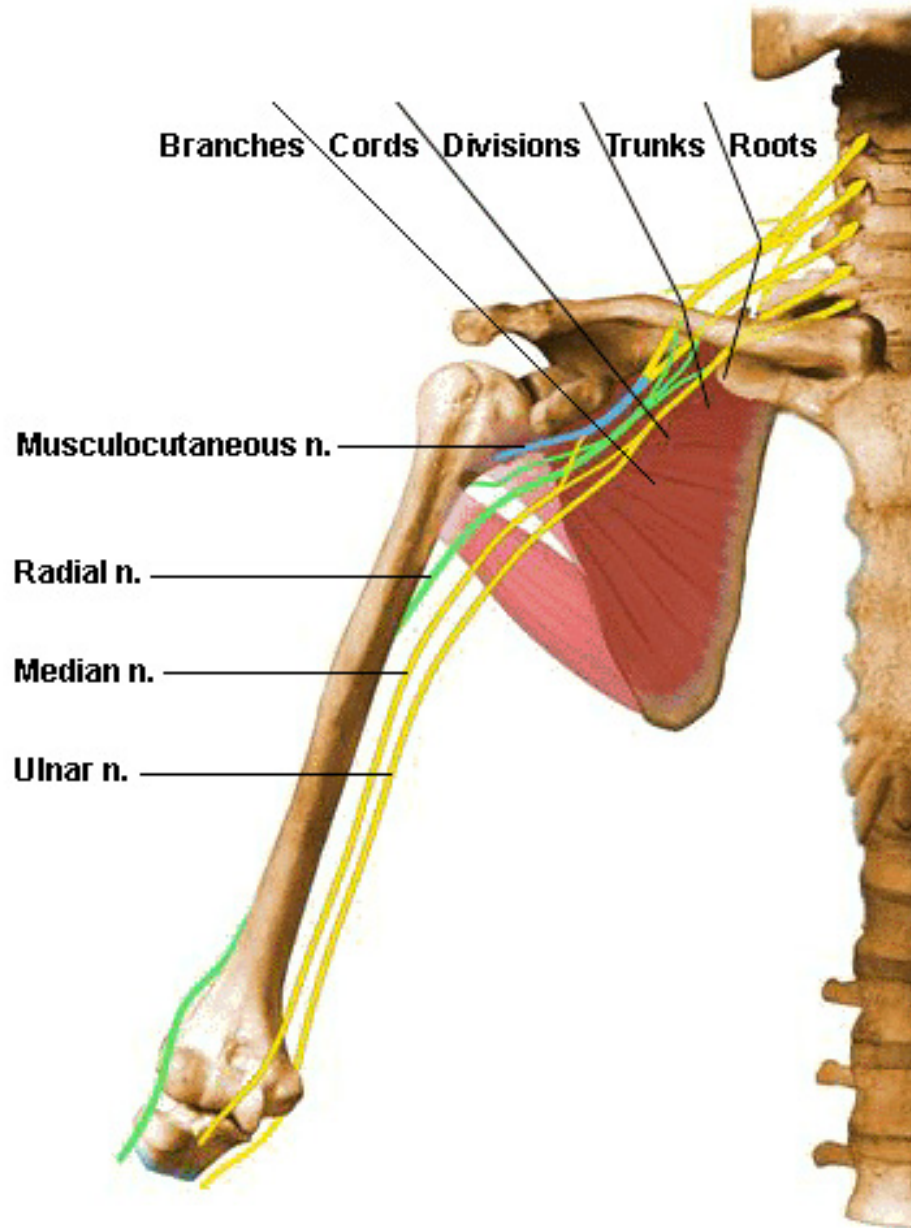

# Brachial Plexus

# Vessels

**Subclavian artery**

**Axillary artery  
(divided in thirds  
by the pectoralis  
minor)**

**Anterior Humeral  
circumflex artery:  
primary blood supply  
to the humeral head**





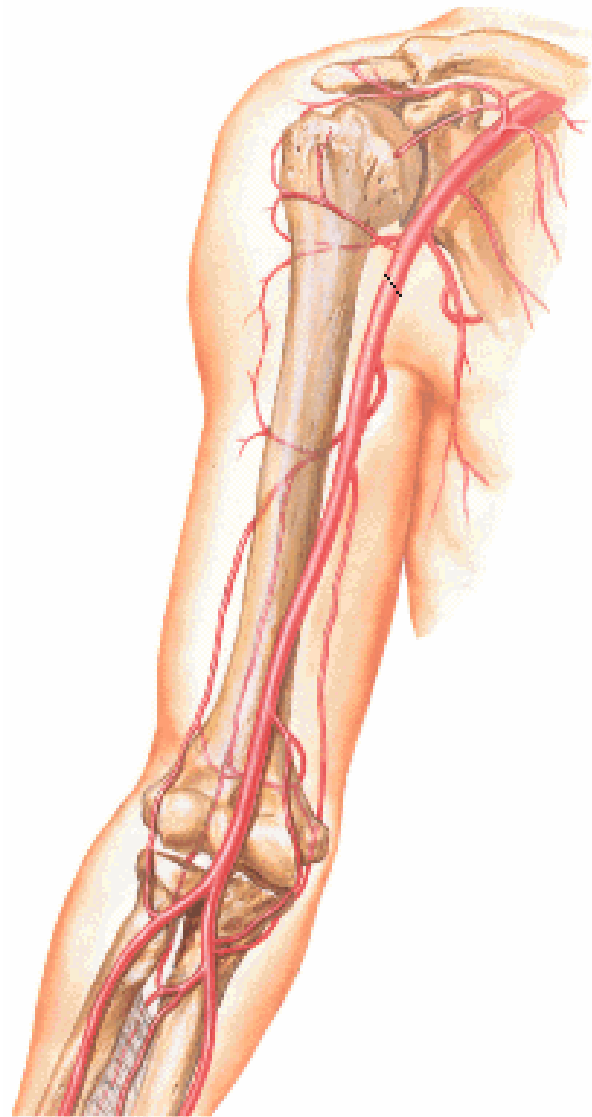

# Vessels



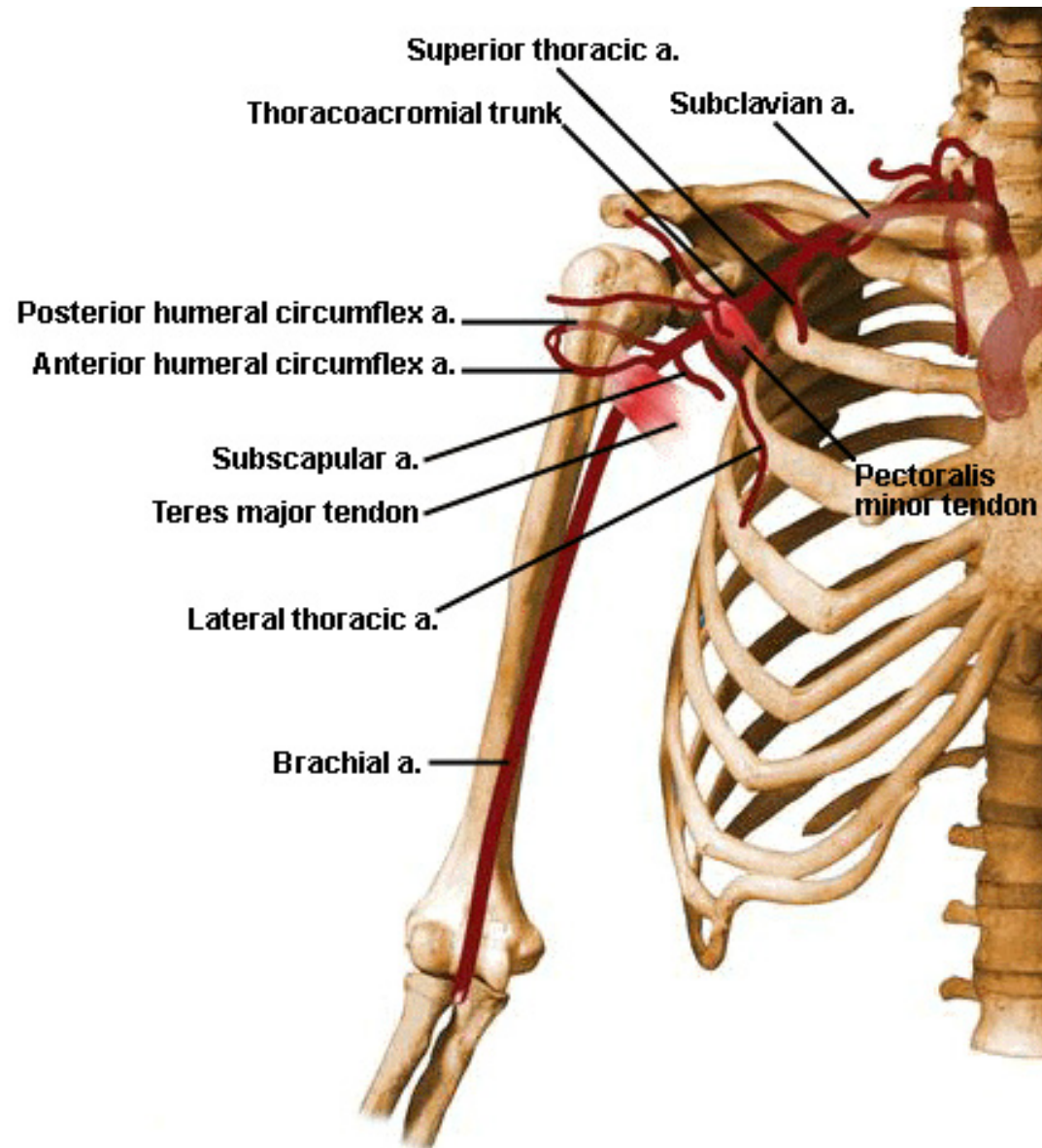

# **Range-of-motion**

<b>Abduction</b>	<b>170 to 180</b>
<b>Flexion and Elevation</b>	<b>160 to 180</b>
<b>Scapular Elevation</b>	<b>170 to 180</b>
<b>Lateral (External) Rotation</b>	<b>80 to 90</b>
<b>Medial (Internal ) Rotation</b>	<b>60 to 100</b>



# **Range-of-motion**

**...Cont'**

<b>Extension</b>	<b>50 to 60</b>
<b>Adduction</b>	<b>50 to 75</b>
<b>Horizontal AB/ADduction</b>	<b>130</b>
<b>Circumduction</b>	<b>200</b>

# Neurovascular Examination

## Sensation

**Axillary nerve  
(C5) lateral  
arm**



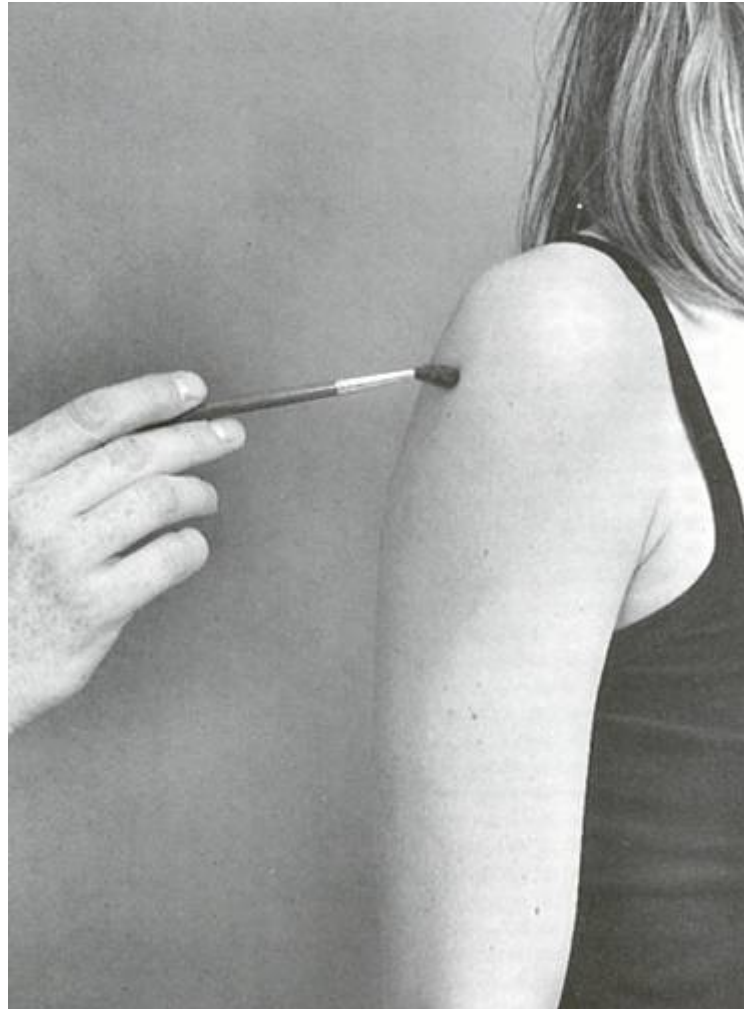

# **Reflexes**

## **Reflexes**

**Biceps (C5)**

**Brachioradialis (C6)**

**Triceps (C7)**

# Reflexes

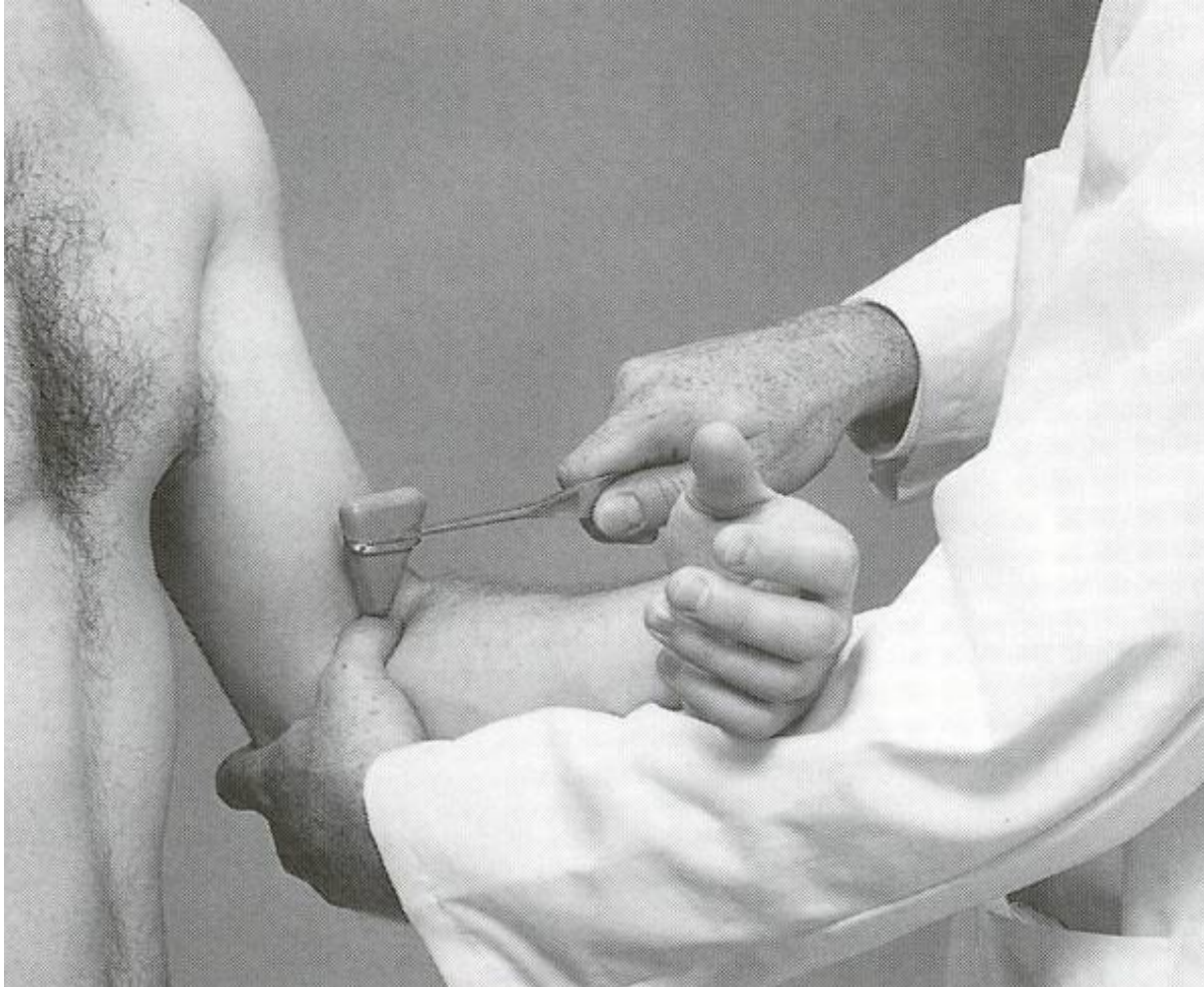

**Biceps  
(C5)**

# Reflexes



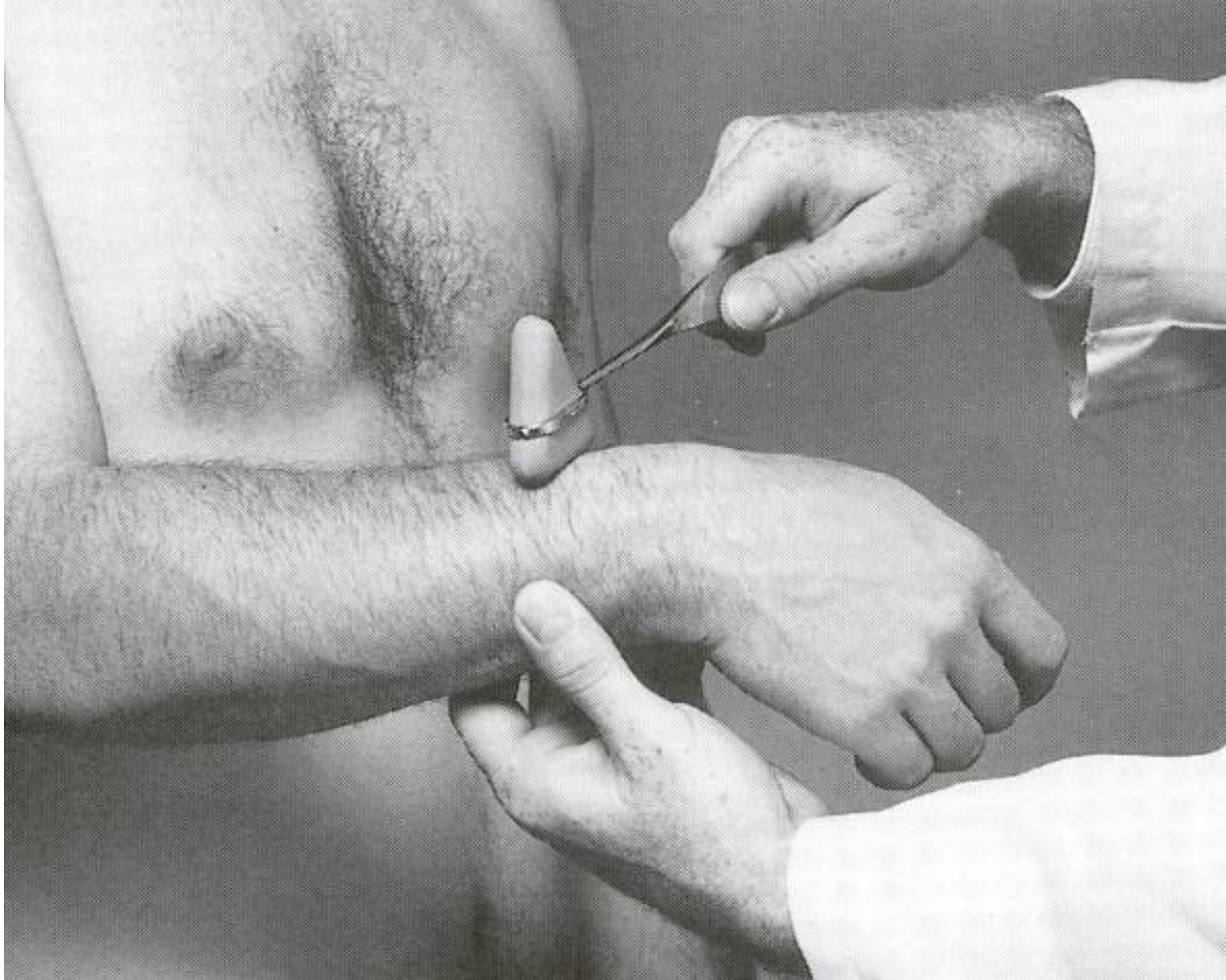

**Brachio-  
Radialis  
(C6)**



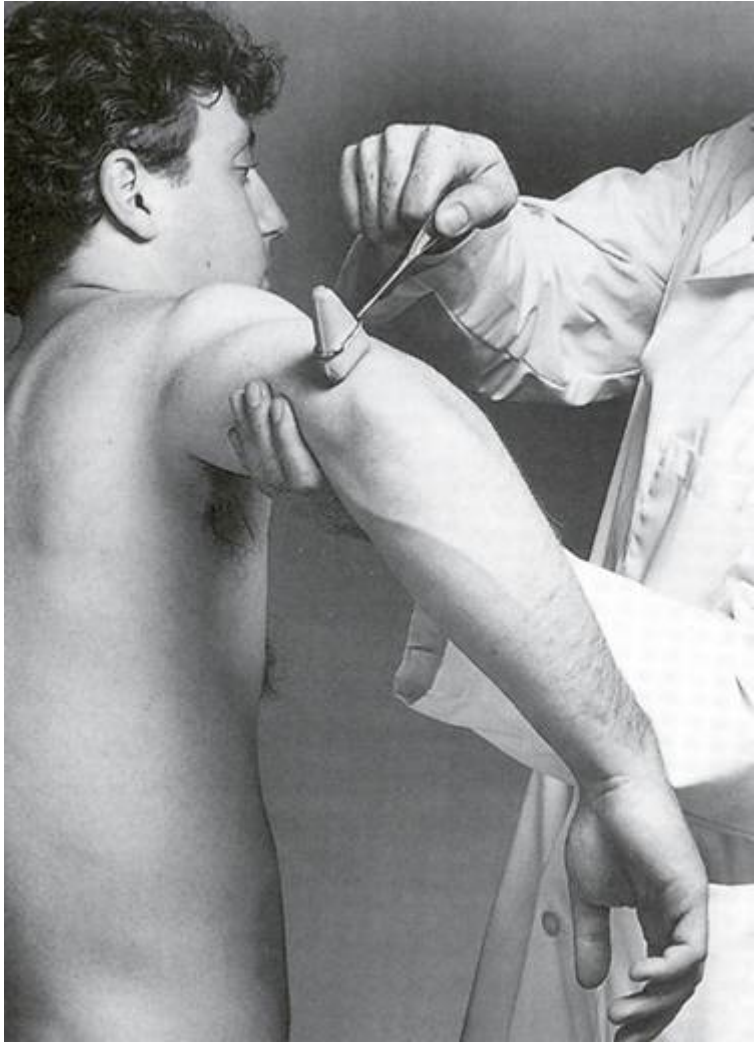

# **Reflexes**

**Triceps  
(C7)**



# Dislocations/Separations

**Definition: Complete or incomplete loss of congruity of a joint**

**Synonyms**

**Subluxation**

**Multi-directional**

**Instability**

**Discussion**

**Shoulder**



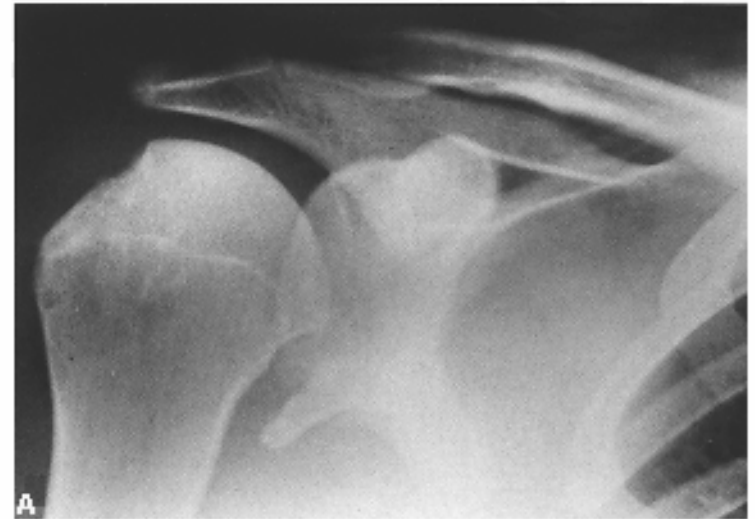

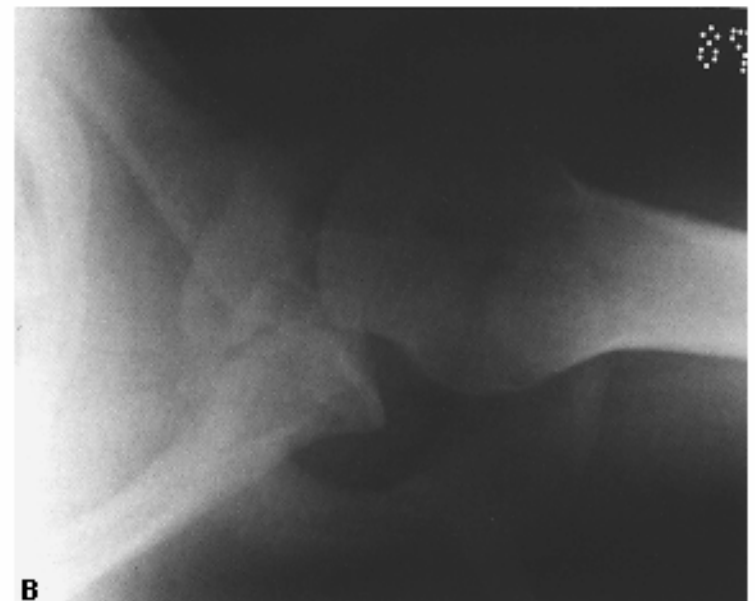

# Dislocations/Separations

## Classification

**TUBS -- Traumatic, Unidirectional,  
Bankhart lesion, Surgery**

# Dislocations/Separations

## Classification

**AMBRI -- Atraumatic, Multi-directional, Bilateral, Rehabilitation, Inferior Capsular Shift**



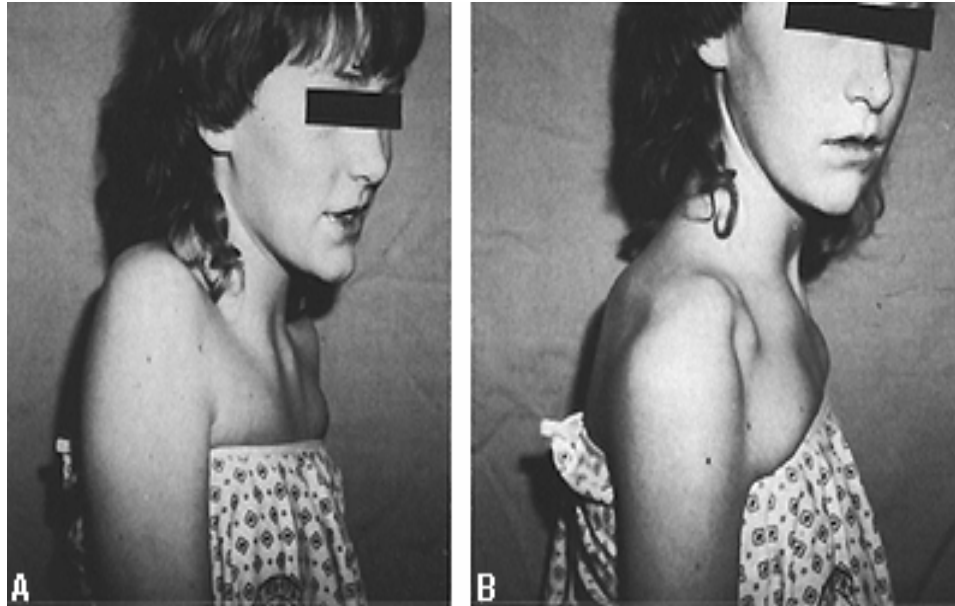

# **Dislocations/Separations**

## **Physical Exam**

- + Apprehension Test**
- + Reduction/Release Test**
- + Sulcus Sign**
- + Anterior/Posterior  
Translation/Drawer Test**
- + Jerk Test**

# Dislocations/Separations

## Physical Exam

### Apprehension Test



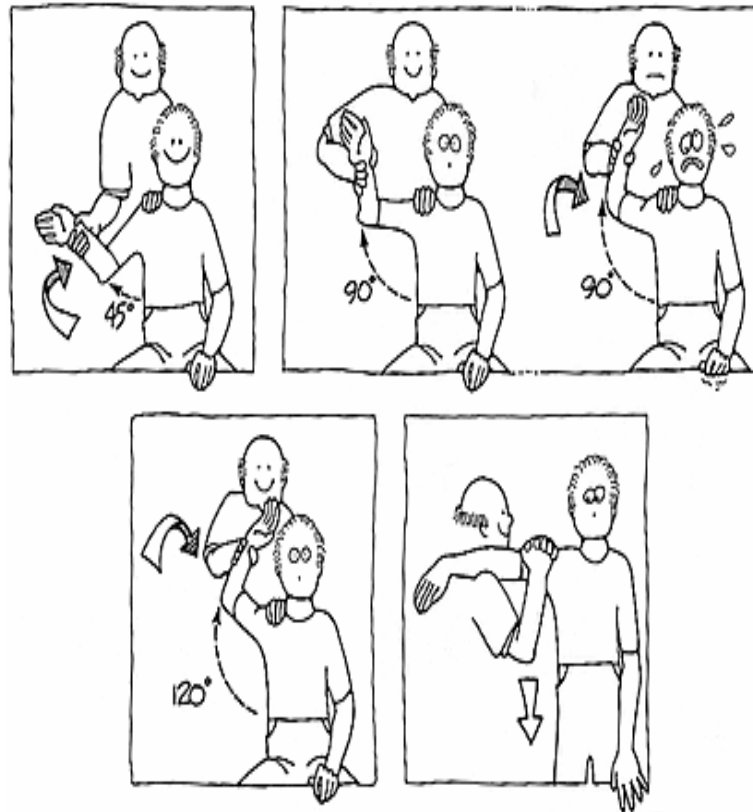

# Apprehension Test



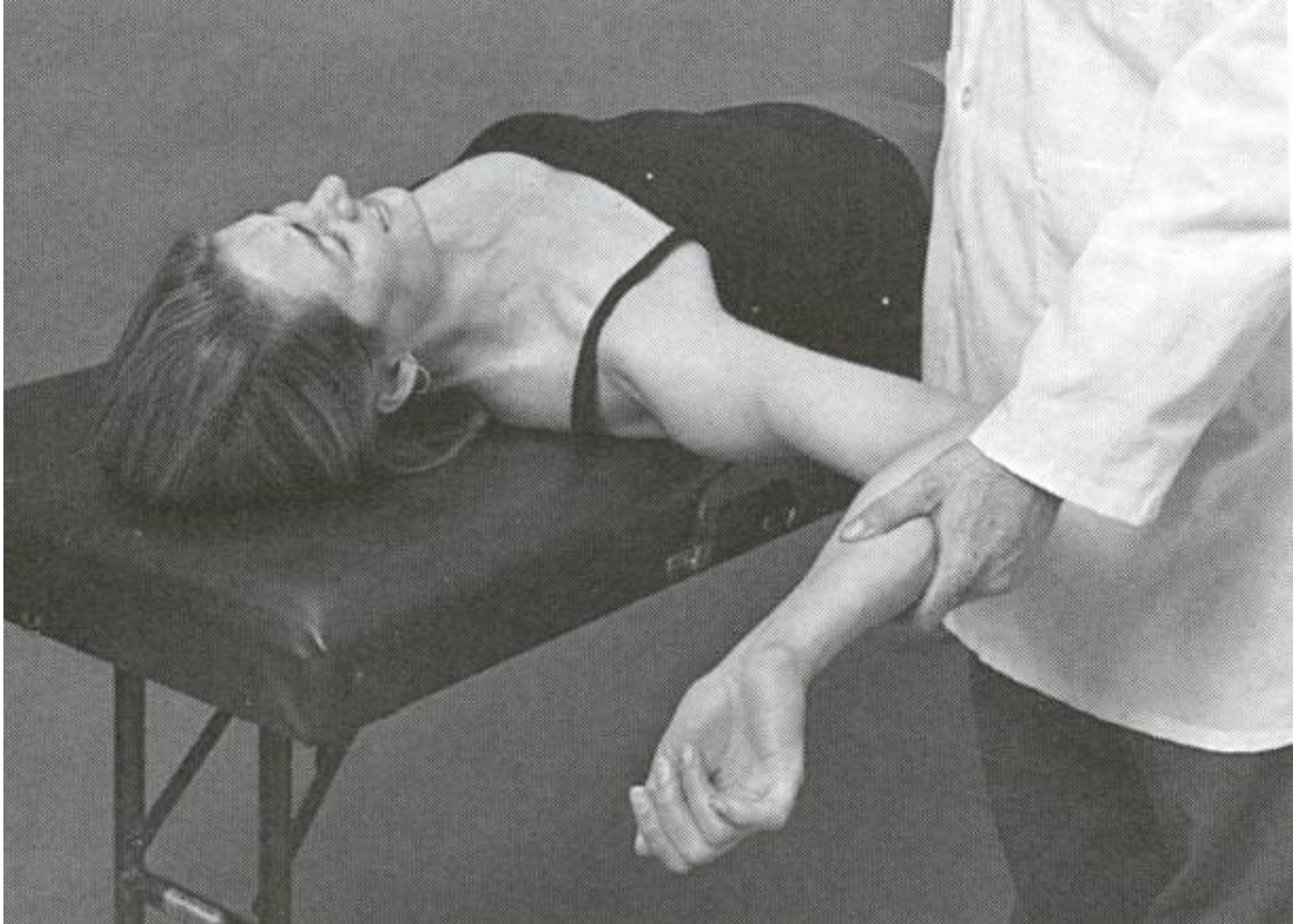

# Relocation/Release



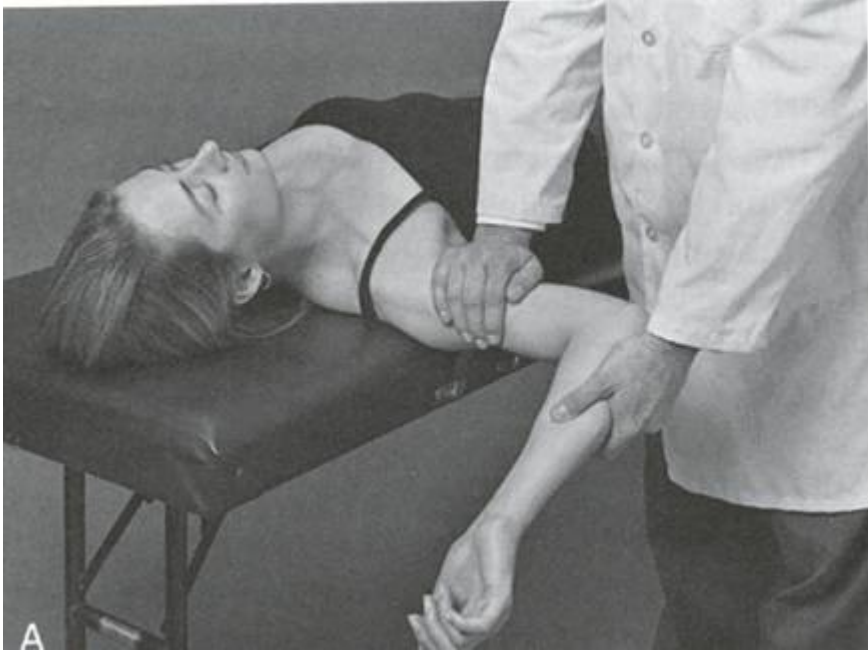

**Relocation**

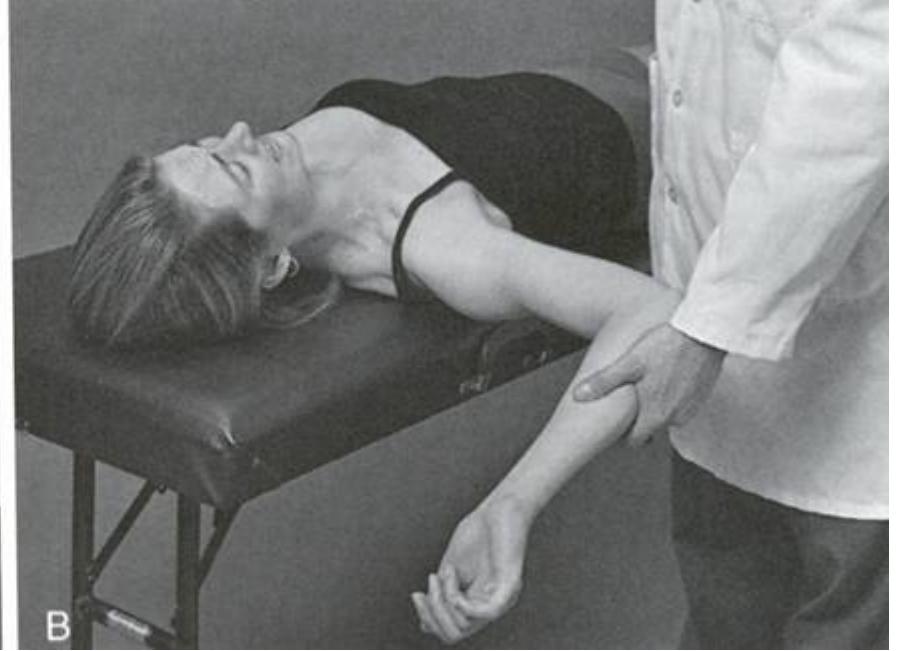

**Release  
(Apprehension Test)**

# Dislocations/Separations

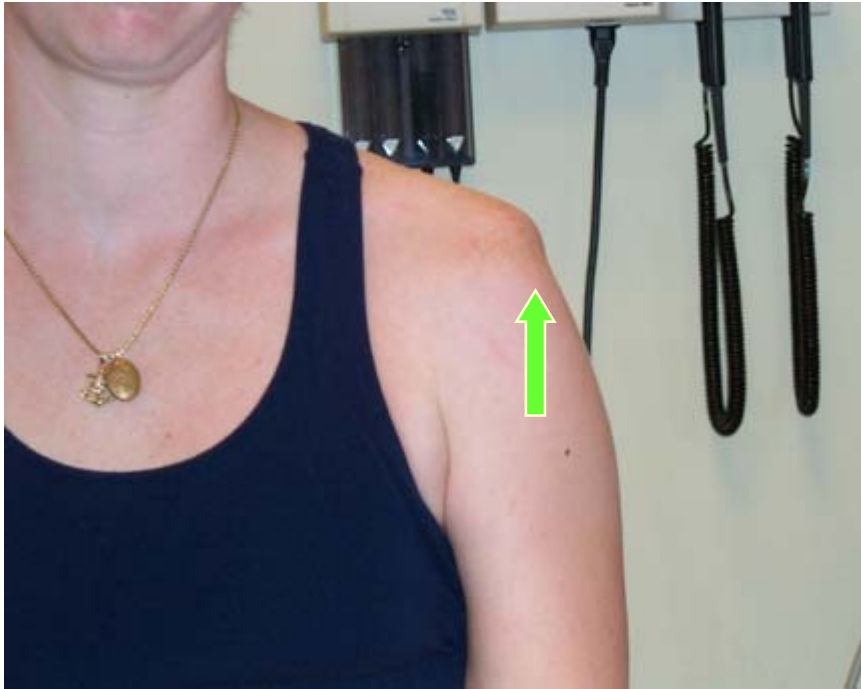

**Sulcus Sign**



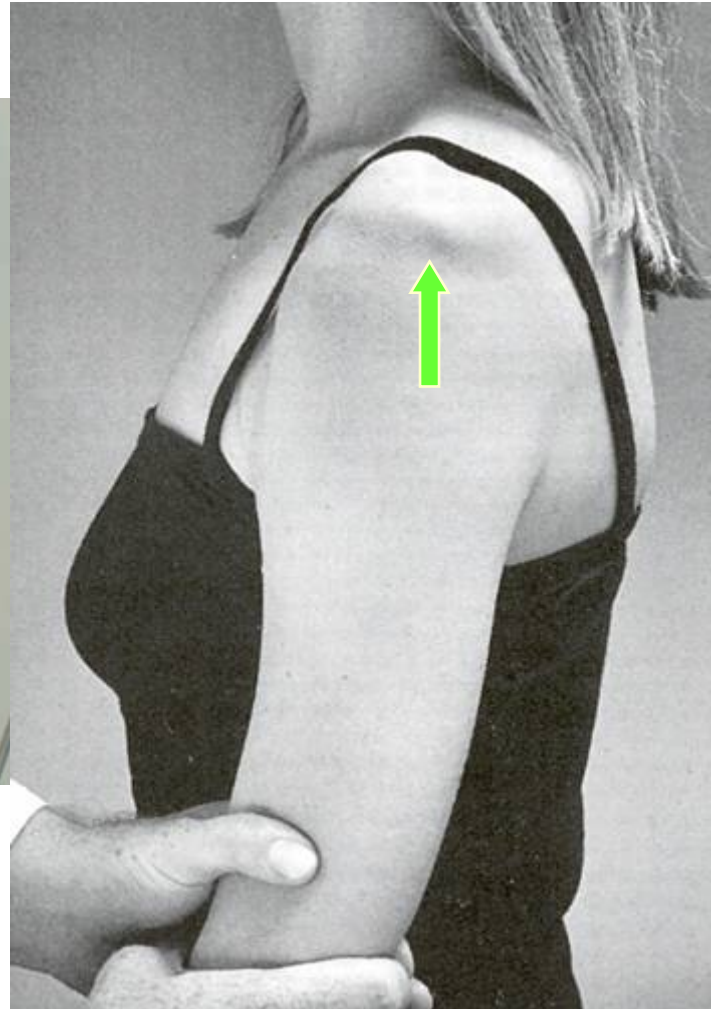

# Dislocations/Separations



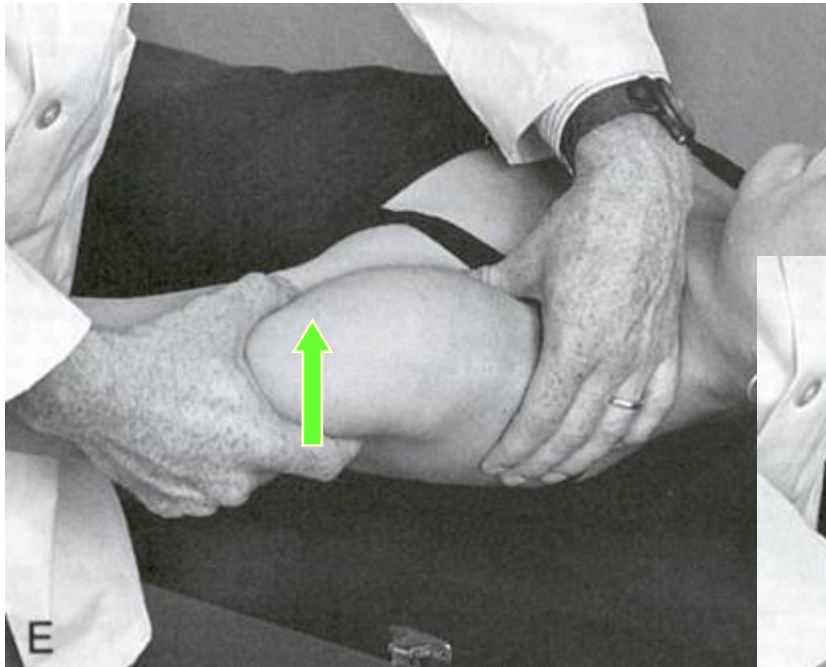

**Anterior  
Translation**

**Posterior  
Translation**



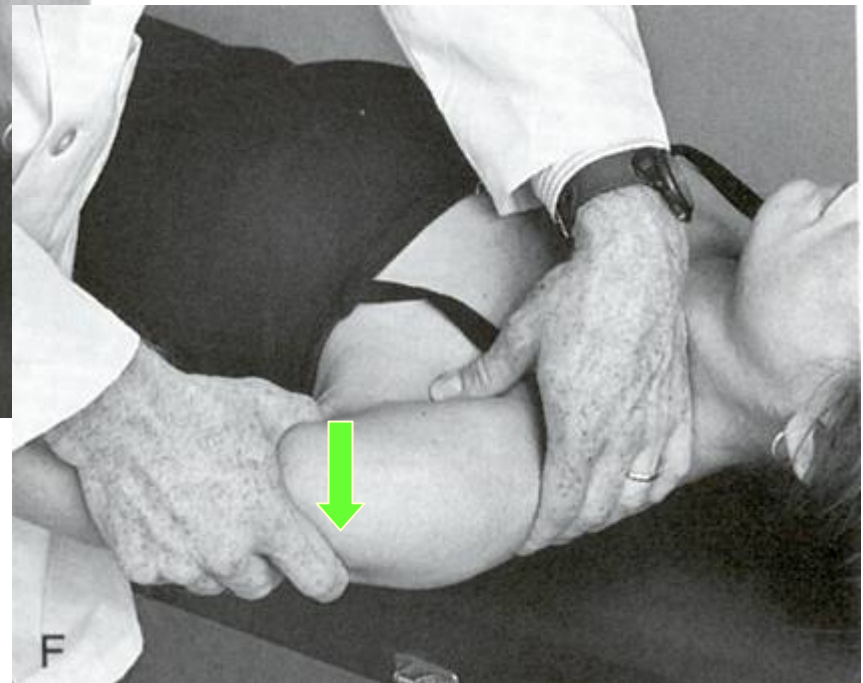

# Dislocations/Separations

## Jerk Test





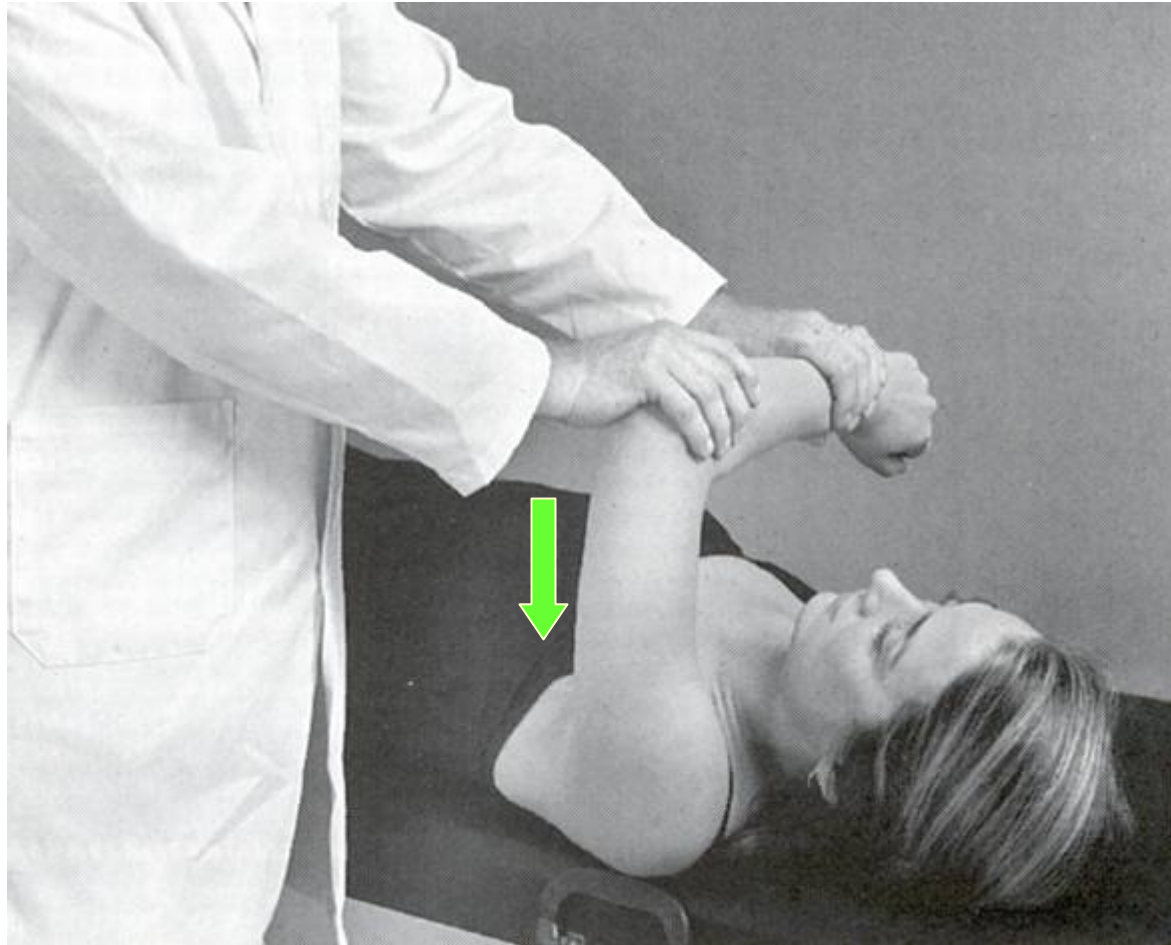

# **Associated Injuries**

**Hill- Sachs defect - impression fracture in the posterolateral humeral head**

**Bony Bankhart lesion - anterior inferior glenoid rim injury**

**Greater tuberosity fracture - especially in older patients**

POSTERIOR

Hill-Sachs defect from  
anterior glenohumoral  
dislocation or subluxation



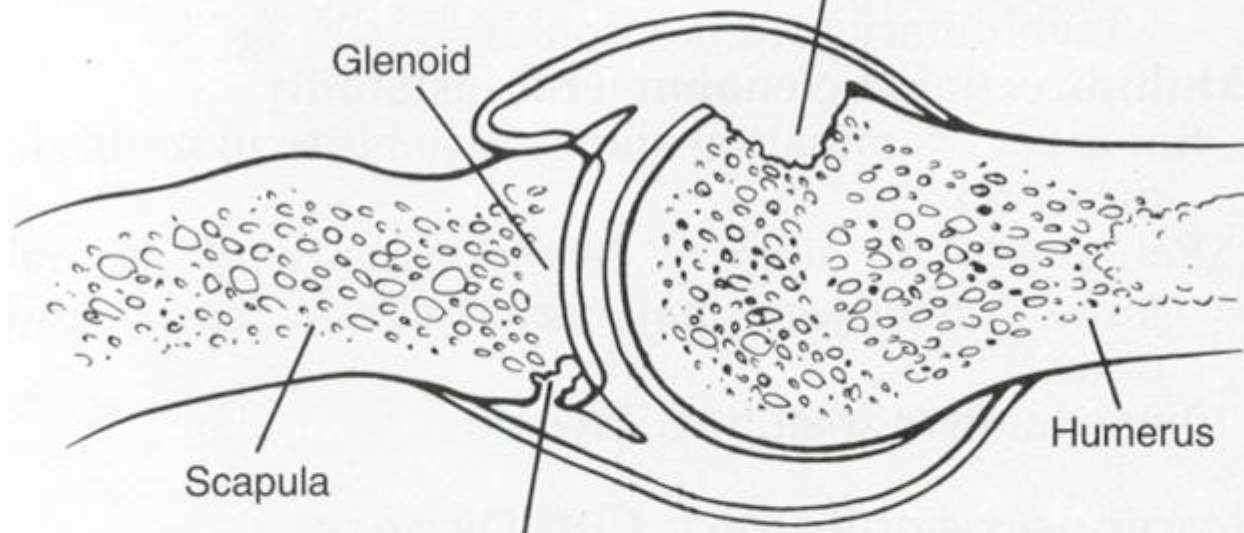

Bankart lesion may  
include a glenoid rim  
fracture

ANTERIOR

# Hill – Sachs Lesion



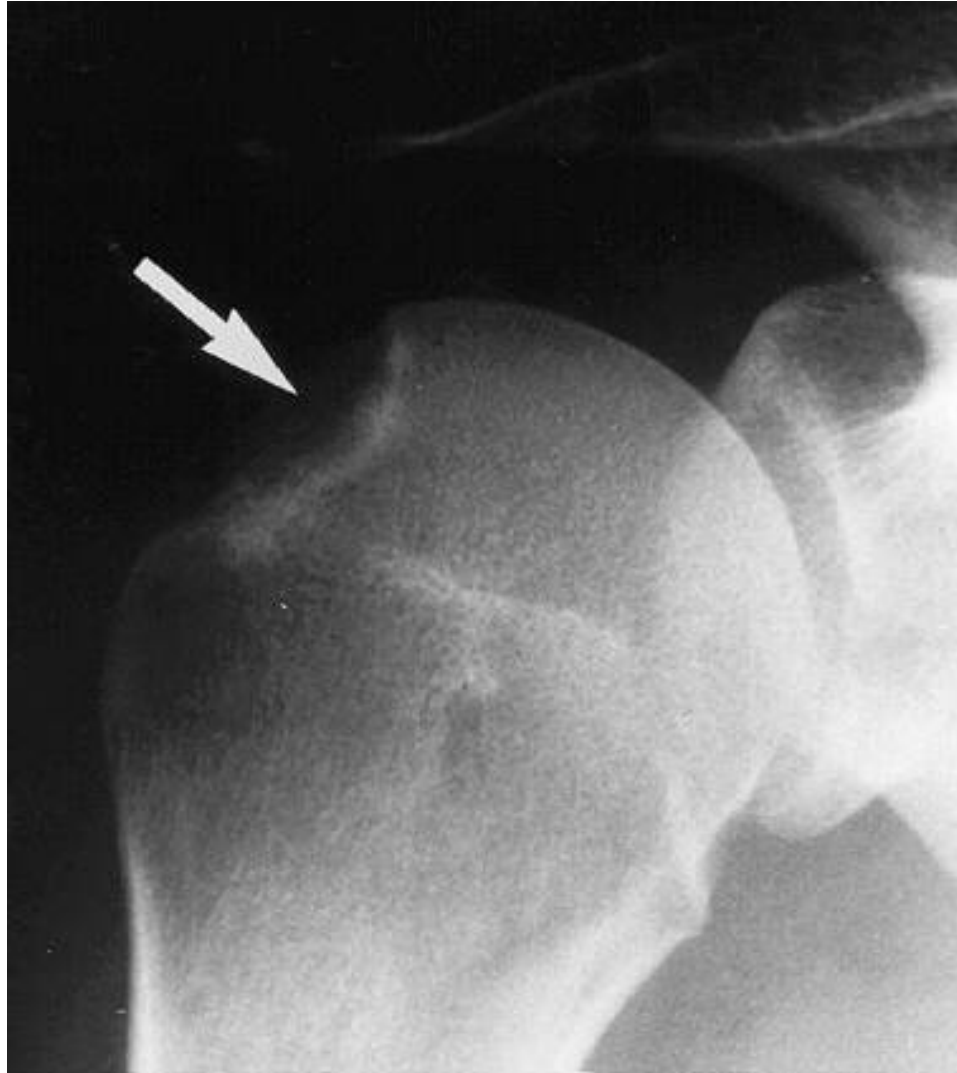

# Bony Bankhart Lesion



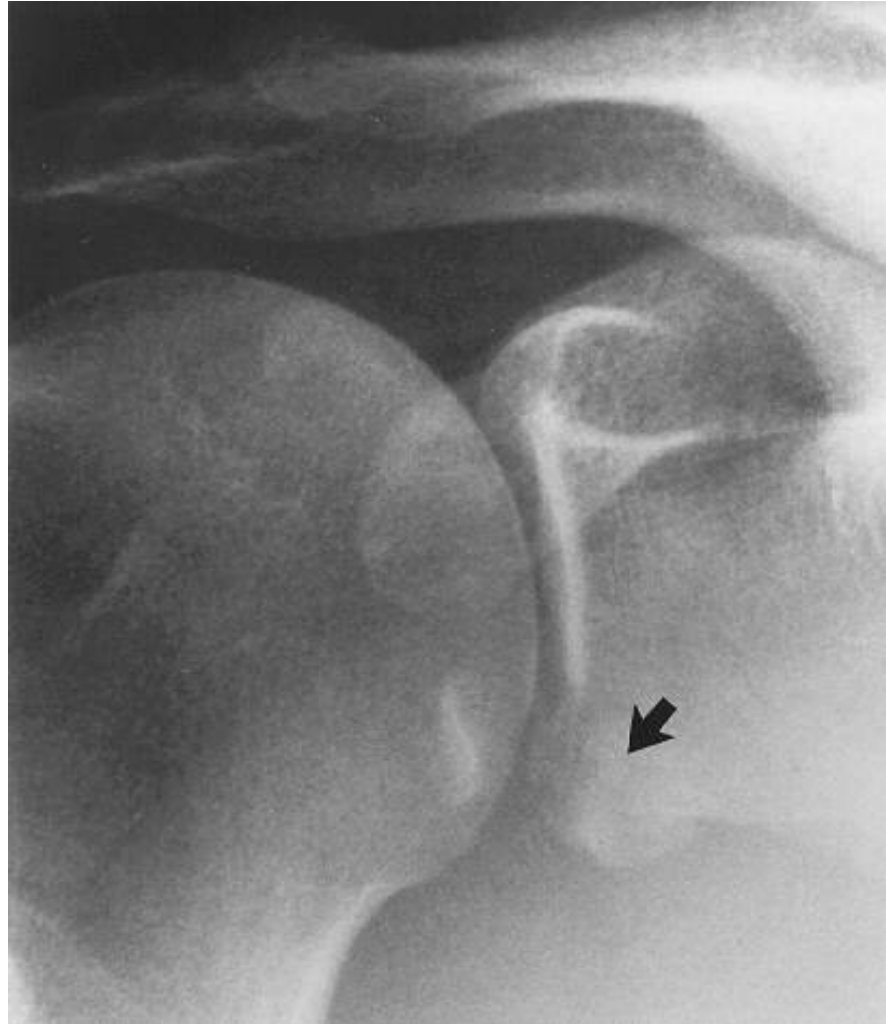

# **Associated Injuries**

## **Associated fractures:**

**Reverse Hill - Sachs defect (hatchet - shaped anterior humeral head impression fracture)**

**Reverse Bankart lesion (posterior glenoid rim)**

**Lesser tuberosity fracture**



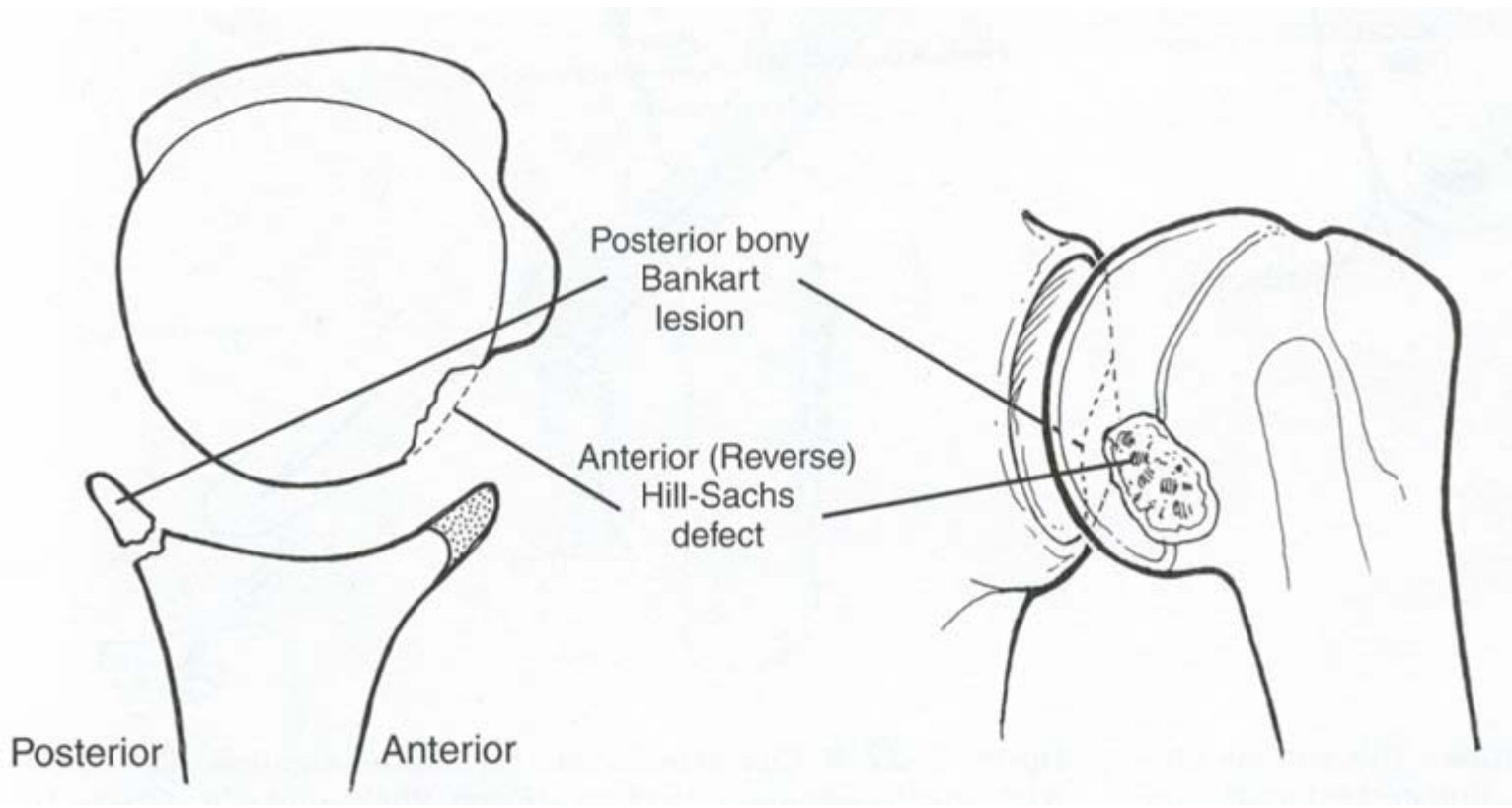

# Dislocations/Separations

**Treatment for Acutely**

**Reduction**

**Sling/Immobilizer**

**x 4-6 wks**

**Physical Therapy**



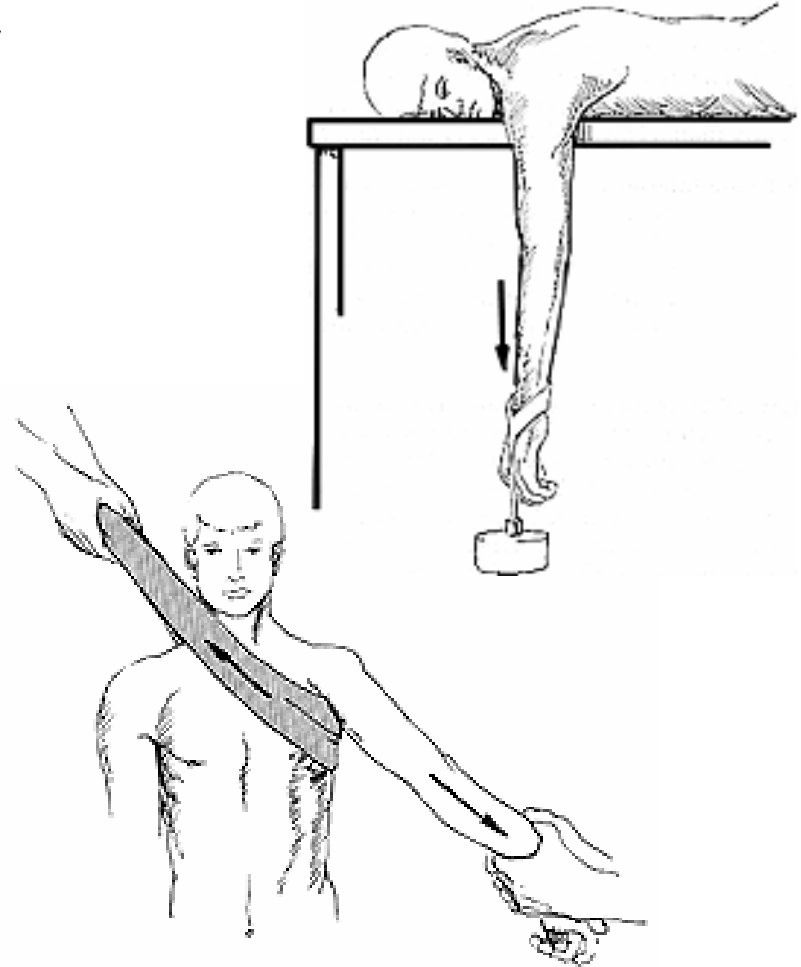

# Dislocations/Separations





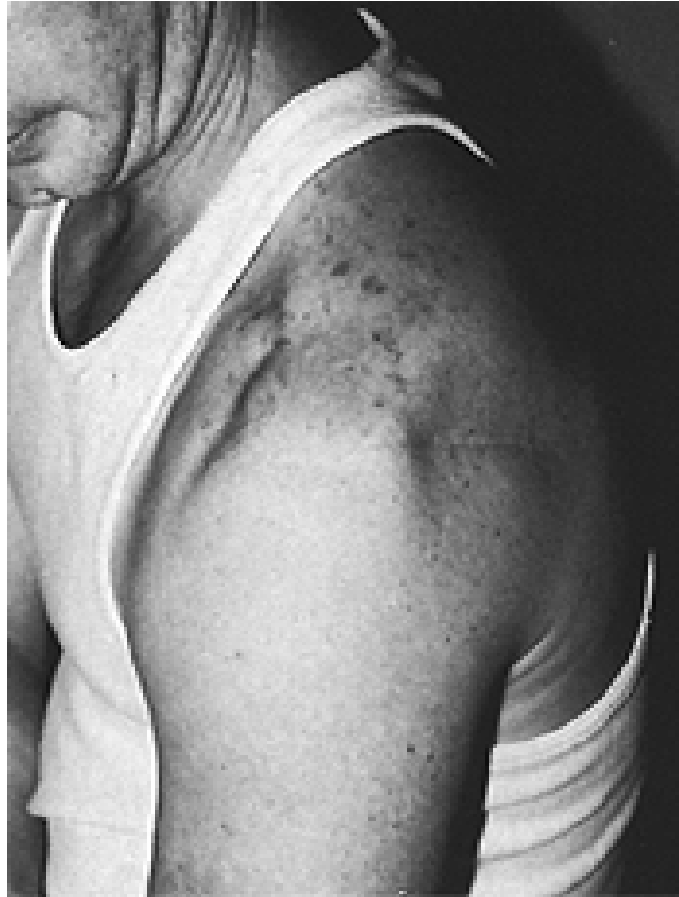

# Dislocations/Separations

**Physical Therapy**  
**Acutely**  
**Codman's**  
**Exercises**  
**Wand**  
**Exercises**



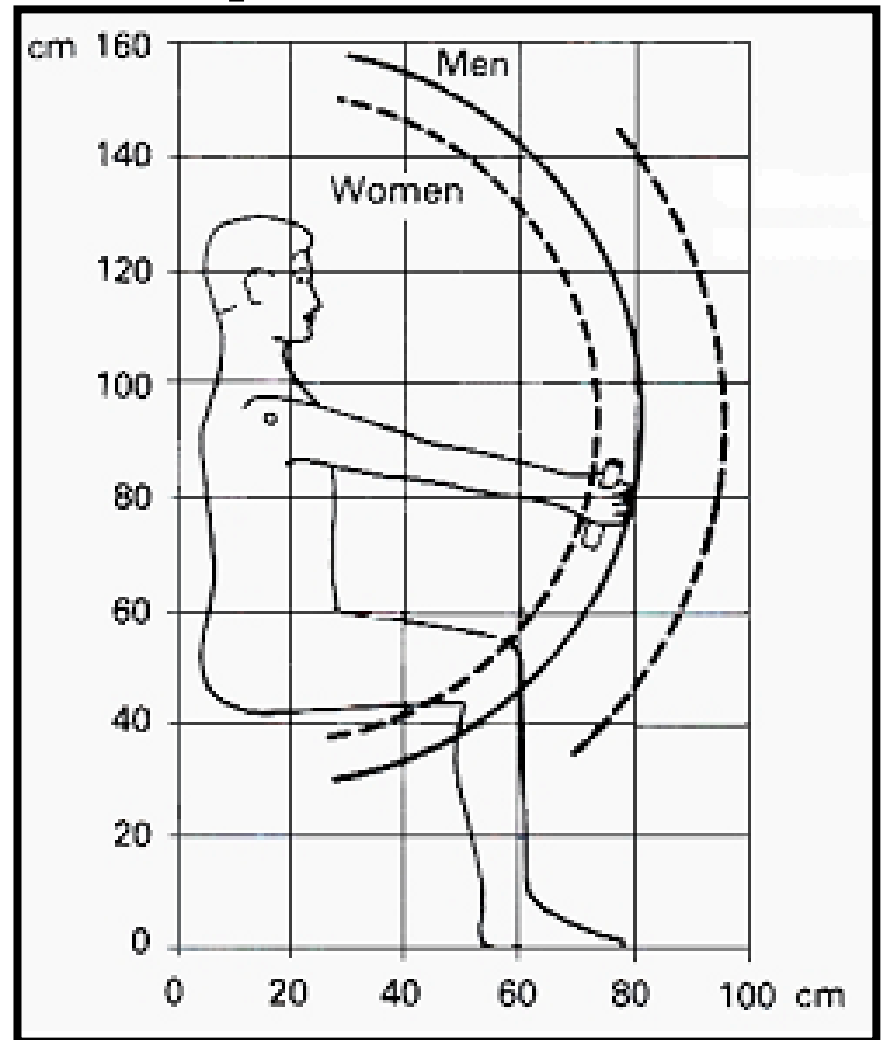

# **Dislocations/Separations**

## **Physical Therapy**

### **Rotator Cuff Strengthening Exercises**

# Physical Therapy Exercises

EXERCISE 1

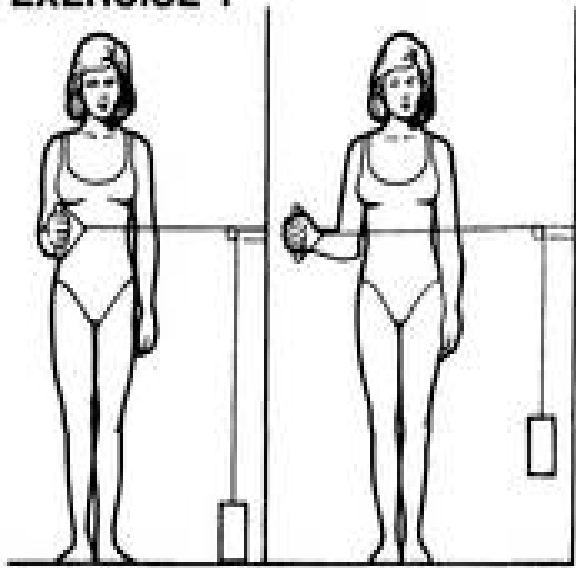

EXERCISE 2

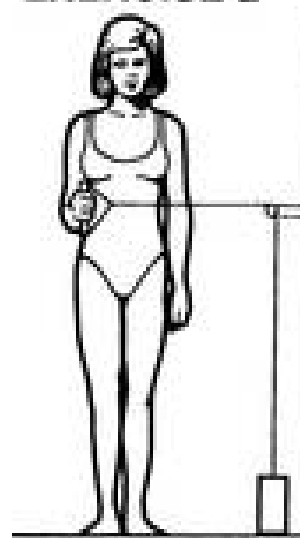

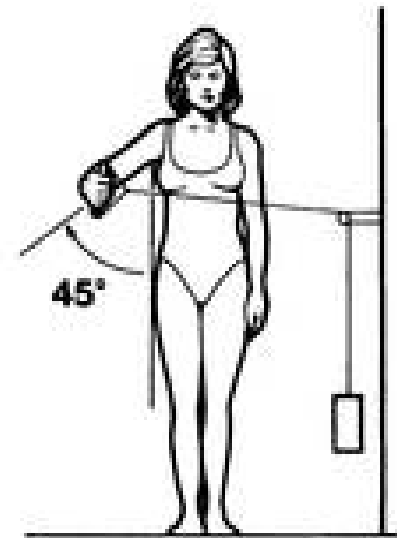

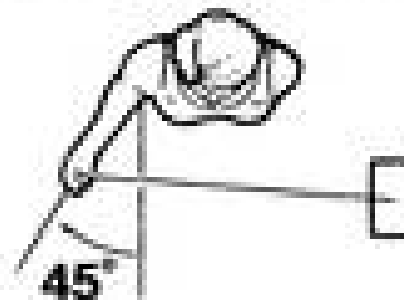

# Physical Therapy Exercises

EXERCISE 3

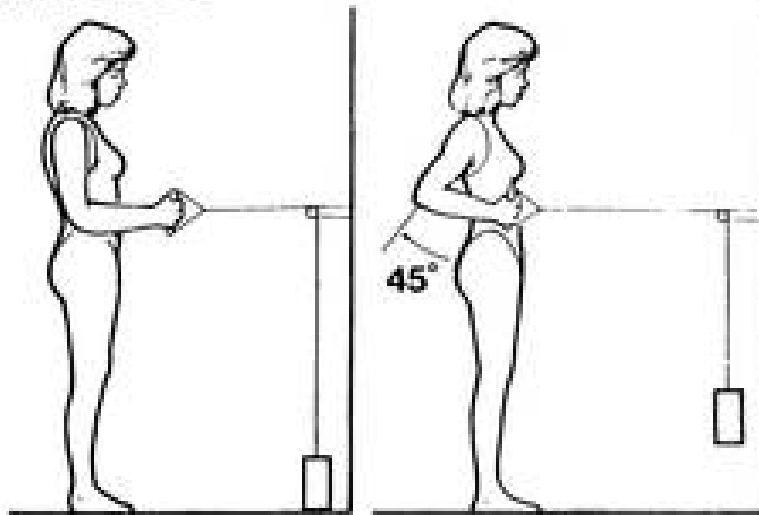

EXERCISE 4



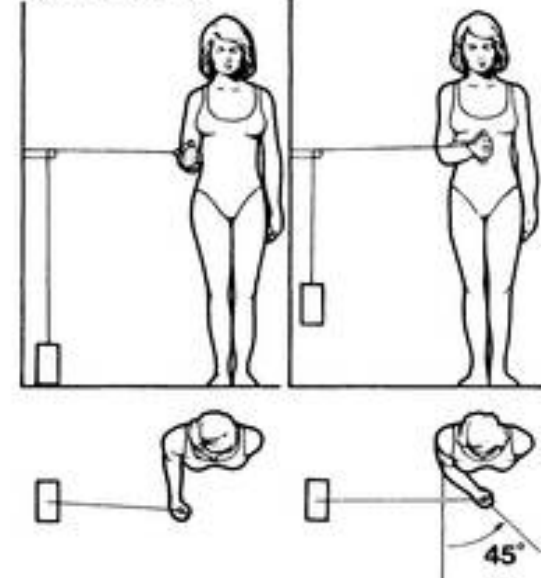

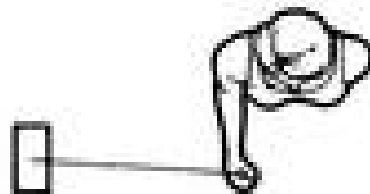

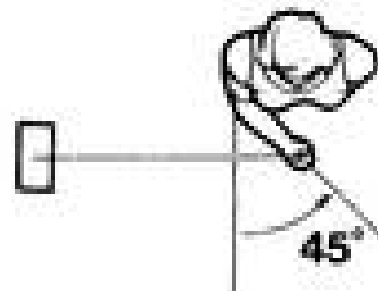

# Physical Therapy Exercises

## EXERCISE 5



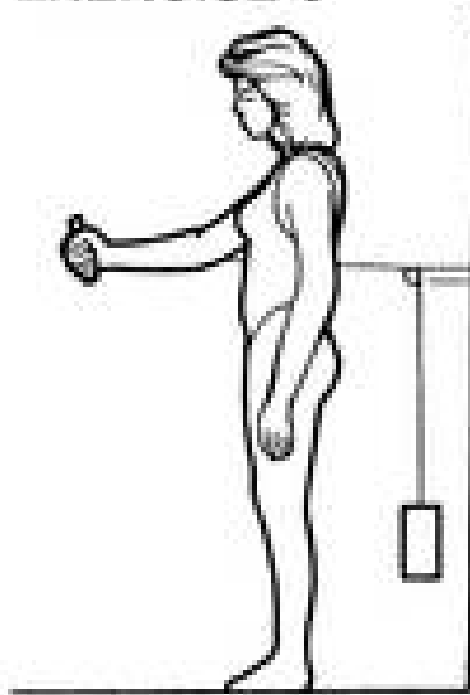

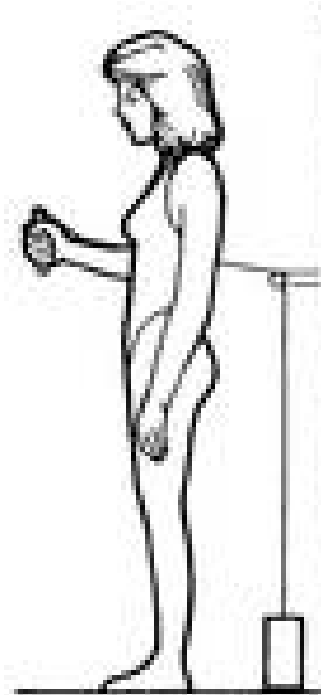

# **Dislocations/Separations**

## **Prognosis**

**If pt's age is  $< 30$ , redislocation rate is higher.....Surgery**

**If pt's age is  $> 30$ , redislocation rate is lower.....Rehabilitation**

# **Dislocations/Separations**

**Following acute injury -- Treatment based on many factors that relate to surgery**

**Atraumatic**

**Age (>35, 1st time dislocator generally does well with strengthening exercises)**

# **Dislocations/Separations**

**Additional factors include:**

**Multidirectional vs Unidirectional**

**Activity level**

**Symptoms**



# **Dislocations/Separations**

**TX -- Surgical**

**Arthroscopic**

**Bankhart repair**

**Capsular shift**

**Open**

**Bankhart repair**

**Capsular shift**

**Usually a  
combination**

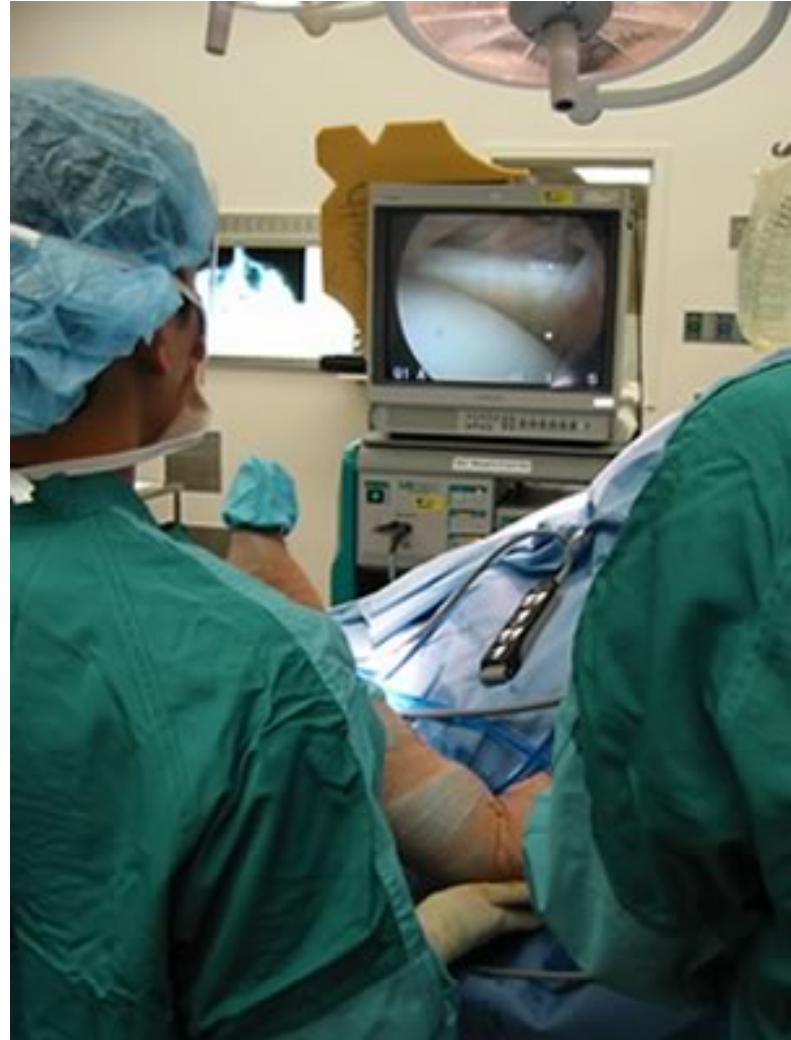

# **Anterior Dislocation**

## **Mechanism of Injury**

**Forced abduction  
and rotation**

**Signs/Symptoms –  
Acute Pain, flattened  
Deltoid, anterior  
fullness, natural  
splinting, short  
squared  
shoulder**



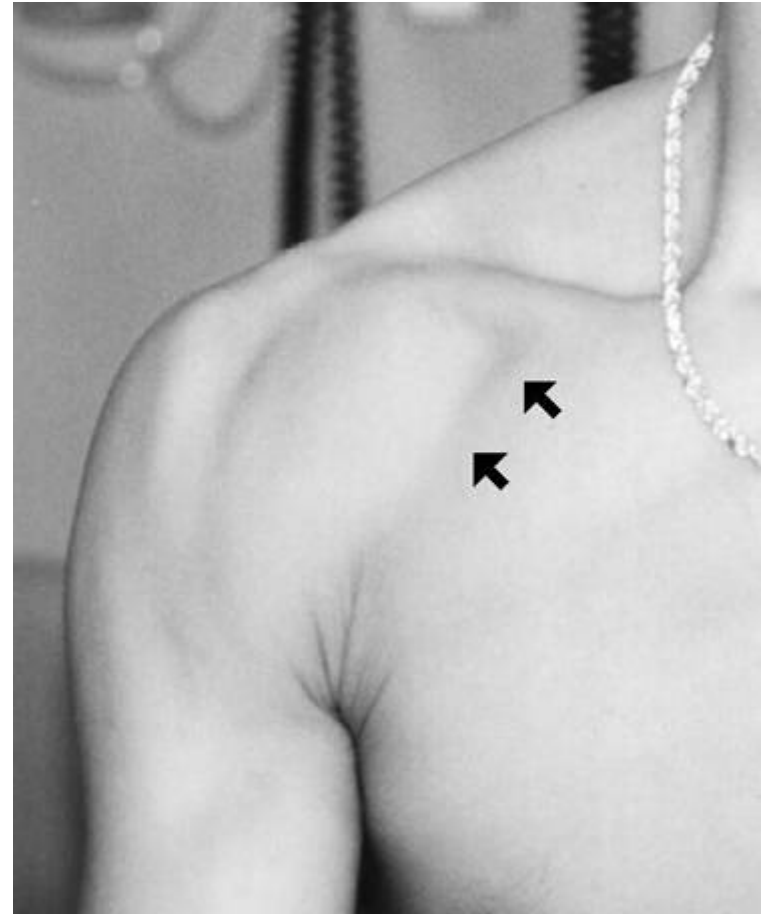

# Anterior Dislocation

**Radiology- True AP, Axillary lateral or West Point and Scapular Y views**



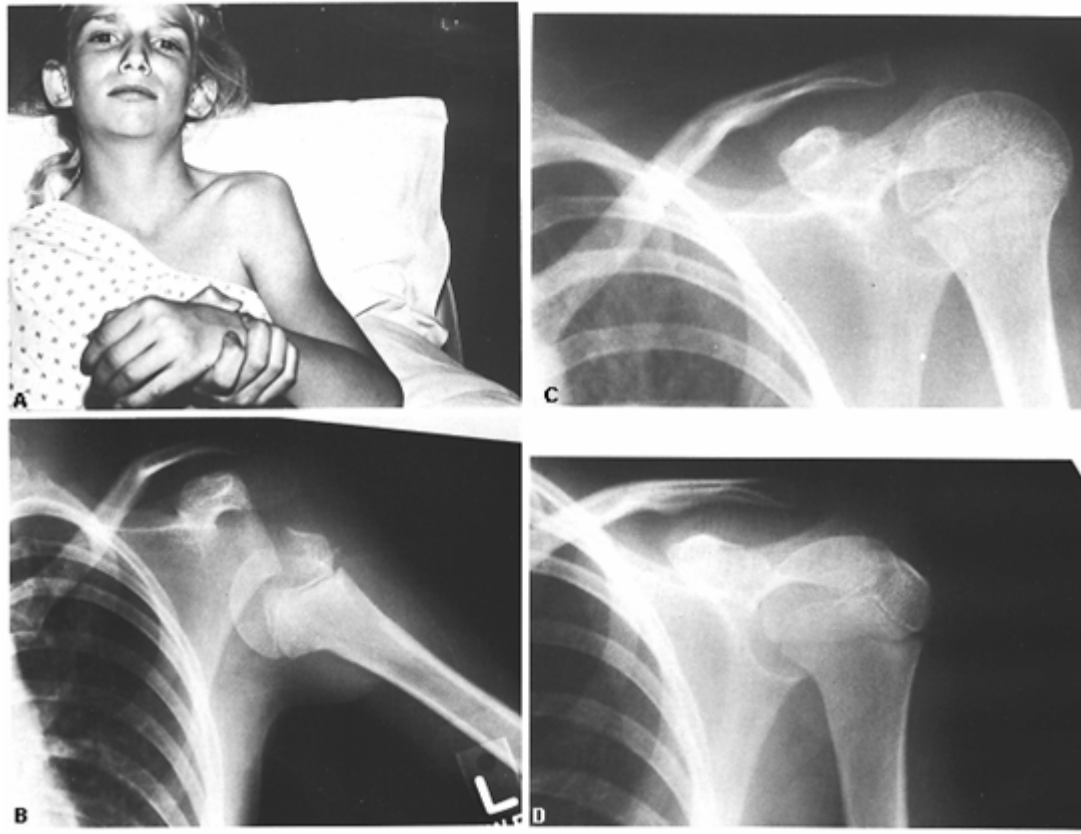

# Anterior Dislocation

## Special tests

- + Anterior drawer/translation
- + Apprehension test
- + Reduction/release test



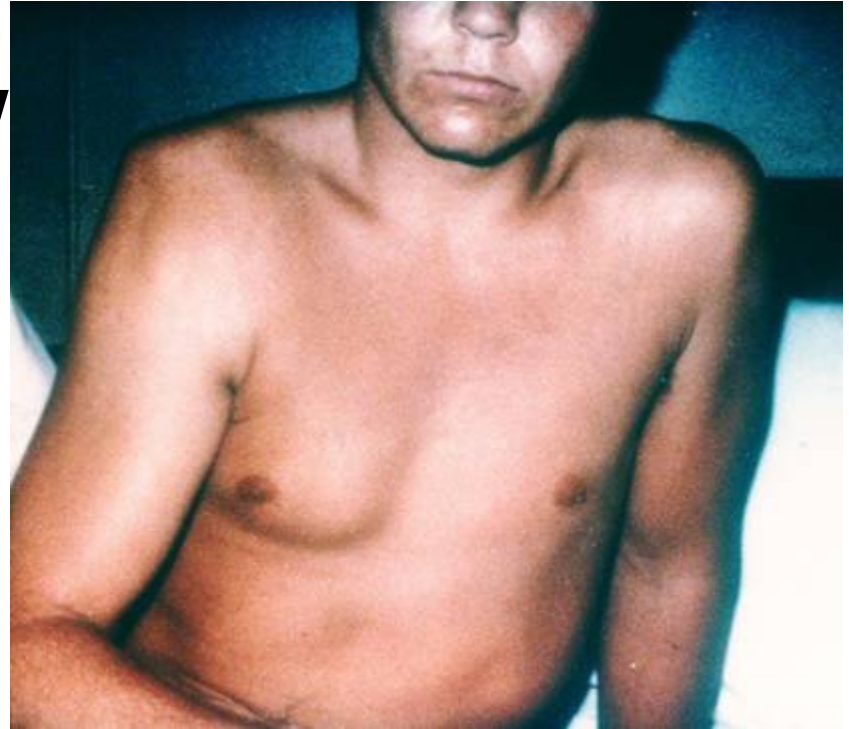

# Anterior Dislocation

## Treatment

**Immediate reduction**

**Ice, rest**

**NSAIDs, ASA,  
Tylenol®**

**Shoulder Immobilizer  
or Sling & Swathe**

**PT - early gentle ROM**



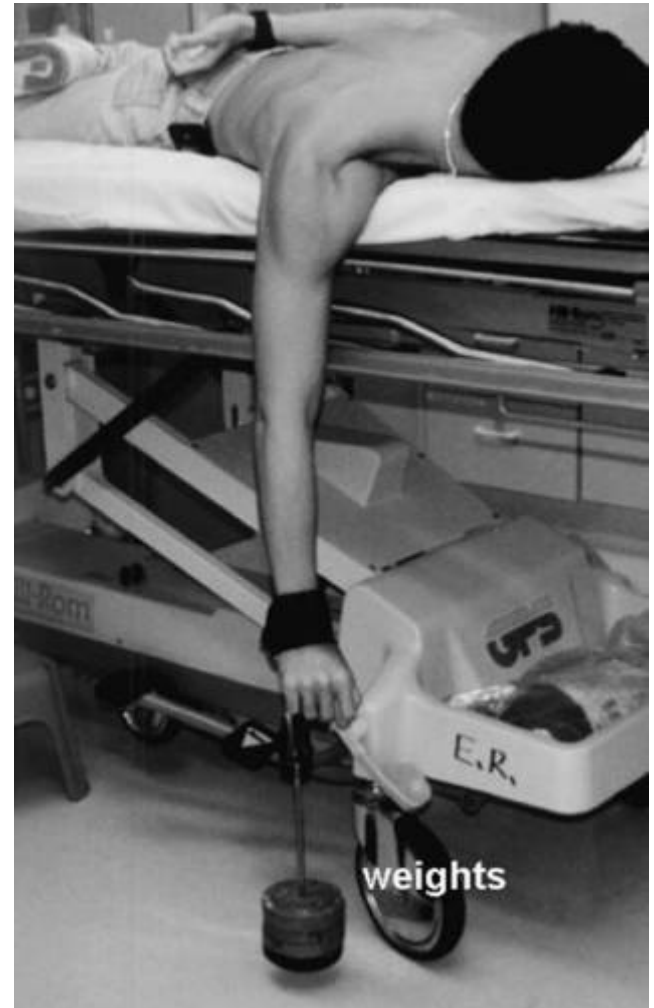

# Anterior Dislocation

Treatment -- Surgical

Arthroscopic

Bankhart repair

Capsular shift

Open

Bankhart repair

Capsular shift

Usually a combination



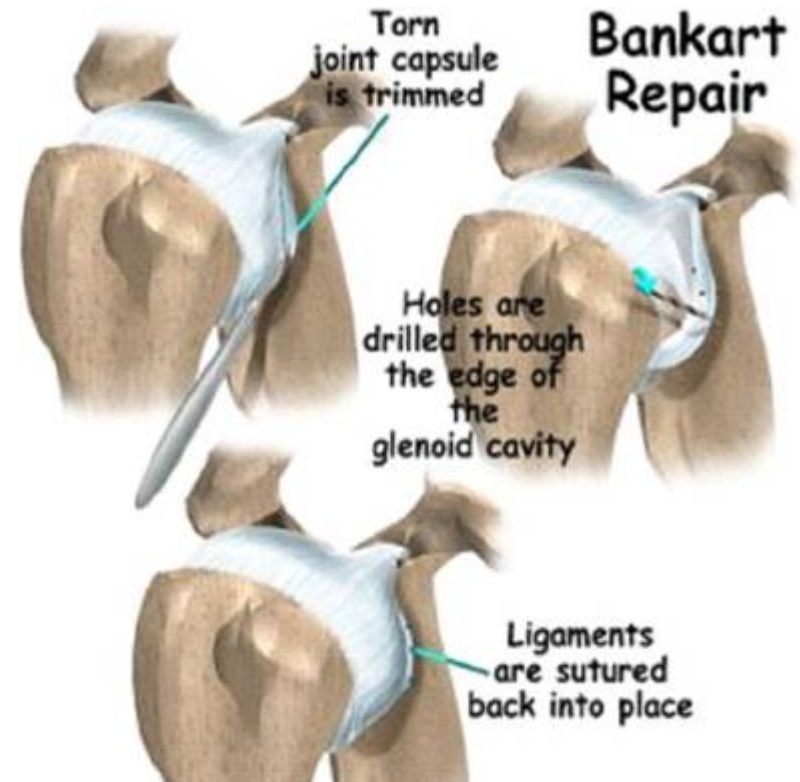

# Posterior Dislocation

**Mechanism of Injury - Fall on the adducted and internally rotated arm**



# Posterior Dislocation

**Signs/Symptoms - Severe Acute Pain, Prominent Coracoid Process, Arm will be adducted, internally rotated**





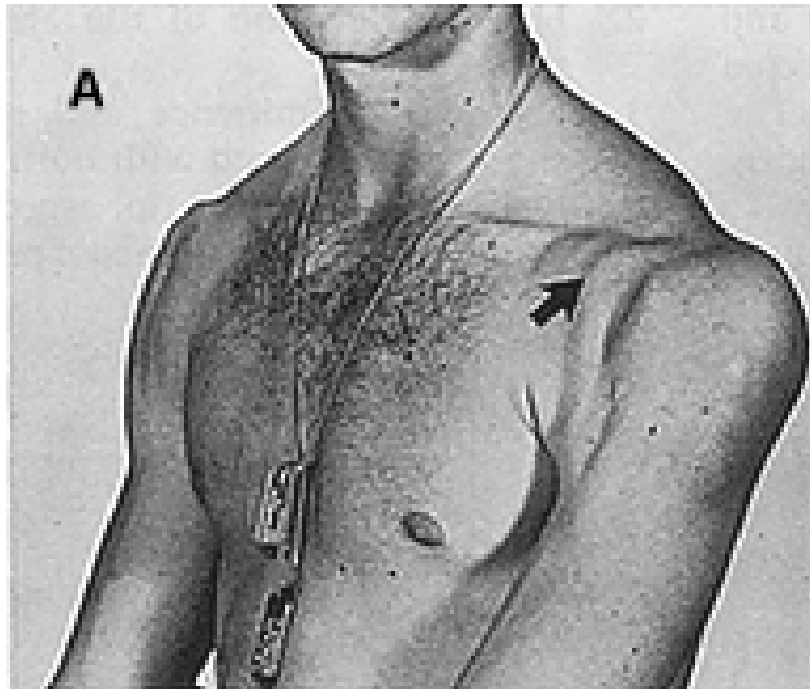

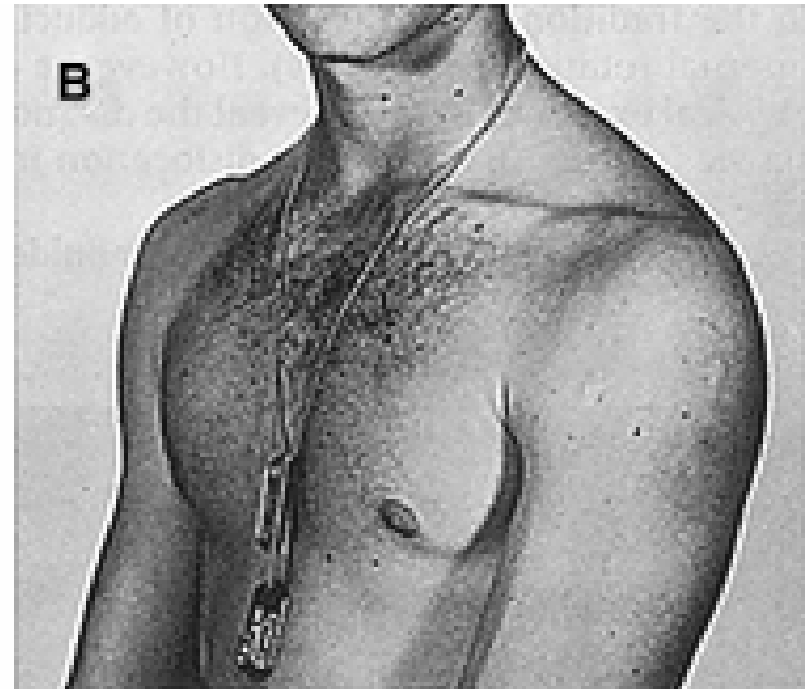

# Posterior Dislocation

**Radiology- Shoulder series will indicate head of humerus posterior to the labrum**

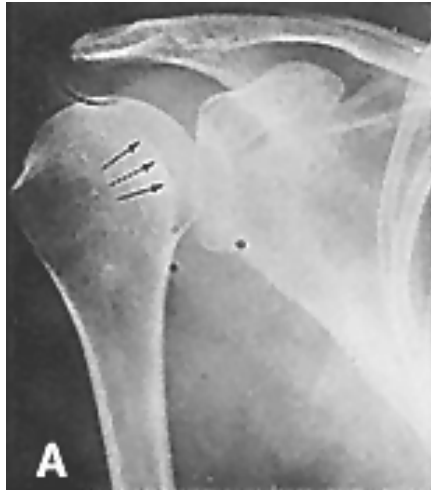

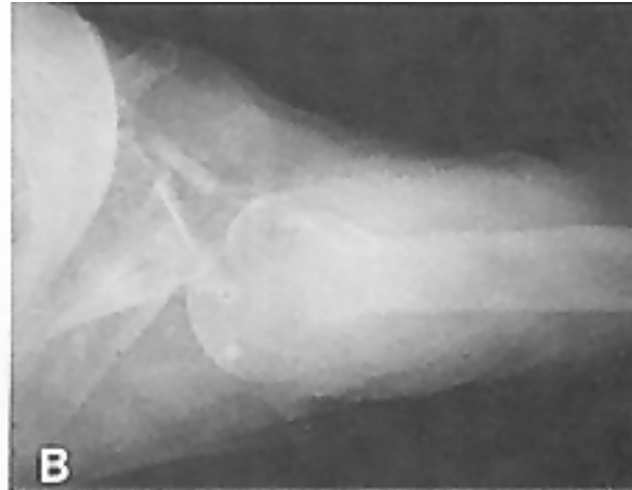

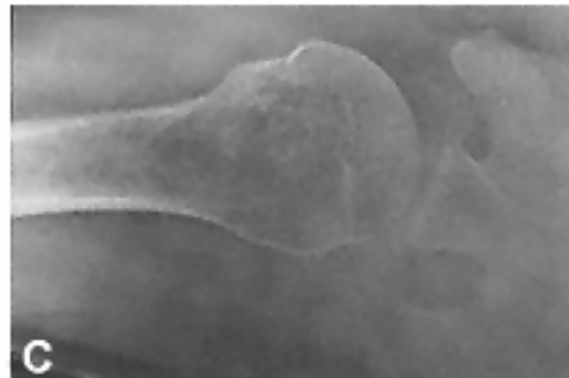

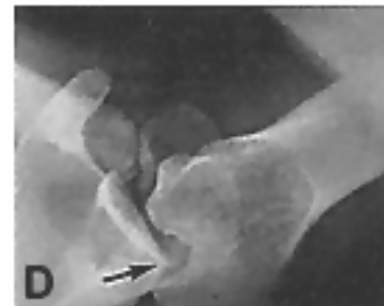

# Posterior Dislocation

**Special tests**

**+ Jerk Test**

**+ Reduction  
test**



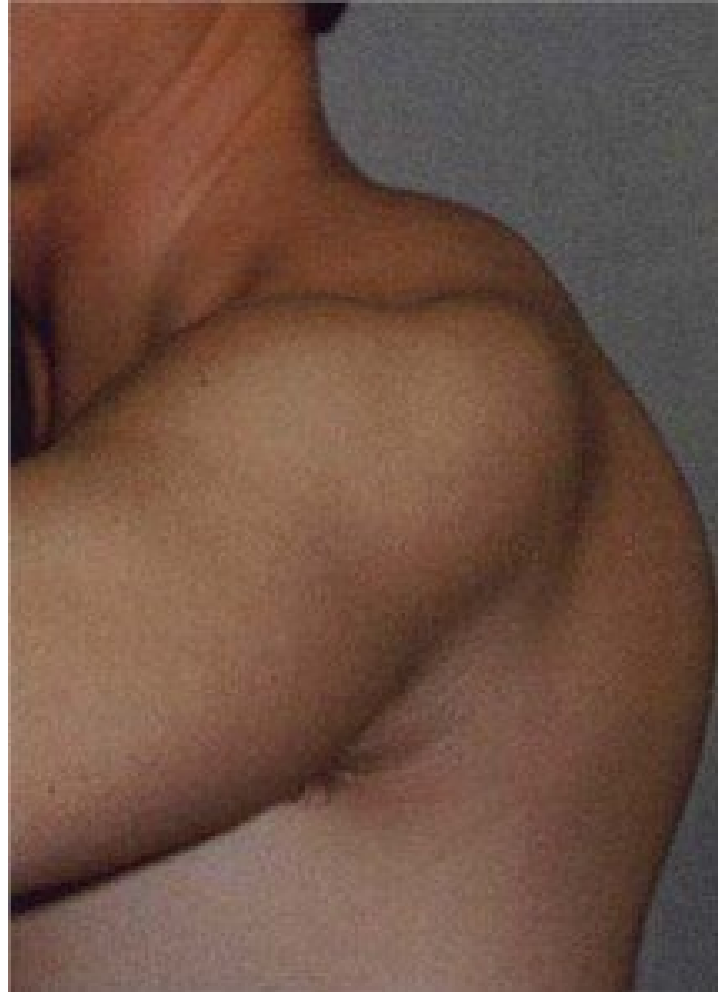

# Posterior Dislocation

## Treatment

**Immediate reduction**

**Ice, rest**

**NSAIDs, ASA, Tylenol®**

**Shoulder Immobilizer  
or Sling & Swathe**

**PT - early gentle ROM**



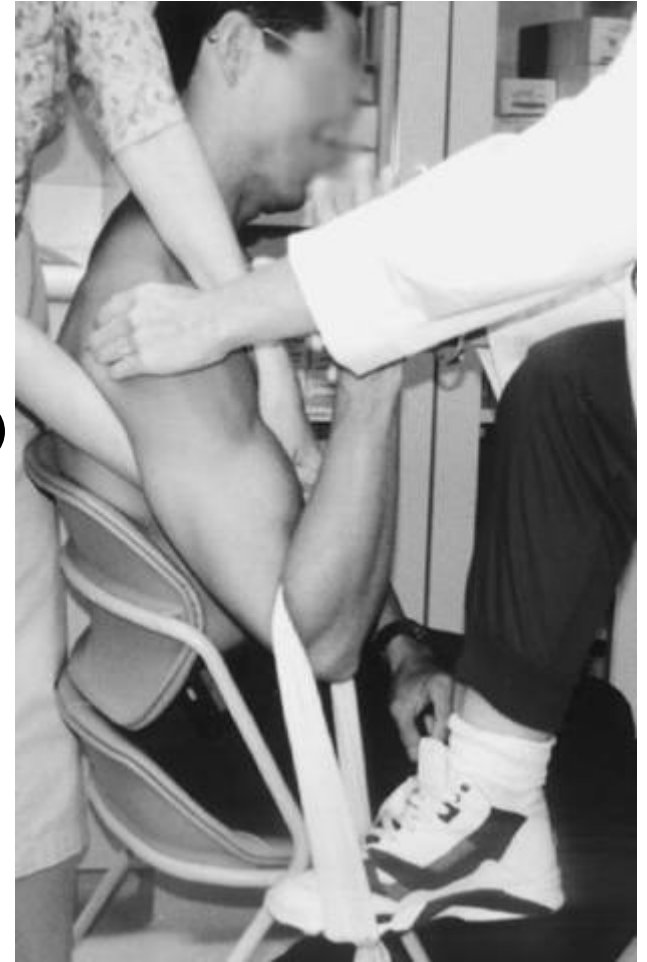

# **Posterior Dislocation**

**Treatment – Surgical**

**Arthroscopic**

**Reverse Bankhart repair**

**Capsular shift**

**Open**

**Reverse Bankhart repair**

**Capsular shift**

**Usually a combination**

# **Inferior & Multidirectional Dislocation**

**Shoulder examination shows  
instability in multiple directions**

**Patients often display  
hyperelasticity (MP joints, elbow,  
shoulder, etc. )**

# Inferior & Multidirectional Dislocation



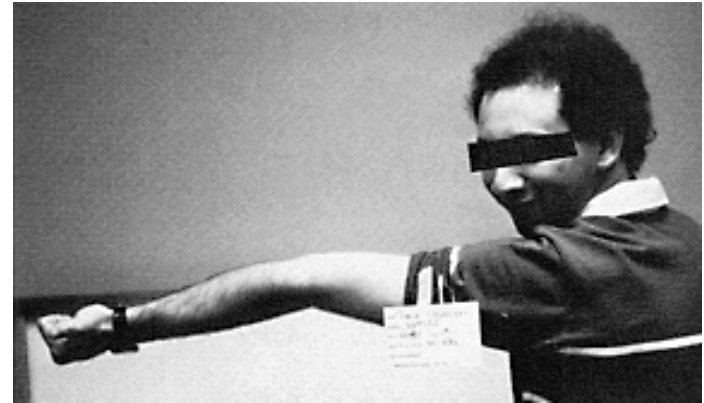

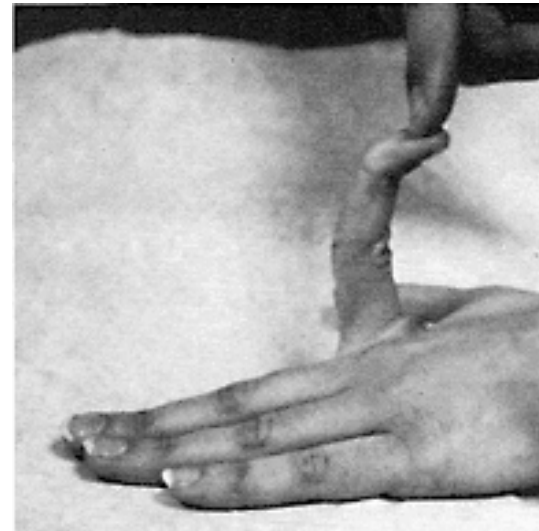

# Inferior & Multidirectional Dislocation



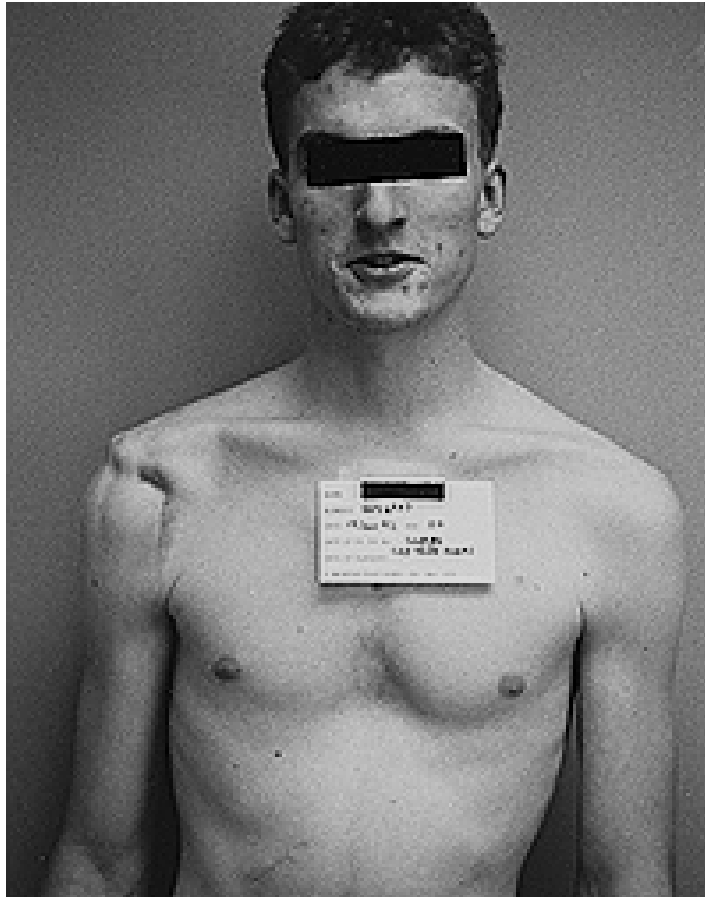

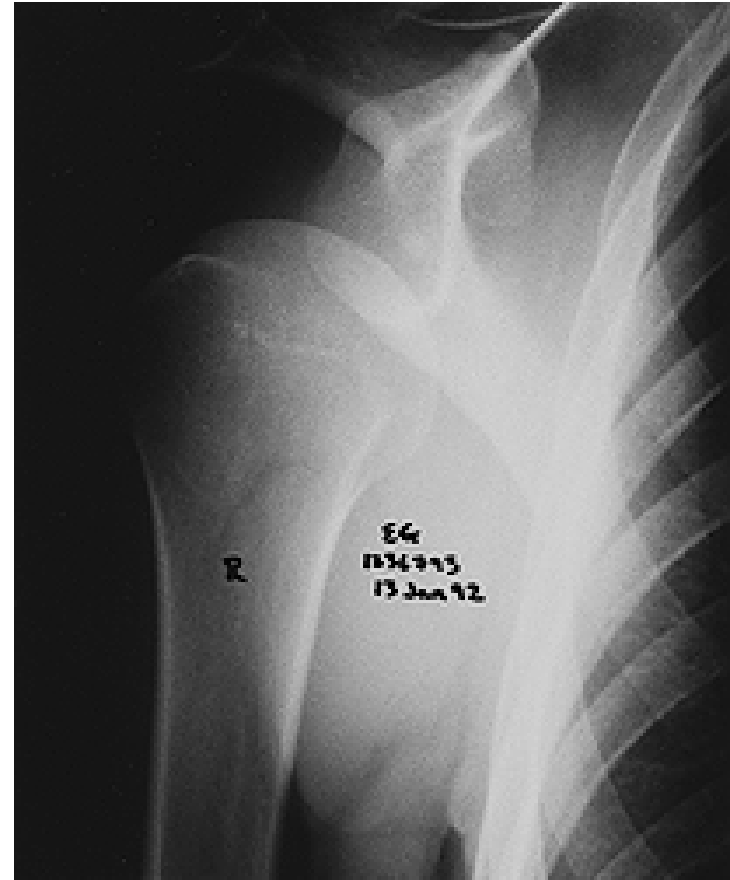

# Inferior & Multidirectional Dislocation





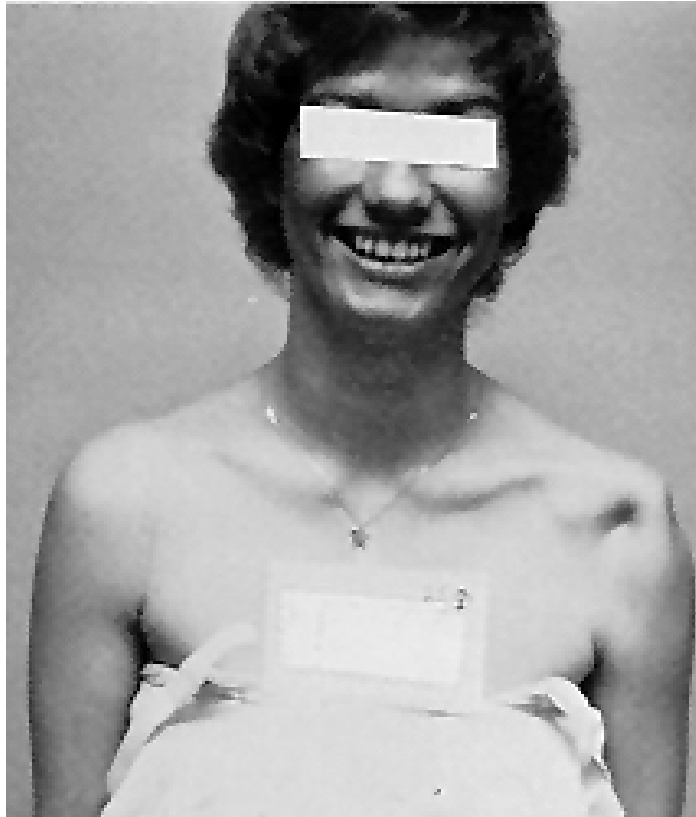

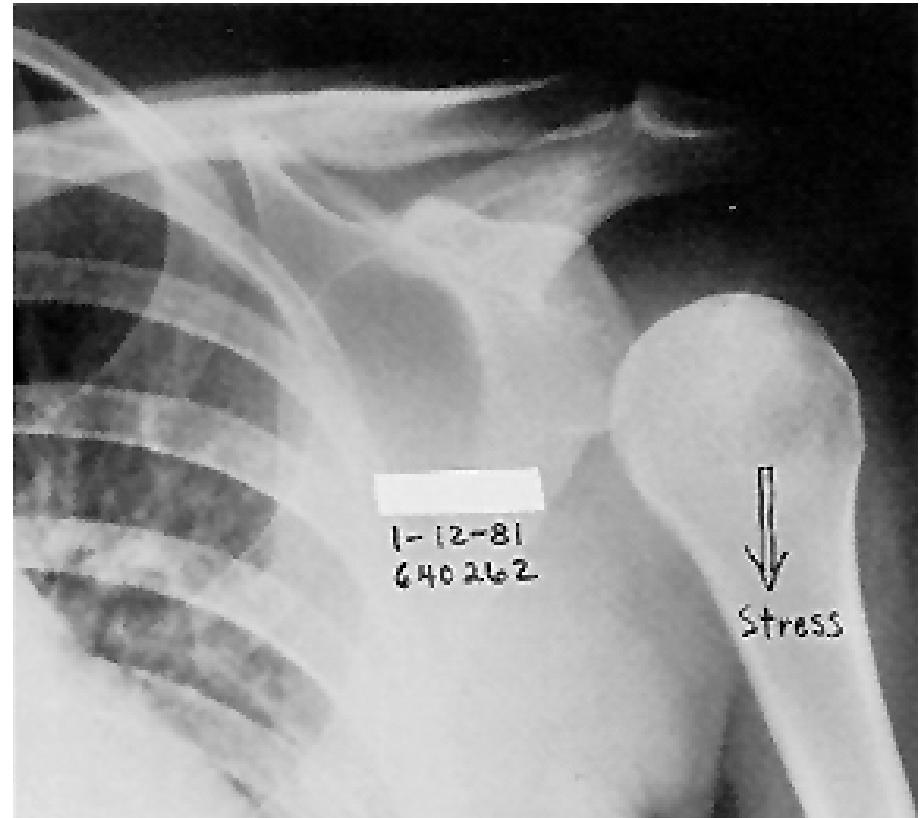

# Inferior & Multidirectional Dislocation

## Treatment

**Nonoperative  
treatment  
favored**

**If Surgery –  
Capsular Shift**

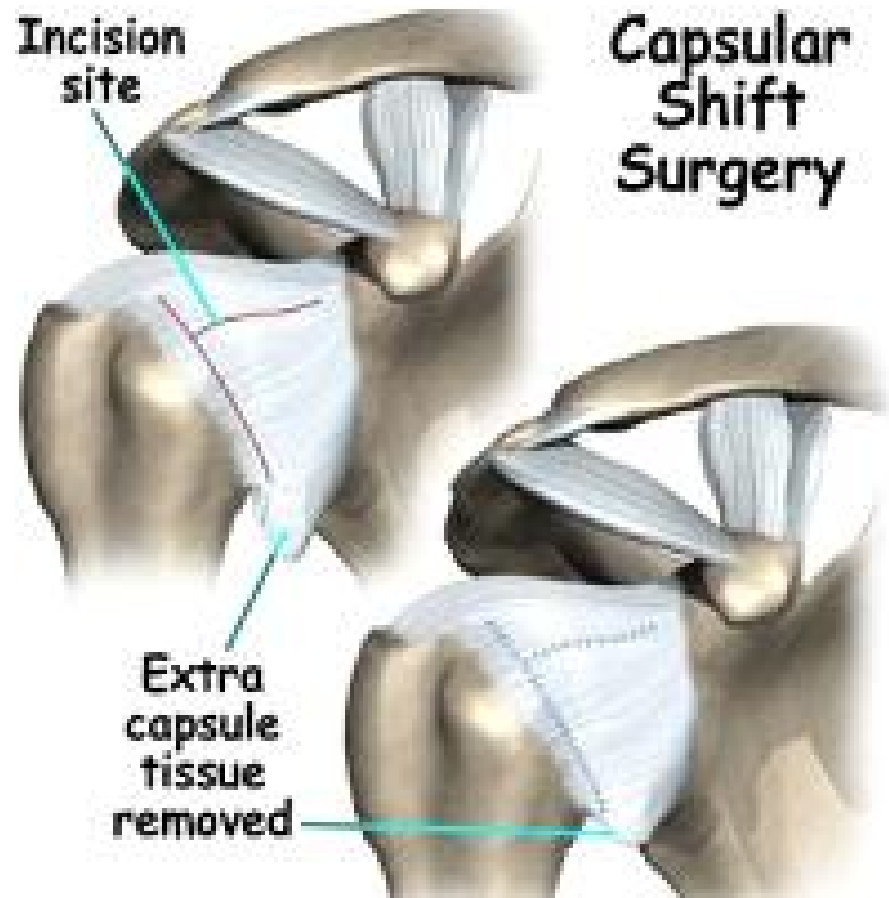

# **Acromioclavicular Separations**

**Acromioclavicular injuries (the so-called separated shoulder) can be classified into six types, and treatment is based on the specific type**

# A-C Separations

**Mechanism of Injury:  
FOOSH or Fall onto  
the tip of the  
shoulder**



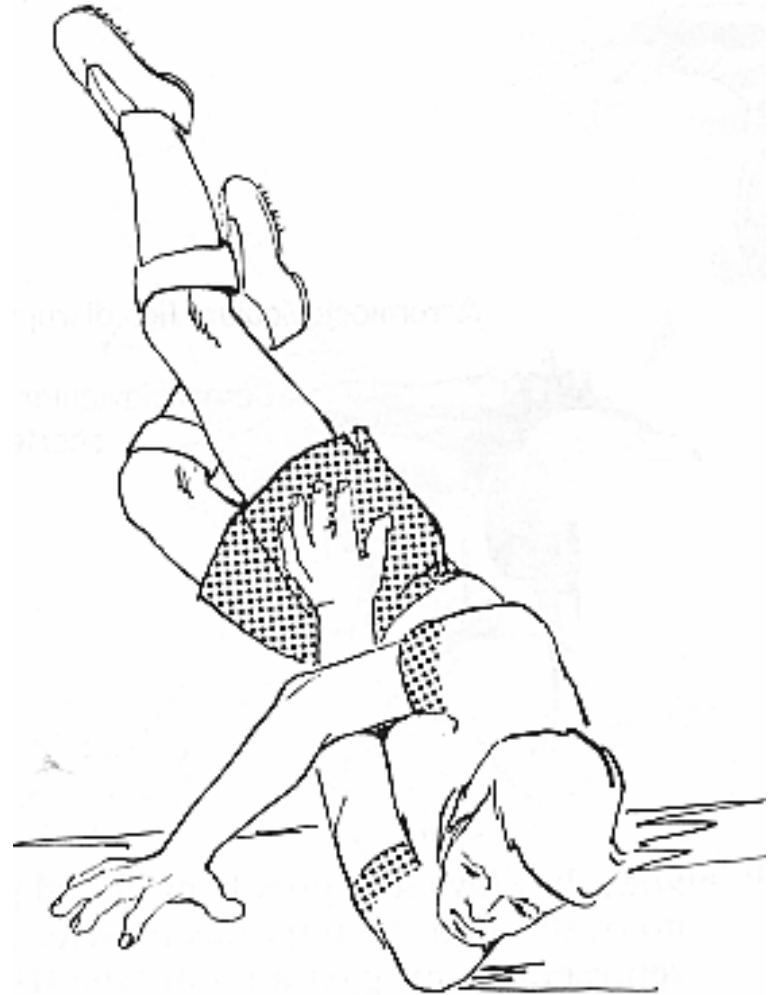

# A-C Separations



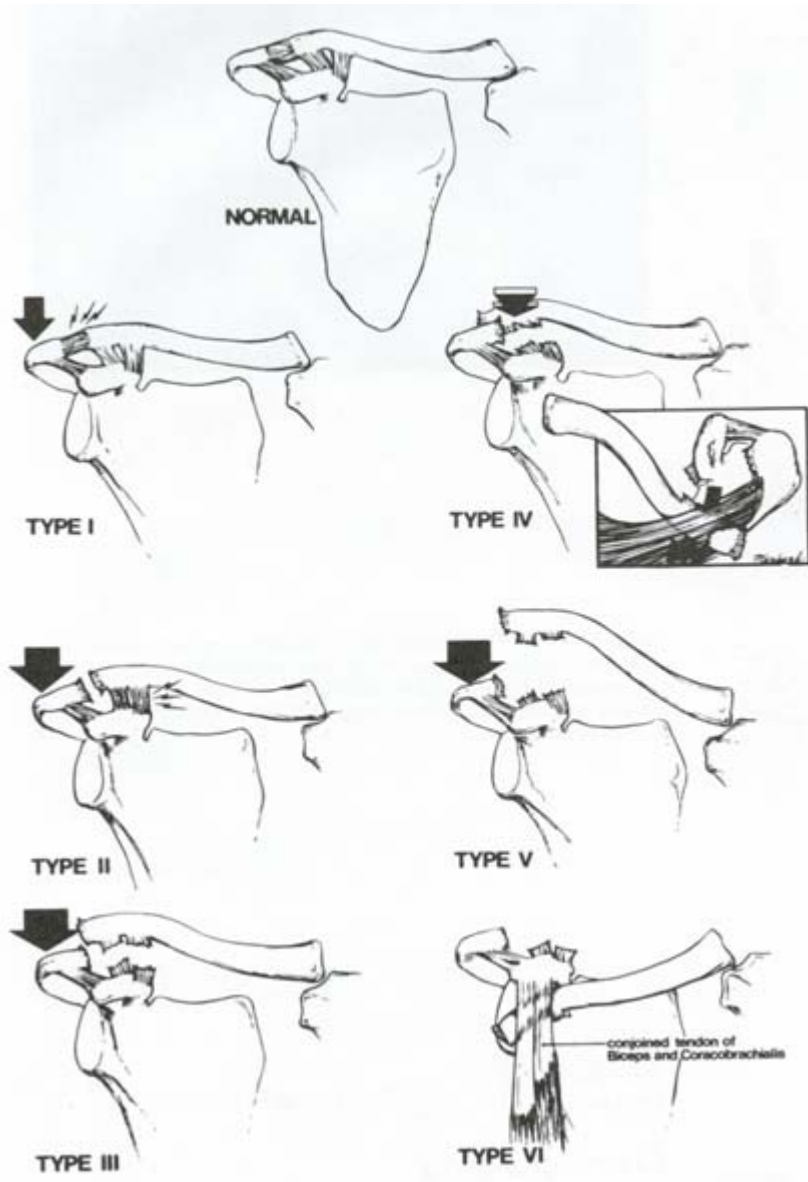

# **A-C Separations**

**Type I – AC ligament is partially disrupted; coracoclavicular (CC) ligament is intact**

**Type II – AC ligament is completely torn CC ligament is partially torn**

**Type III – AC & CC ligaments are completely torn & there is complete separation of clavicle from the acromion.**

**Types IV – VI are uncommon**

# **A-C Separations**

## **Signs and Symptoms**

**Pain over A-C joint & lifting of the arm**

**Swelling**

**With Type III &  
higher...there is  
an obvious and  
cosmetically  
displeasing  
deformity**



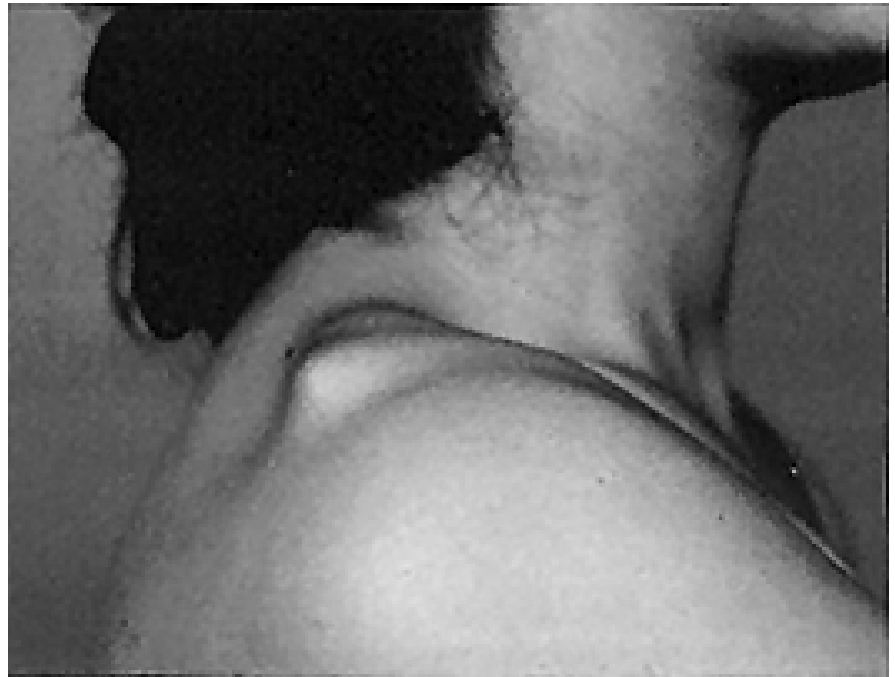

# A-C Separations



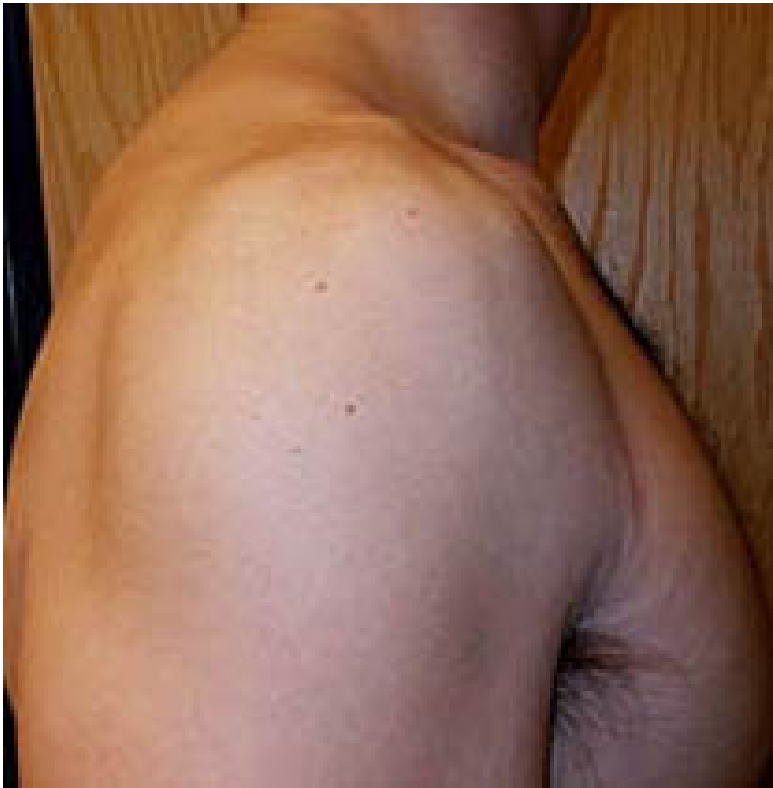

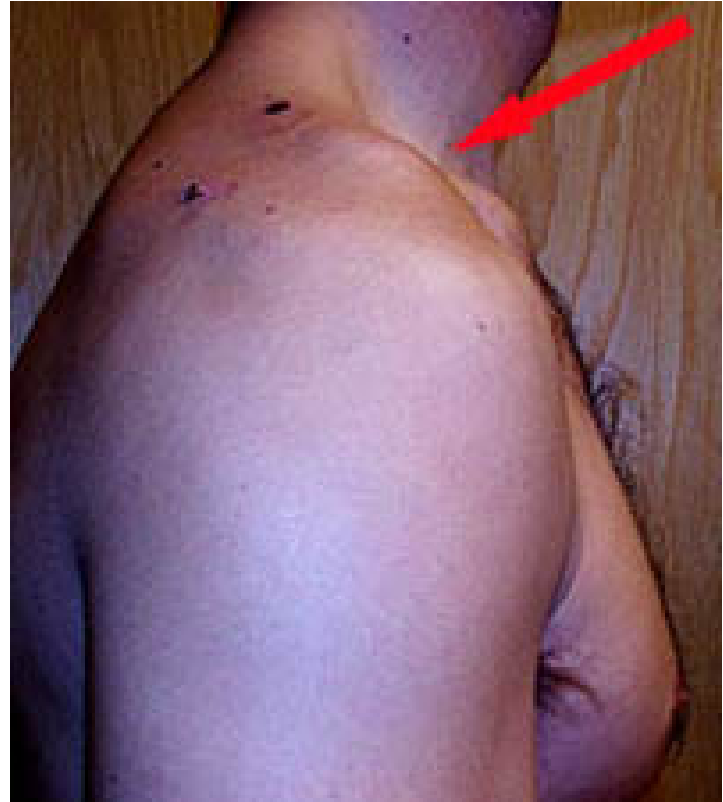

# A-C Separations

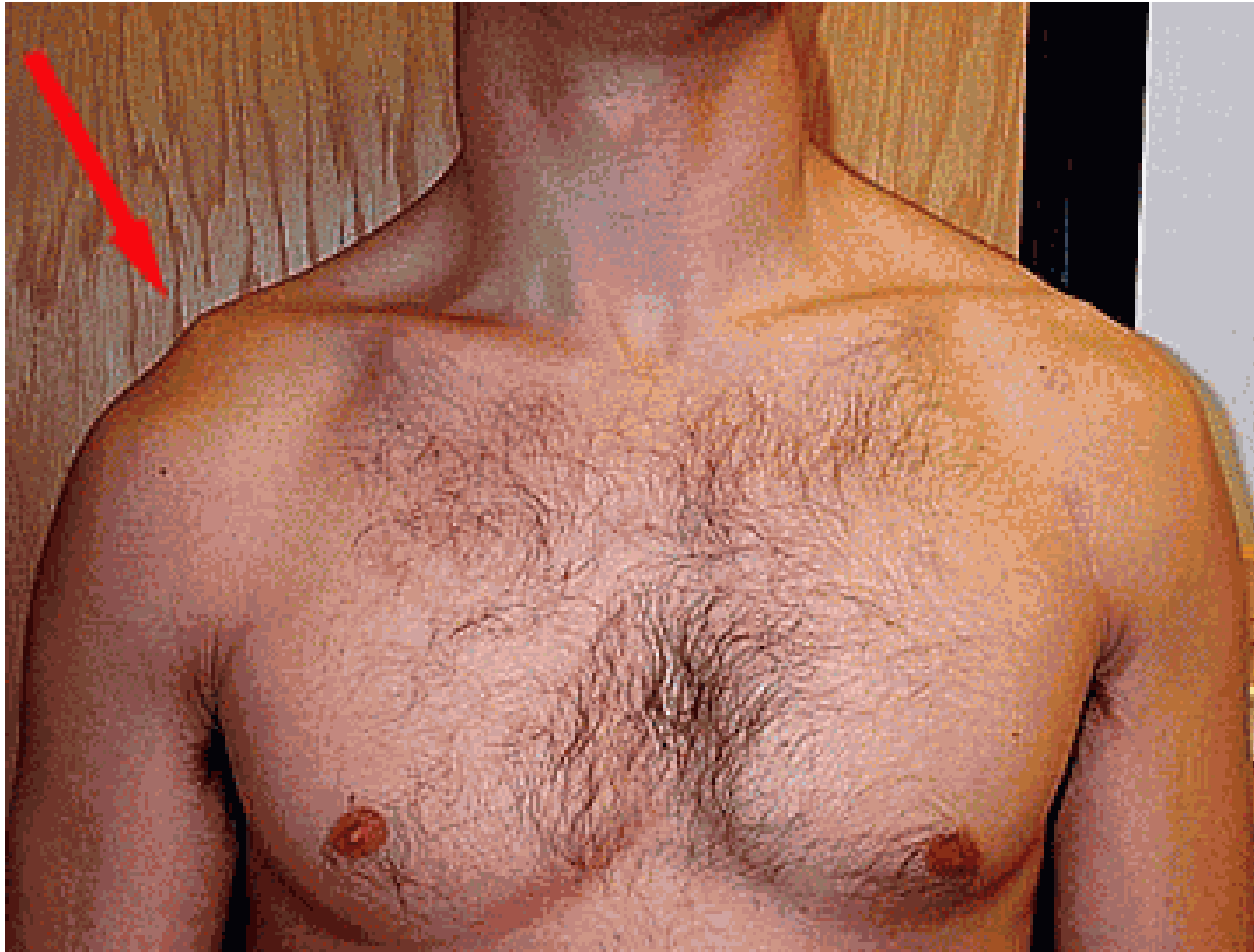

# A-C Separations

## Diagnosis

**AP Xrays of  
both shoulders  
will confirm  
Type II or higher  
A-C separations  
(with & without  
weights)**



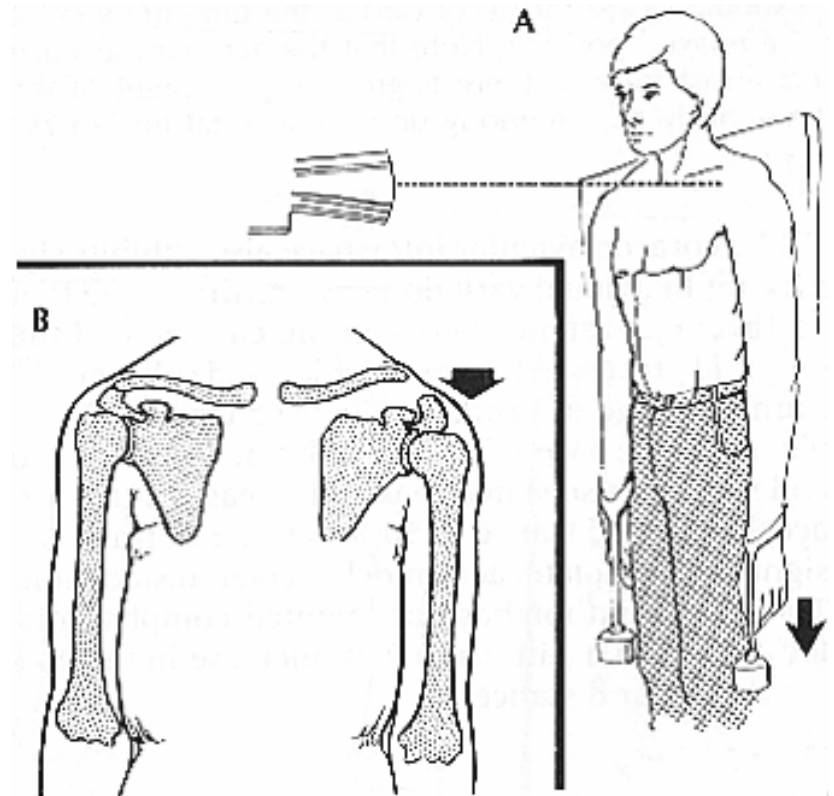

# A-C Separations



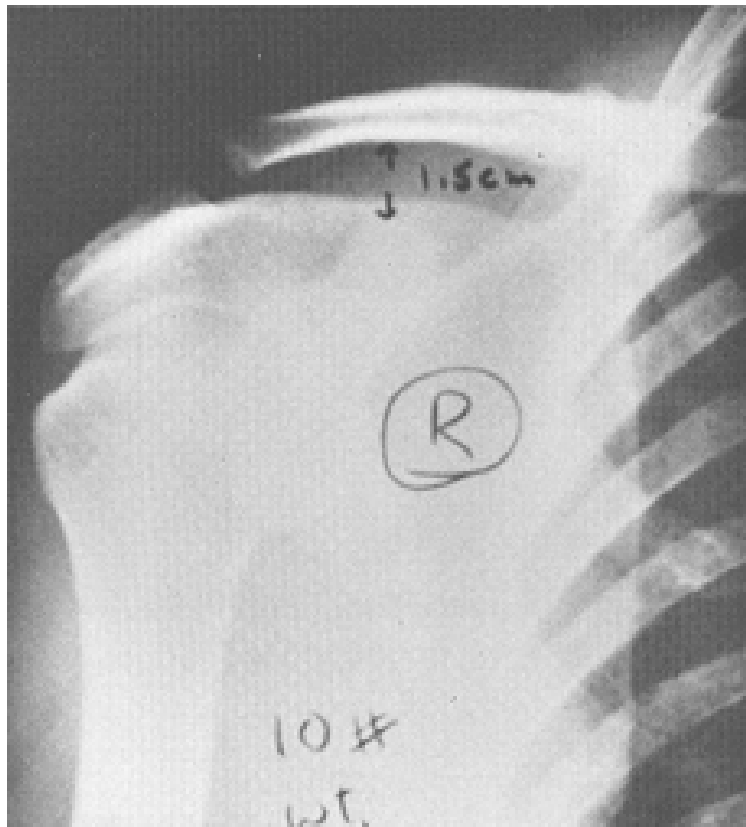

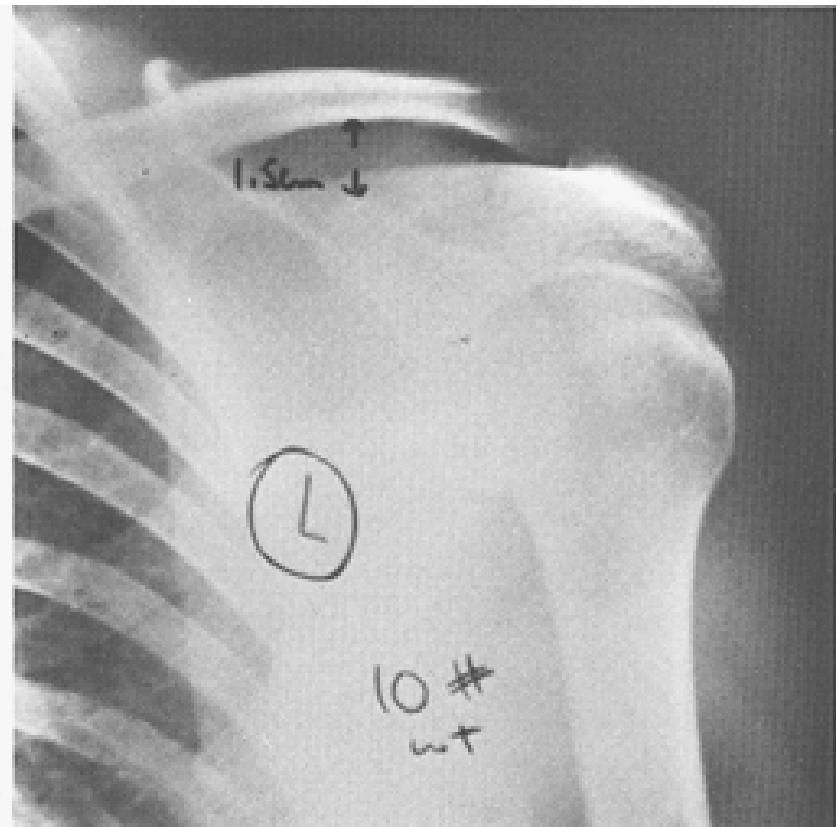

# **A-C Separations**

## **Treatment**

**Type I & II:**

**Rest & Ice**

**Sling, Sling & Swath, Shoulder  
Immobilizer or Figure-of-8-clavicle  
brace X 4-6 Weeks**

**NSAIDs, ASA or Tylenol®**

**Analgesics esp. at night**

# **A-C Separations**

## **Treatment**

**Type III is controversial – Most are treated nonoperatively with good results**

# A-C Separations

## Immobilizing devices



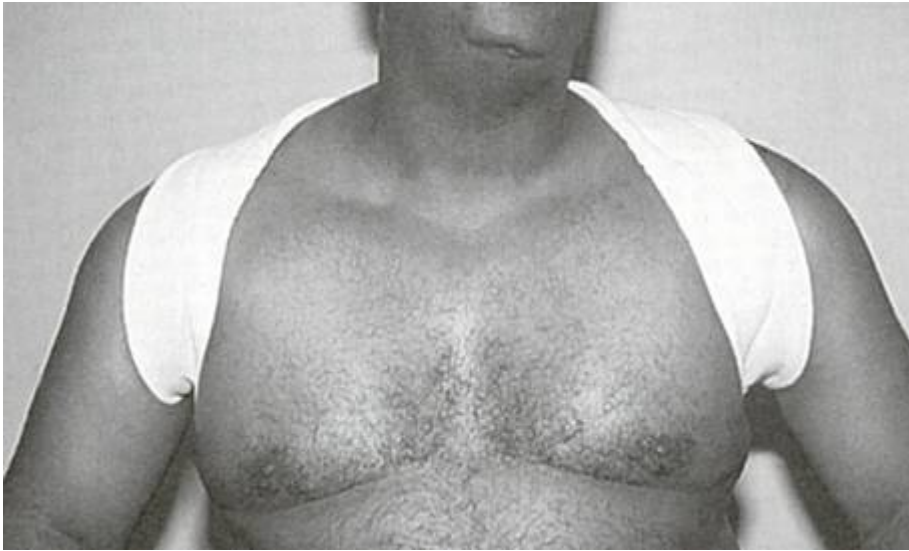

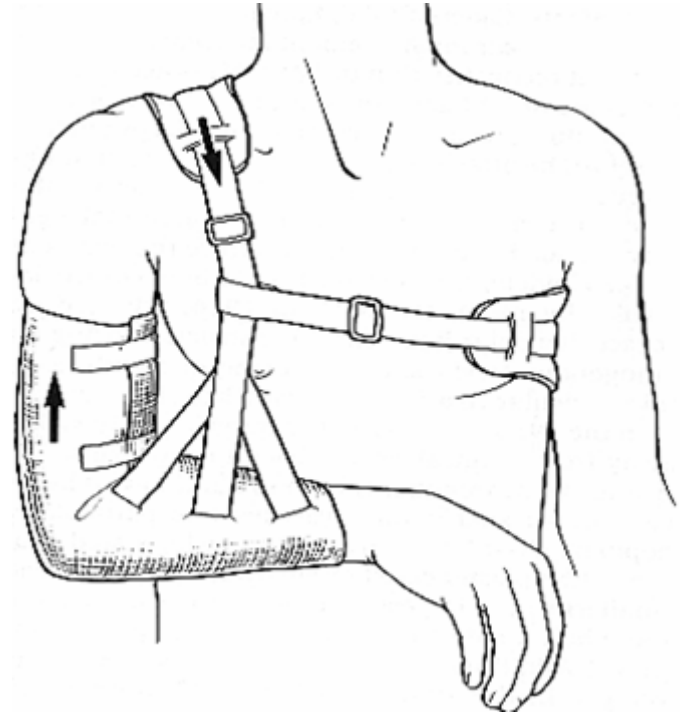

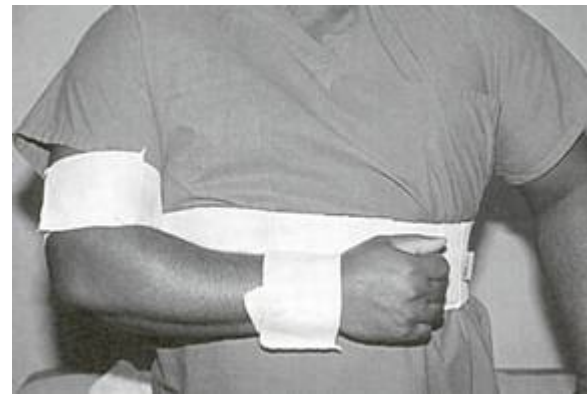

# A-C Separations

## Surgical repairs



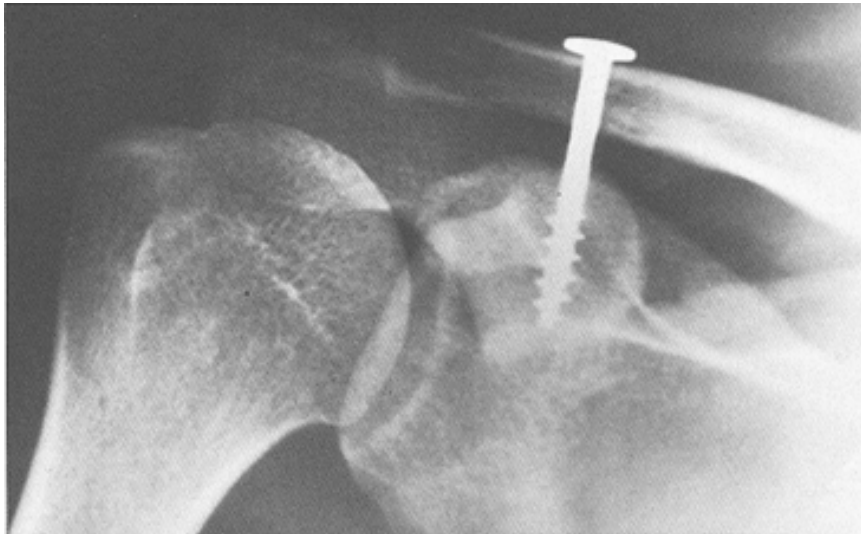

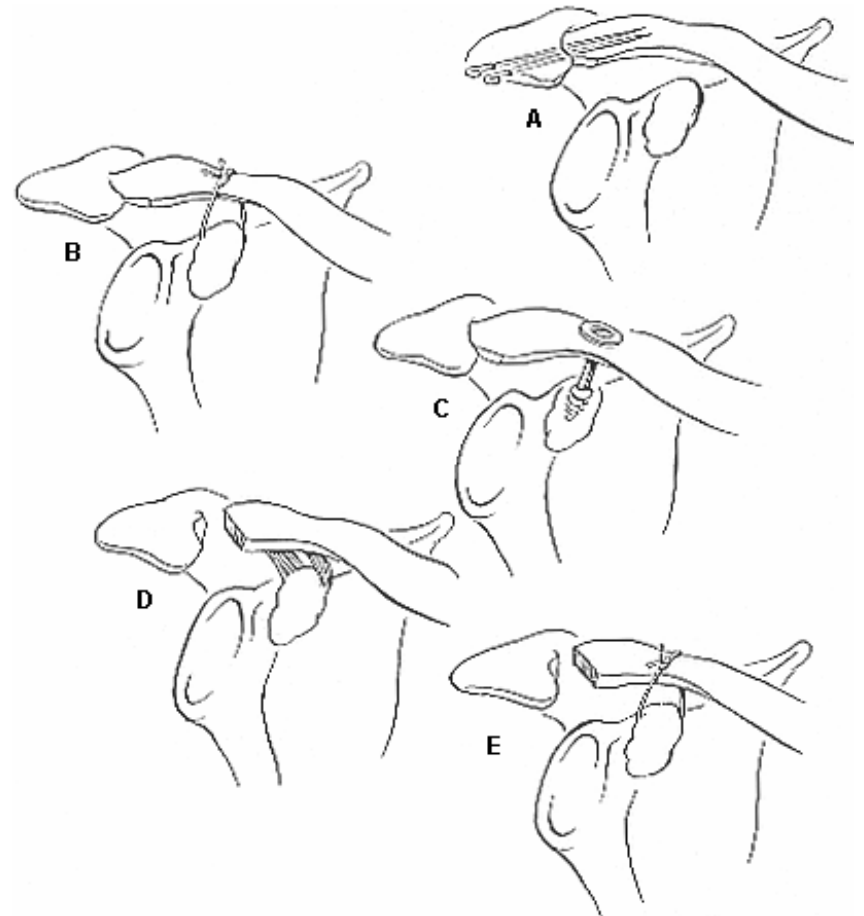

# **Rotator Cuff Syndrome**

**Definition: Rotator cuff syndrome or disease or impingement syndrome is a continuum of pathology starting with inflammatory changes in the sub acromial bursa and rotator cuff tendons, which may continue on to become a rotator cuff tendon rupture or tear.....**

# Rotator Cuff Syndrome

**The rotator cuff is  
composed of four  
muscles: (SITS)**

**Supraspinatus**

**Infraspinatus**

**Teres Minor**

**Subscapularis**





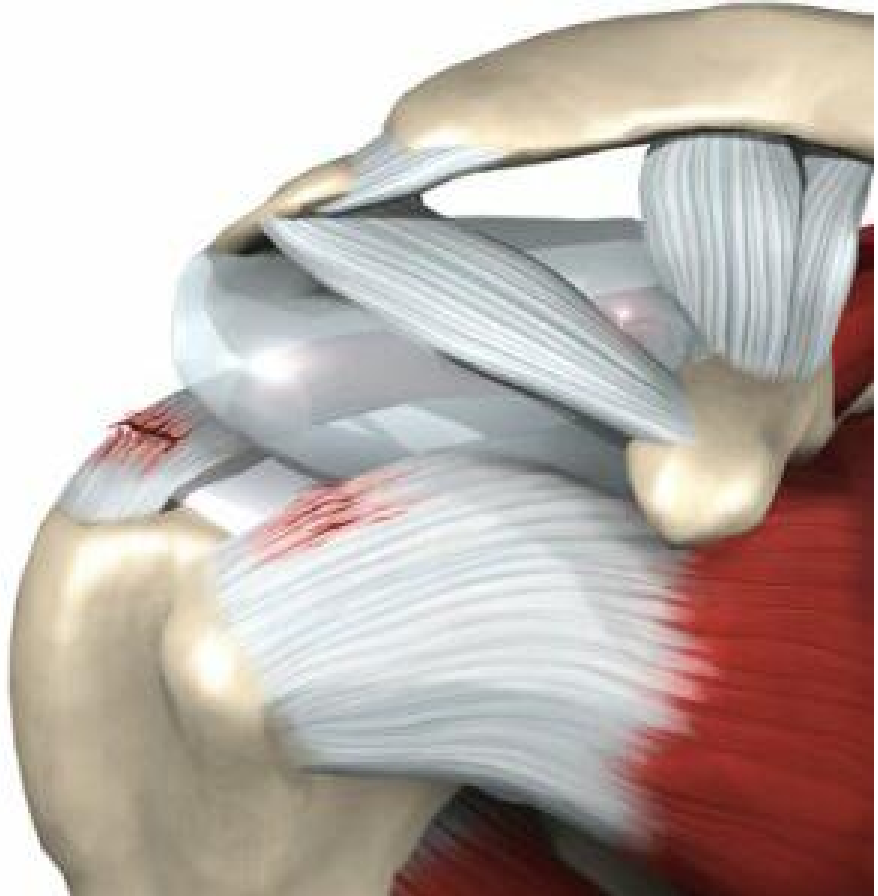

# Rotator Cuff Syndrome

**These muscles form a cover around the head of the humerus whose function is to rotate the arm and stabilize the humeral head against the glenoid**



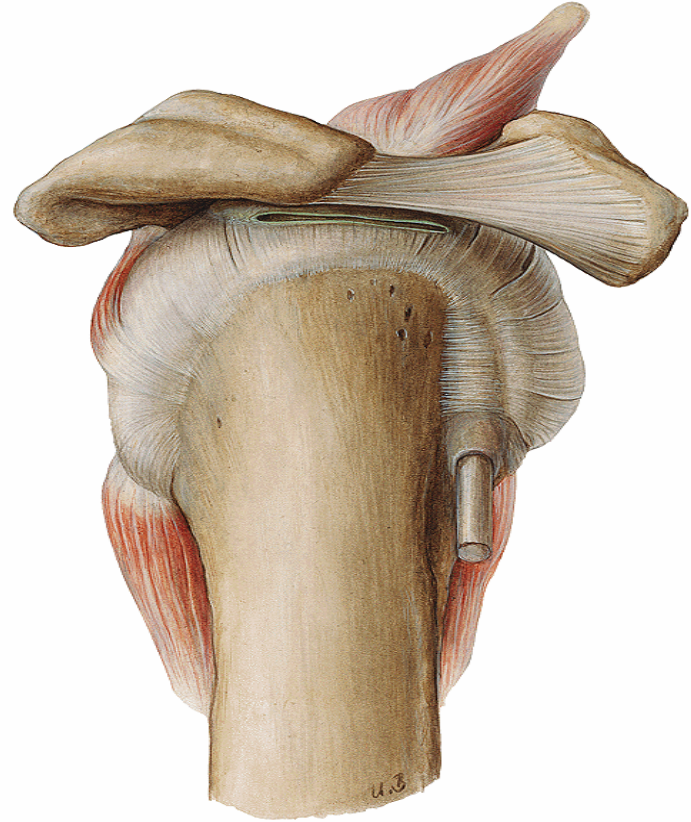

# **Rotator Cuff Syndrome**

**Rotator cuff disease primarily affects the Supraspinatus tendon**

## **Signs and Symptoms**

**Pain, esp. at night**

**Difficulty sleeping on it**

**Weakness**

**Catching**

**Grating esp. with  
lifting the arm overhead**



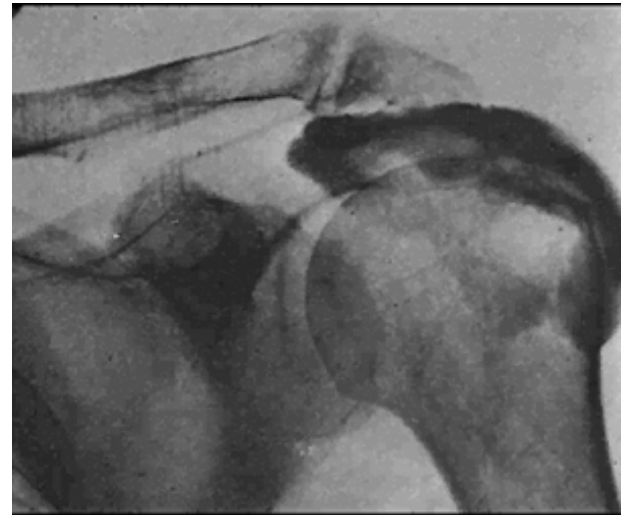

# **Rotator Cuff Syndrome**

## **Physical Exam**

**Tenderness over greater tuberosity  
or A-C joint**

## **Muscle Atrophy**

**AROM is limited (esp. Abduction &  
IR) but PROM is usually normal  
except in patients with a frozen  
shoulder**

# Rotator Cuff Syndrome



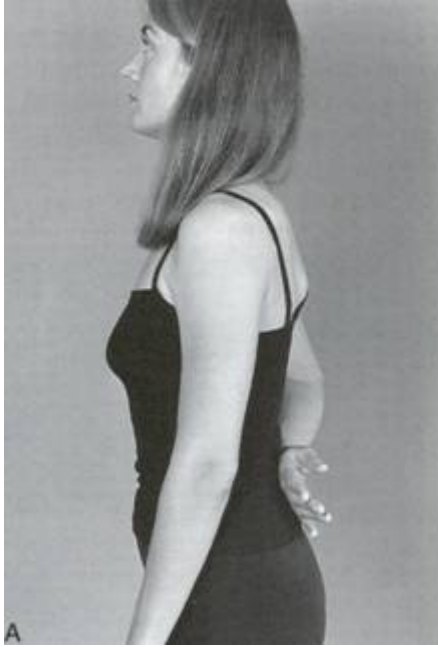

**PE**

**+ Drop-arm test**

**+ Lift-off test**



# Rotator Cuff Syndrome

## Diagnosis

**Xrays are usually normal unless DJD changes are present or in trauma**

**Osteophytes**

**Calcific  
changes  
within the  
tendon**

**A-C joint DJD**



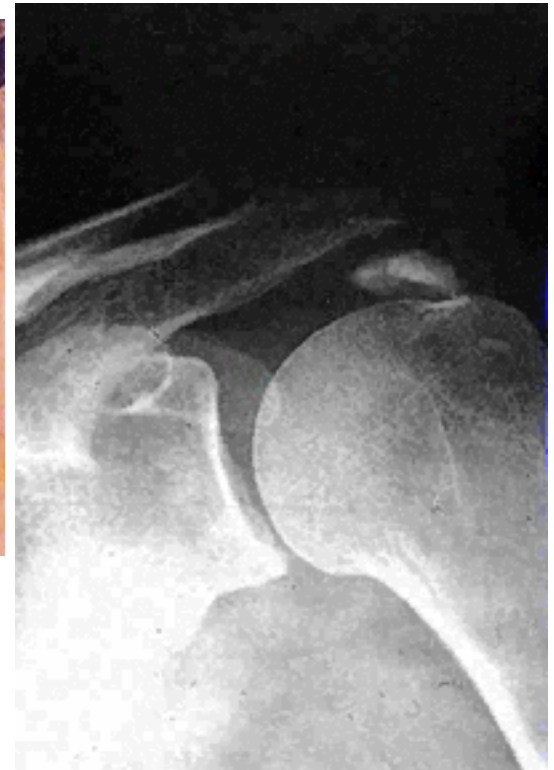

# Rotator Cuff Syndrome



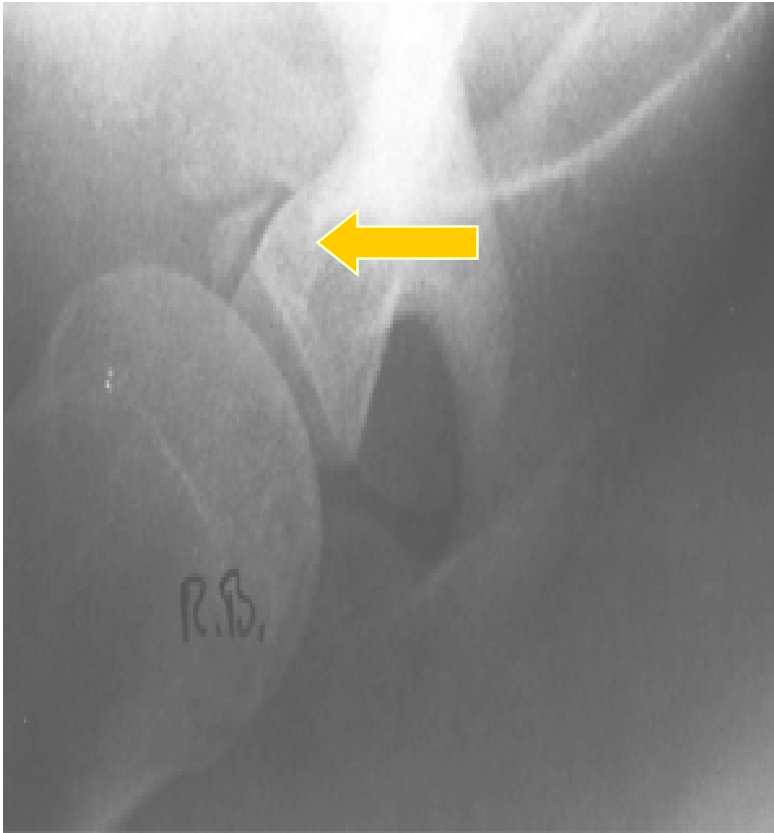

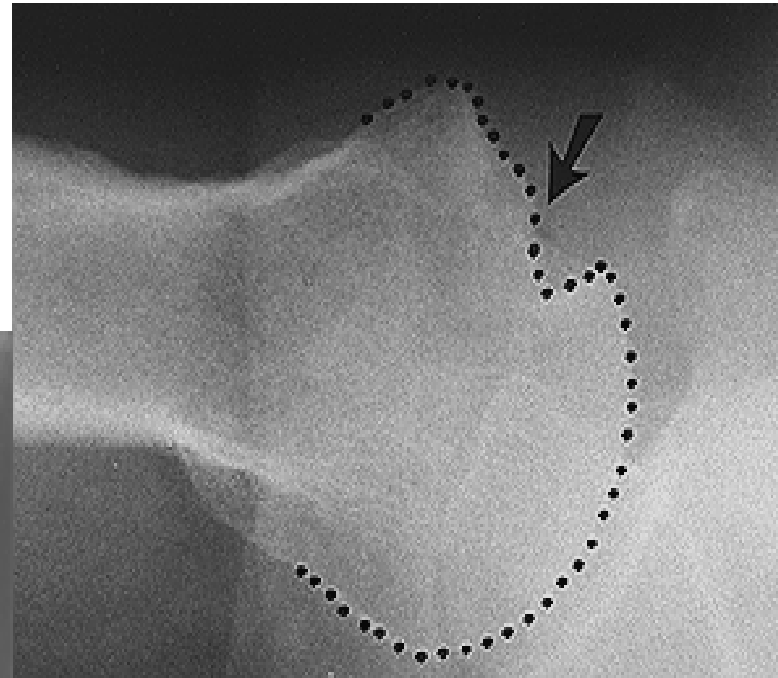

**Hill-Sachs Lesion**

**Bony Bankhart  
Lesion**

# **Rotator Cuff Syndrome**

**Treatment: Conservative**

**Rest, Ice & Passive ROM ex's**

**NSAIDs**

**PT: strengthening esp. rotator  
cuff muscles**

# **Rotator Cuff Syndrome**

## **Treatment: Conservative**

**Avoid overhead and painful activities**

**Steroid injection should be used with caution (may decrease inflammation, provide pain relief, but steroid injections weakens tendon)**



# Rotator Cuff Syndrome

**Treatment: Surgical**  
**Arthroscopic**  
**Open**



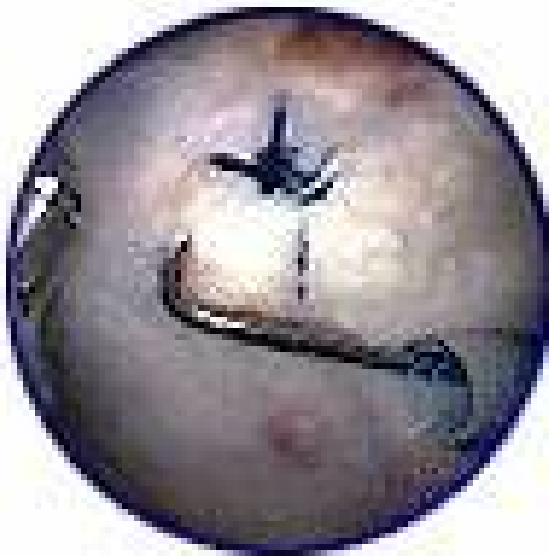

Rotator Cuff  
Post-Surgery



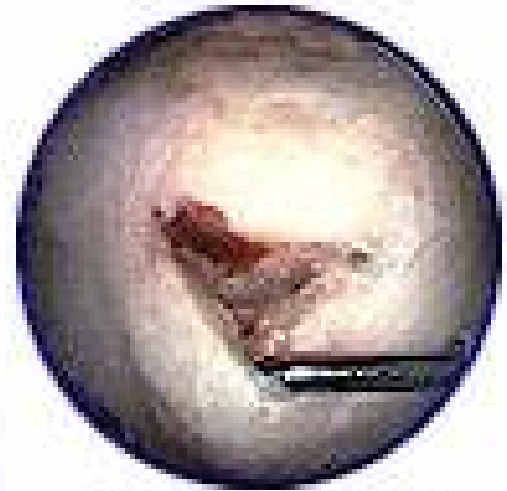

Rotator Cuff  
Pre-Surgery

# **Impingement Syndrome**

**Impingement between the rotator cuff tendons and subacromial bursa between the humeral head, greater tuberosity and the acromion occurs when the arm is elevated. This causes inflammation and edema and therefore increased impingement, in a self-perpetuating cycle.....**

# **Impingement Syndrome Classification**

**Stage I: Pt's < 25 with reversible  
edema & hemorrhage**

**Stage II: Pt's 25 – 40 with fibrosis,  
tendonitis & recurring pain  
with activity**

**Stage III: Pt's > 45 with bone spurs  
or osteophytes & rotator  
cuff tendon rupture**

# **Impingement Syndrome**

## **Differential Diagnosis**

**Subacromial Bursitis**

**Supraspinatus Tendonitis**

**A-C Arthritis**

**Bicipital Tendonitis**

**Calcific Tendonitis**

**Adhesive Capsulitis**

**Thoracic Outlet Syndrome**

# **Subacromial Bursitis**

## **Signs and Symptoms**

**Inability to use the arm in the overhead position (Flexed & Internally rotated or Abduction) due to pain, stiffness, weakness & catching**

**Pain with sleeping on the affected side**

**Pain in the acromial area**

# **Subacromial Bursitis**

## **Physical Exam**

- + Neer Impingement Sign**
- + Hawkins Impingement Sign**
- + Impingement Sign**

## **Differential Diagnosis**

**Impingement Test**

# Subacromial Bursitis

## + Neer Impingement Sign



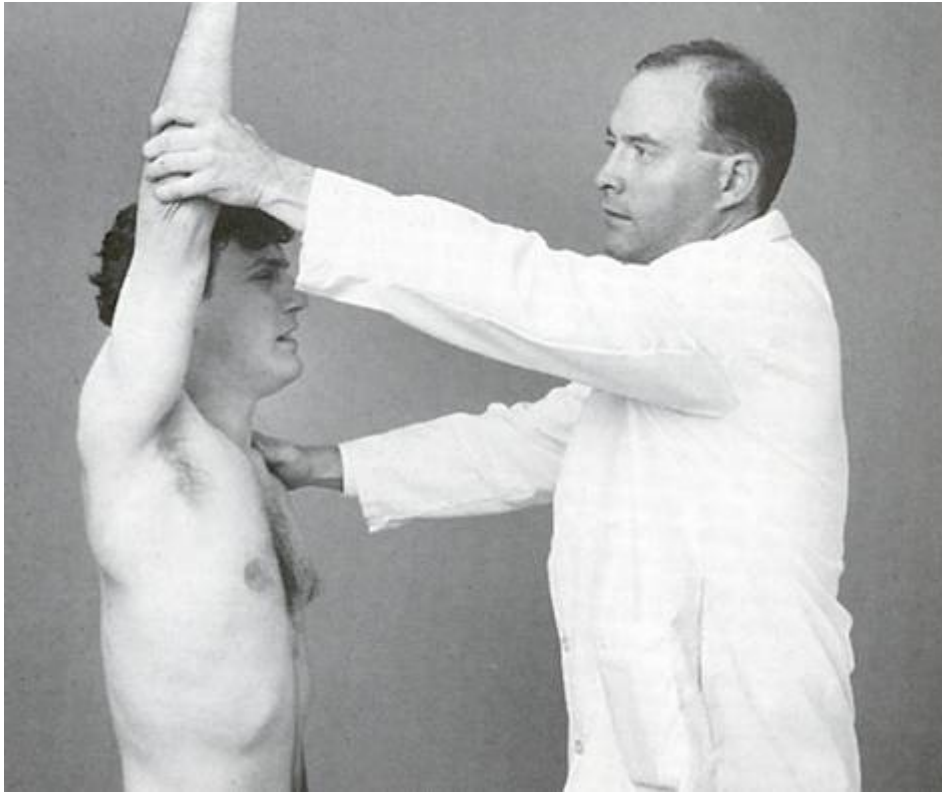

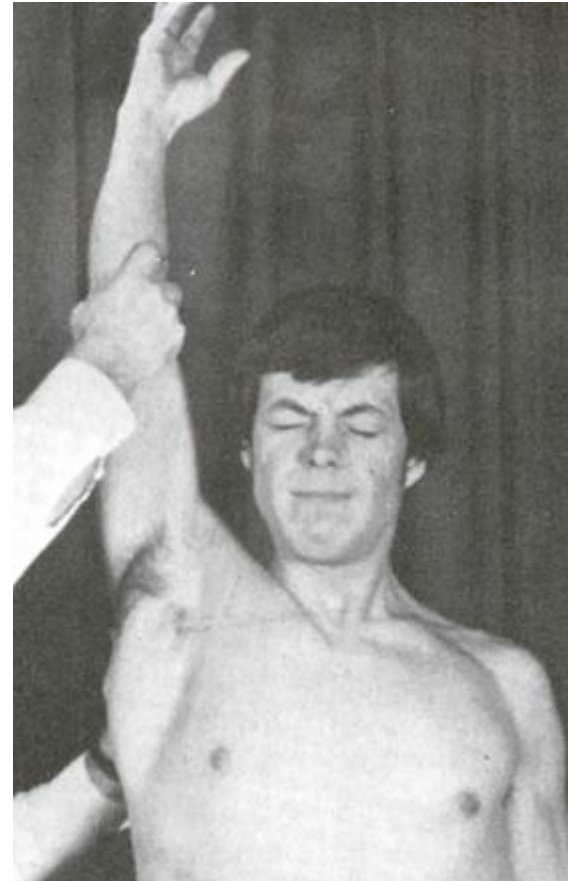

# **Subacromial Bursitis**

## **+ Modified Neer Impingement Sign**





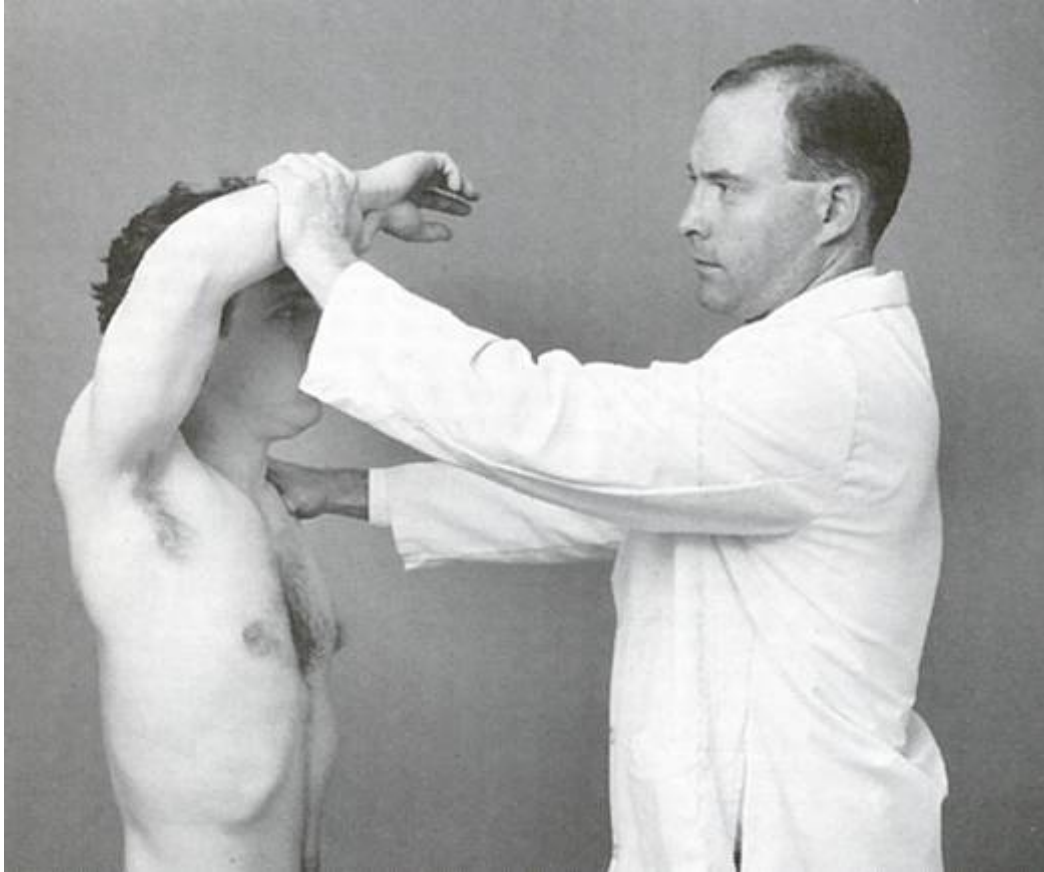

# **Subacromial Bursitis**

## **+ Hawkins Impingement Sign**



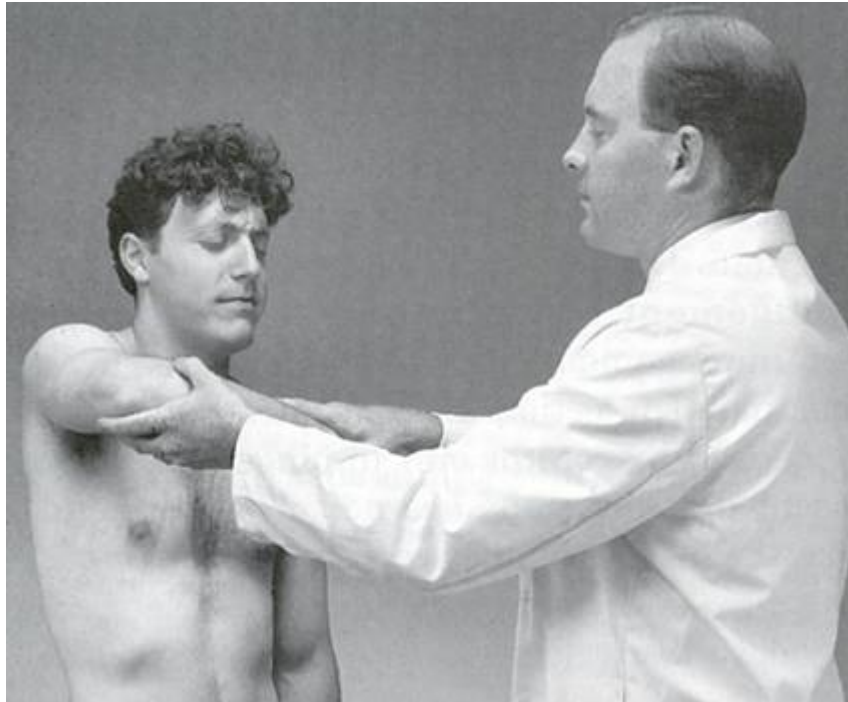

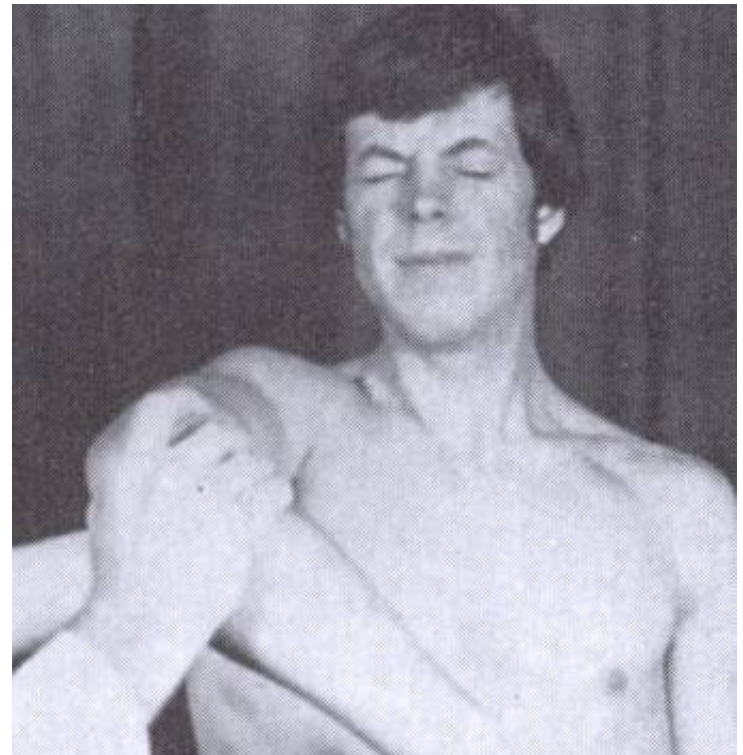

# Subacromial Bursitis



**Impingement Test –  
instill 10cc 1% plain  
local anesthetic into  
the subacromial  
space followed by  
impingement testing**

# **Subacromial Bursitis**

**Complete pain relief supports a diagnosis of impingement syndrome**

**To demonstrate supraspinatus weakness compare using the supraspinatus test – If initially patient was weak but strong post injection then inflammation & fibrosis is consistent vs rotator cuff tear**

# **Subacromial Bursitis**

**TX: Conservative**

**Rest & Ice**

**Avoidance of overhead activities**

**PT (ROM ex's & Rotator cuff  
strengthening ex's)**

**Ultrasound/Phonophoresis/  
Iontophoresis**

**NSAIDs, ASA or Tylenol®**

**Corticosteroid injections**

# **Subacromial Bursitis**

**Treatment: Surgical**

**Bursectomy**

**Acromioplasty (Decompression)**

**Arthroscopically or Open**

# **Supraspinatus Tendonitis**

**Signs and symptoms are identical to subacromial bursitis except the inflammation is within the tendon vs bursa**

**+ Supraspinatus test but no weakness**

# Supraspinatus Test



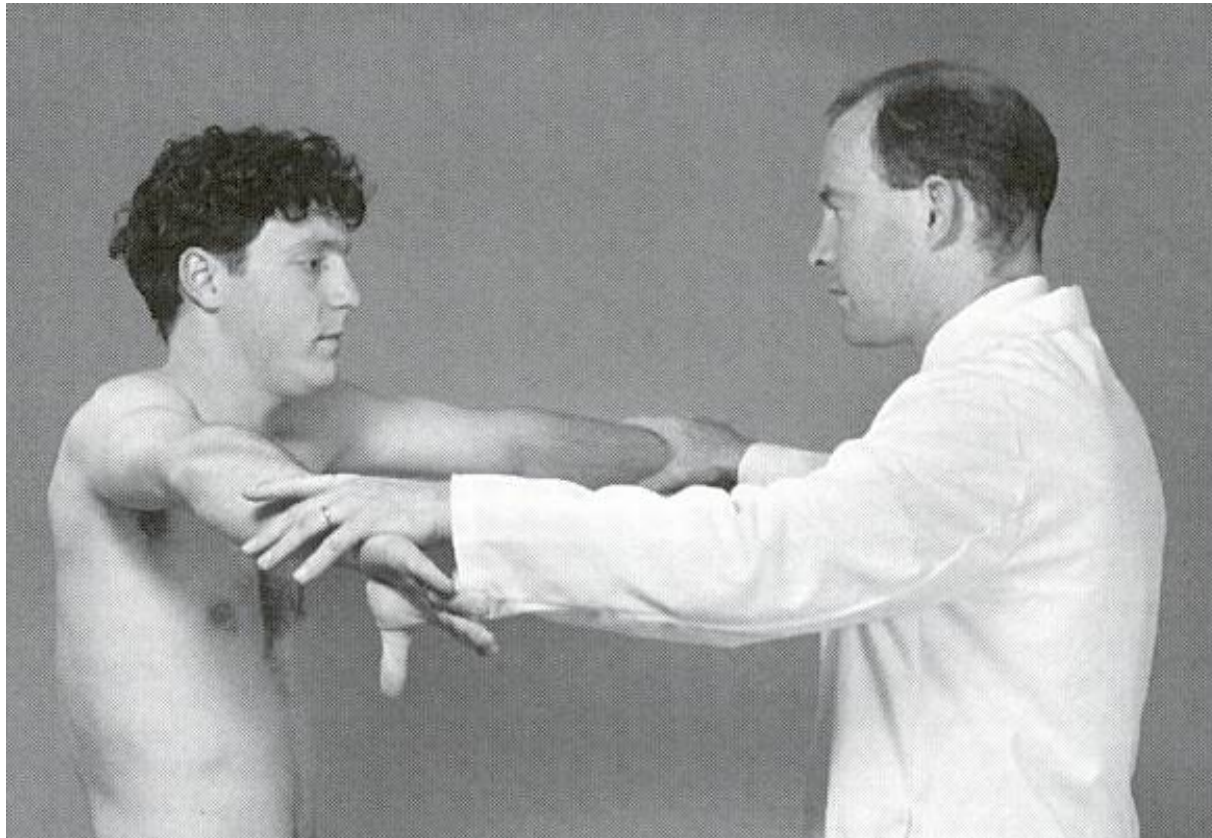

# **Supraspinatus Tendonitis**

## **Treatment: Conservative**

**Rest & Ice**

**Avoidance of overhead activities**

**PT (ROM ex's & Rotator cuff strengthening ex's)**

**Ultrasound (Phonophoresis or Iontophoresis)**

**NSAIDs, ASA or Tylenol®**

**Corticosteroid injections**



# **Supraspinatus Tendonitis**

**Treatment: Surgical**

**Arthroscopic (Debridement & Acromioplasty)**

**Open (Acromioplasty, Debridement & RC repair)**

# **Acromioclavicular (A-C) Arthritis/Arthropathy**

## **Signs and Symptoms**

**A-C joint tenderness**

**DJD change on Xrays**

## **Physical Exam**

**+ Cross-body Adduction**

## **Diagnosis**

**Lidocaine injection into the A-C Joint**

# Acromioclavicular (A-c) Arthritis/Arthropathy

**+ Cross-  
Body  
Adduction  
Test**



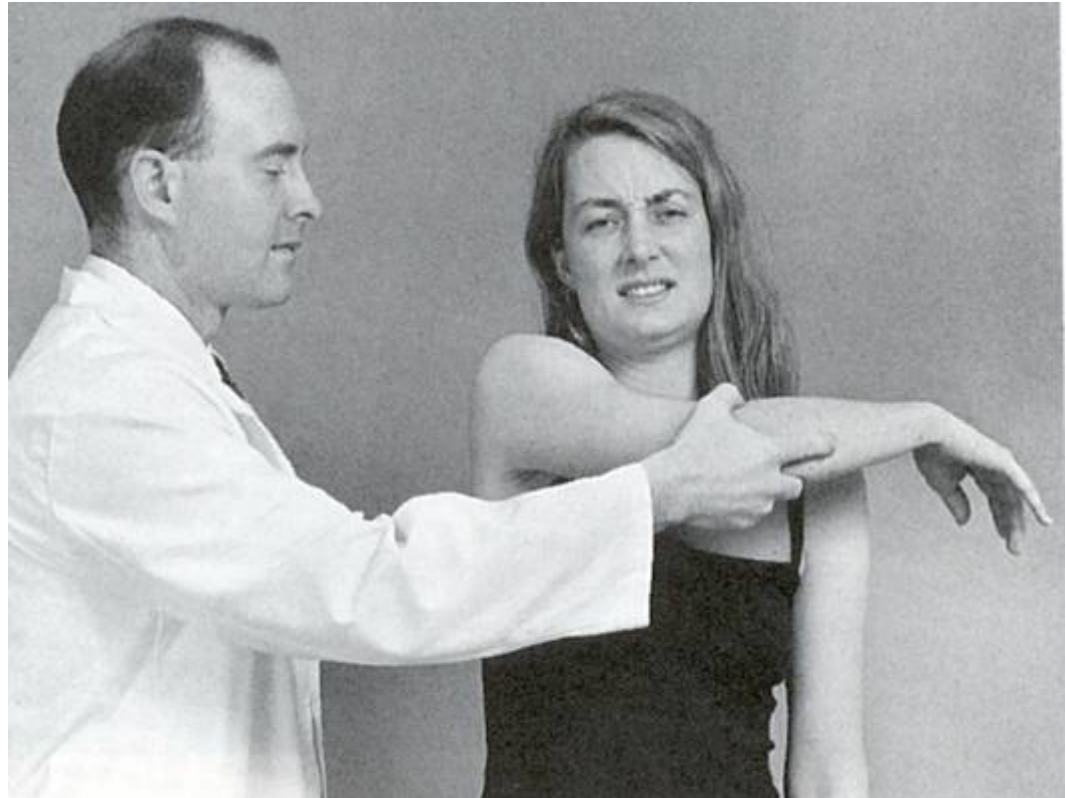

# **Acromioclavicular (A-C) Arthritis/Arthropathy**

**Xrays: DJD  
changes &  
possible  
osteolysis or  
bone cysts**

**Diagnosis:  
Lidocaine  
injection into the  
A-C Joint**



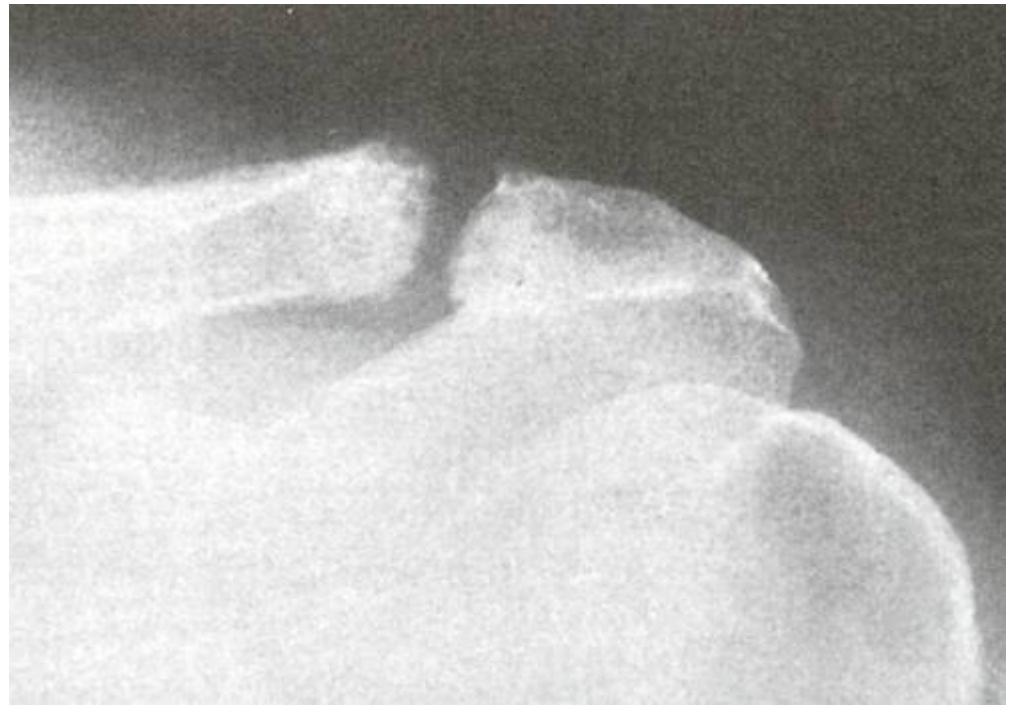

# **Acromioclavicular (A-C) Arthritis/Arthropathy**

**Treatment: Conservative**

**Rest & Ice**

**Avoidance of overhead activities**

**PT (ROM ex's & Rotator cuff  
strengthening ex's)**

**Ultrasound (Phonophoresis or  
Iontophoresis)**

**NSAIDs, ASA or Tylenol®**

**Corticosteroid injections**

# **Acromioclavicular (A-C) Arthritis/Arthropathy**

**Treatment: Surgical**

**Open (Acromioplasty & distal  
clavicle resection using Mumford  
procedure)**

# **Bicipital Tendonitis**

## **Signs and Symptoms**

**Pain to palpation over bicipital groove or tendon**

## **Physical Exam**

**+Speed's Test**

**+Yergason's Test**

# Bicipital Tendonitis

+ Speed's Test





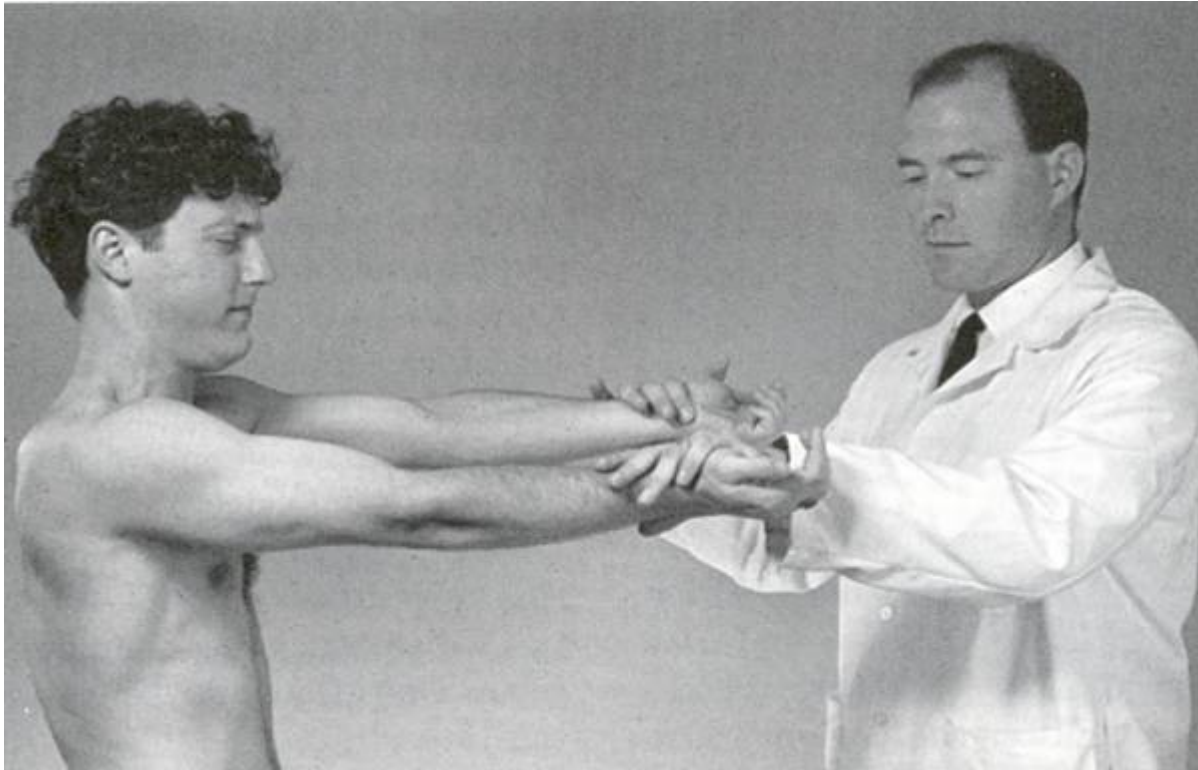

# Bicipital Tendonitis

## + Yergason's Test



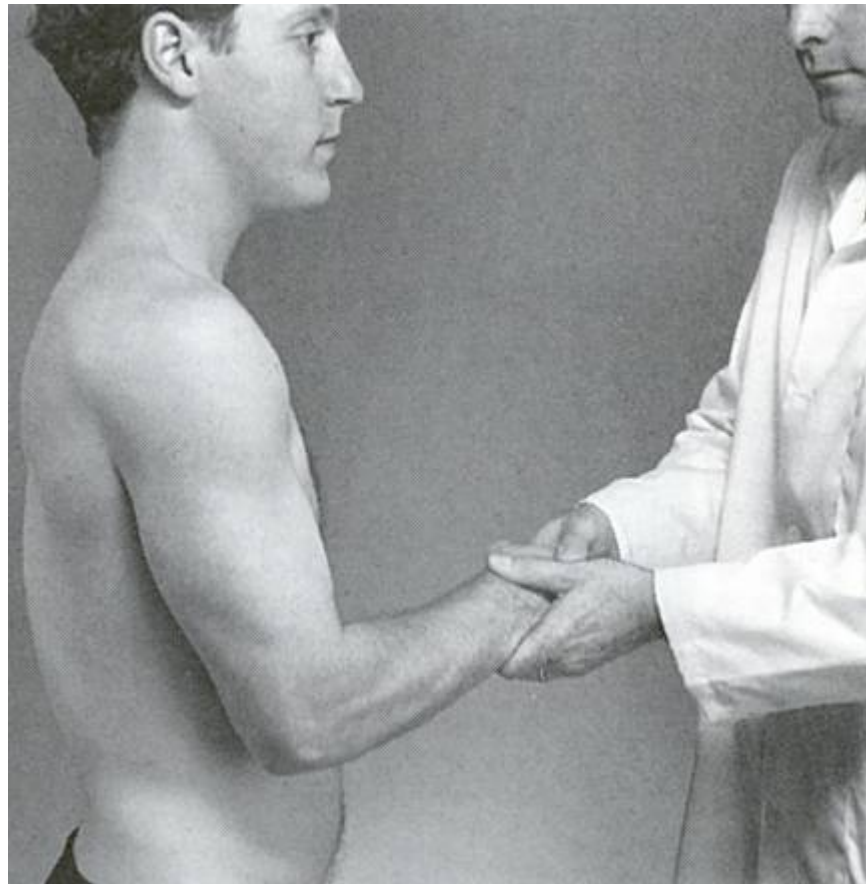

# **Bicipital Tendonitis**

## **Treatment: Conservative**

**Rest & Ice**

**Avoidance of overhead activities**

**PT (ROM ex's & Rotator cuff  
strengthening ex's)**

**Ultrasound (Phonophoresis or  
Iontophoresis)**

**NSAIDs, ASA or Tylenol®**

**Corticosteroid injections (BEWARE!)**

# **Bicipital Tendonitis**

**Treatment: Surgical**  
**Arthroscopic**  
**Open**

# **Calcific Tendonitis**

## **Signs and Symptoms**

**Localized tenderness**

**Associated with impingement  
from increased size of the tendon**

# Calcific Tendonitis

**Diagnosis**  
**Xrays**



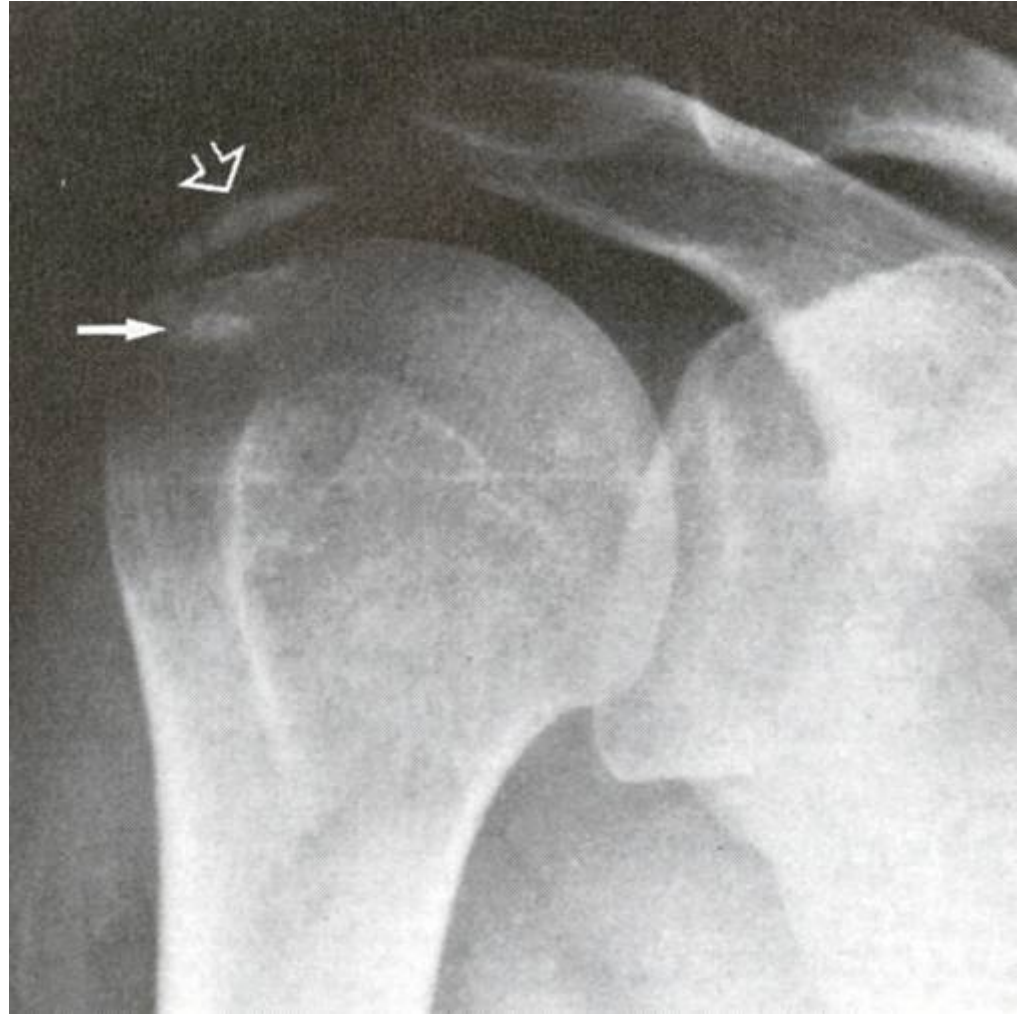

# **Calcific Tendonitis**

## **Treatment: Nonoperative**

**Physical therapy**

**Needling calcification with local  
anesthetic**

**Radiotherapy**

## **Treatment: Operative**

**Surgical excision**

# **Adhesive Capsulitis**

**“Frozen Shoulder”**

**Idiopathic loss of both active and passive motion**

**Most commonly affects patients between 40 & 60**

**Most common risk factor is DM Type I**

# **Adhesive Capsulitis**

**Patients typically have 2 phases**

**“freezing” phase with pain & progressive loss of motion**

**“thawing” phase of decreasing discomfort associated with a slow but steady improvement in range-of-motion**



# **Adhesive Capsulitis**

**Physical Exam -- reveals significant reduction in both active & passive range-of-motion, at least 50%, when compared with the opposite normal shoulder**

**Motion is painful, especially at the extremes**

**Pain & tenderness are common at the deltoid insertion**

# **Adhesive Capsulitis**

## **Treatment**

**NSAIDs**

**Non-narcotic analgesics**

**Moist Heat**

**Stretching program 3-4 x daily**

**? Consider a corticosteroid  
injection**

# Thoracic Outlet Syndrome

**Thoracic outlet syndrome - compression of a portion of the brachial plexus, most commonly the lower portion [C8, T1], and the axillary artery**



# Thoracic Outlet Syndrome

## Etiology

**Compression by the scalene muscles/first rib on the lateral cord of the brachial plexus and the subclavian artery**



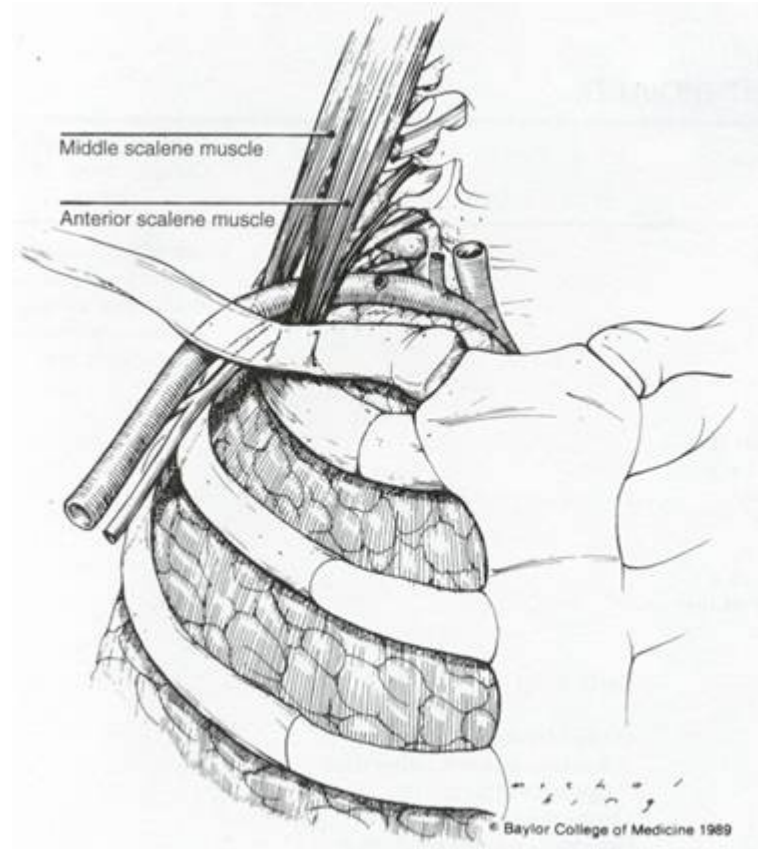

# **Thoracic Outlet Syndrome**

## **Signs/Symptoms**

**Related to overuse- paresthesias to hand and arm, pain in upper extremity and neck, weakness of extremity, drooping of shoulder girdle, clear correlation with posture and position**



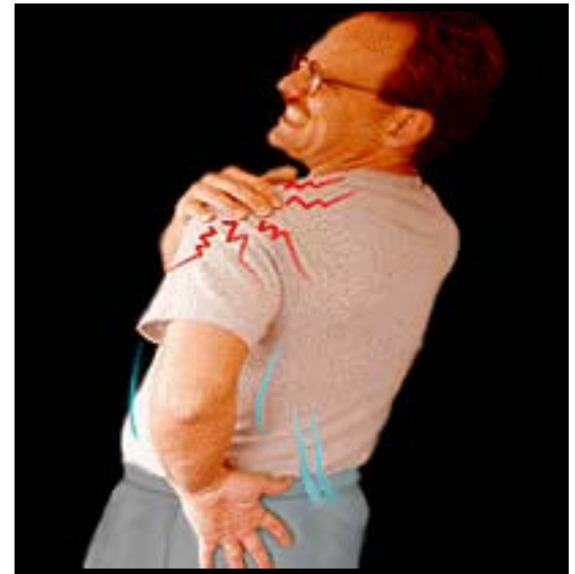

# **Thoracic Outlet Syndrome**

## **Diagnosis**

**Adson's Maneuver**

**Wright's Test**

**Roos Test**

# Thoracic Outlet Syndrome

**Adson's maneuver -  
shoulder extension  
and head rotation to  
the ipsilateral side  
while holding a  
breath leads to loss  
of the radial pulse**



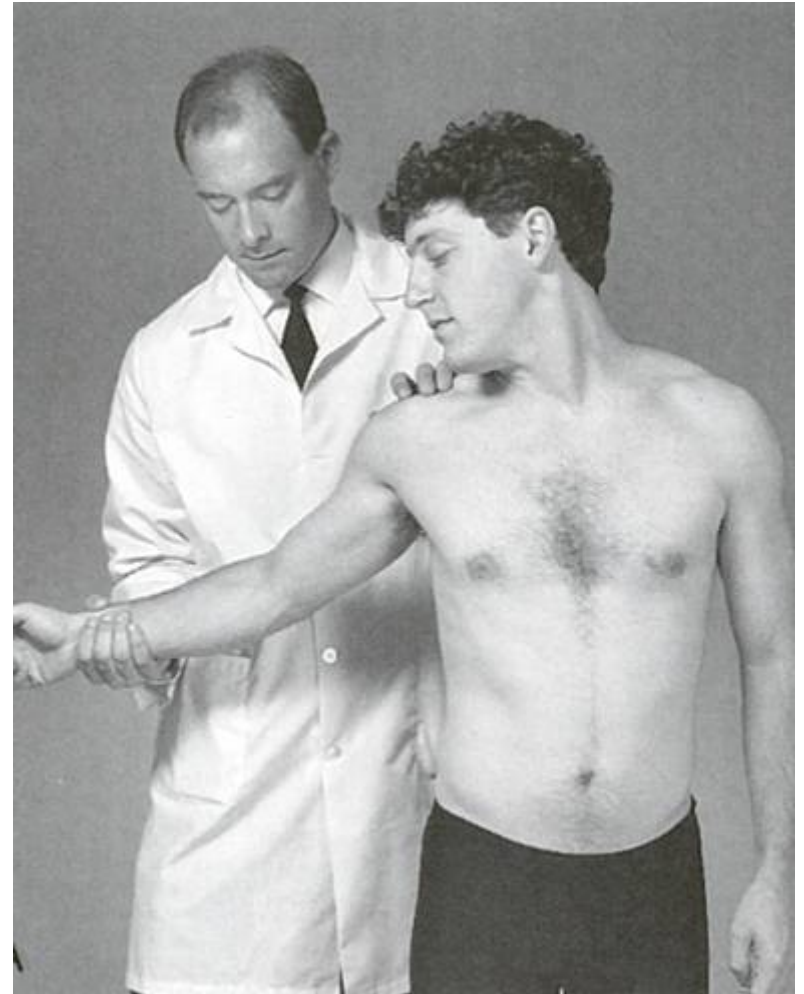

# **Thoracic Outlet Syndrome**

## **Modified Adson's (Wright's) test**

**Shoulder extension, abduction to 90 degrees, and external rotation with the head rotated to the contralateral side leads to loss of the radial pulse**





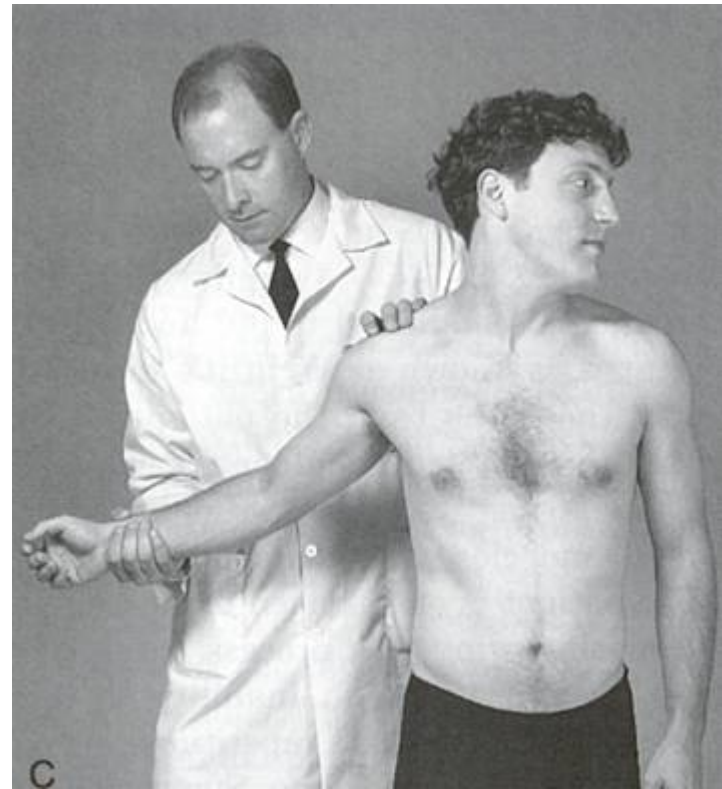

# Thoracic Outlet Syndrome

**Roos test - the arms elevated past 90 degrees and the hands opened and closed rapidly 15 times leads to cramping/tingling of the hands (claudication)**



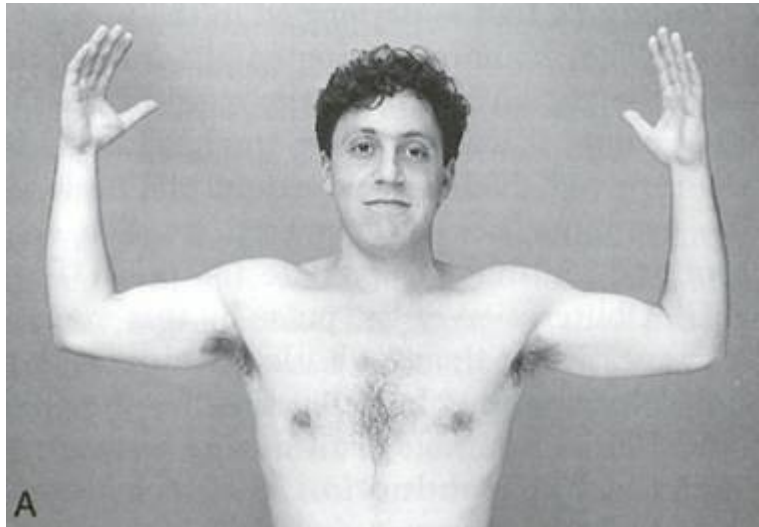

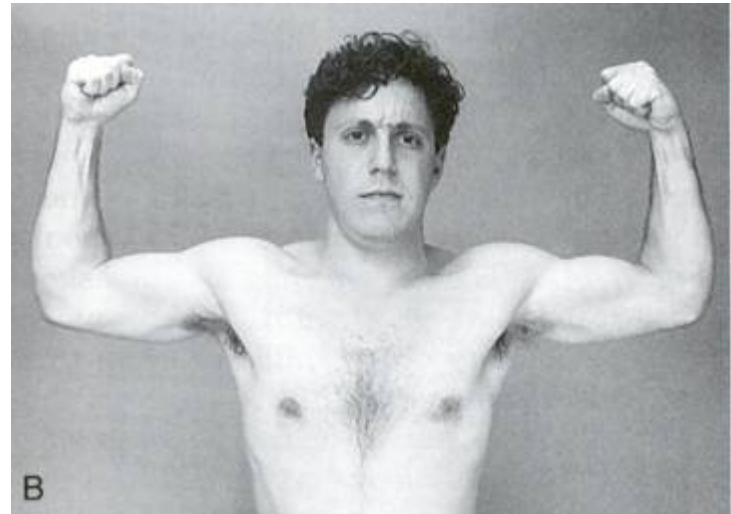

# **Thoracic Outlet Syndrome**

## **Treatment options**

**Nonoperative - physical  
therapy, postural training**

**Operative - first rib resection,  
others**

# **Summary**

**Steps in the general examination of the anterior shoulder**

**Mechanisms of injury, clinical signs and symptoms, diagnostic tests, and treatment for common shoulder disorders**